

# We are IntechOpen, the world's leading publisher of Open Access books Built by scientists, for scientists

6,900

Open access books available

185,000

International authors and editors

200M

Downloads

Our authors are among the

154

Countries delivered to

TOP 1%

most cited scientists

12.2%

Contributors from top 500 universities



WEB OF SCIENCE™

Selection of our books indexed in the Book Citation Index  
in Web of Science™ Core Collection (BKCI)

Interested in publishing with us?  
Contact [book.department@intechopen.com](mailto:book.department@intechopen.com)

Numbers displayed above are based on latest data collected.  
For more information visit [www.intechopen.com](http://www.intechopen.com)



---

# Morphological Markers of Chromosomal Instability

---

Yoko Matsuda, Junko Aida, Naoshi Ishikawa,  
Kaiyo Takubo, Toshiyuki Ishiwata and Tomio Arai

Additional information is available at the end of the chapter

<http://dx.doi.org/10.5772/67416>

---

## Abstract

Cancer is characterized by genomic complexity and chromosomal instability (CIN). Atypical mitosis and nuclear atypia such as micronuclei have been reported as morphological characteristics of chromosomal instability. An atypical mitotic figure is defined as anything other than the typical form of normal mitosis, including multipolar, ring, dispersed, asymmetrical, and lag-type mitoses. A micronucleus is defined as the small nucleus that forms whenever a chromosome or its fragment is not incorporated into one of the daughter nuclei during cell division. A telomere plays a key role in chromosomal instability. Telomere dysfunction induces fusion of chromatids and chromosome missegregation and this phenomenon can be observed as abnormal mitotic figures and micronuclei. Detection of morphological markers of chromosomal instability using pathological specimens, even small biopsy or cytological specimens, may provide valuable information concerning the prognosis of cancers. Here, we discuss morphological assessment of chromosomal instability using routine pathological specimens.

**Keywords:** chromosomal instability, cancer, pathology, mitosis, atypical mitosis

---

## 1. Introduction

Cancer is characterized by genomic complexity and chromosomal instability (CIN); mutations of cancer-related genes, telomere dysfunction, aneuploidy, polyploidy, nuclear atypia, and abnormal mitosis are all contributors to this phenotype [1–4]. The greatest risk factor for cancer is considered to be aging, via telomere shortening, accumulation of mutations, and perturbations in the microenvironment [5, 6]. Previously, we showed that age-related shortening of telomere length in various tissues is correlated to aging-related diseases, such as cancers,

diabetes mellitus, and cognitive disorders [7]. Telomere shortening often occurs in cancers, as well as in precancerous lesions [8–10]. Telomere shortening induces fusion of chromatids and chromosome missegregation and this phenomenon can be observed as abnormal mitotic figures and micronuclei. In this article, we discuss the morphological markers to determine chromosomal instability in cancer tissues.

## 2. Chromosomal instability

CIN is defined as a persistently high rate of loss or gain of full or partial chromosomes induced by defects in cohesion, the spindle assembly checkpoint, centrosomes, kinetochore-microtubule attachment dynamics, or cell cycle regulation [11, 12]. Cells with CIN make errors in chromosome segregation in approximately 20% of cell divisions and the unequal distribution of DNA to daughter cells upon mitosis induces a failure to maintain euploidy leading to aneuploidy. Most solid tumors and hematological cancers are aneuploidy and many missegregate chromosomes at very high rates [11]. However, the presence of aneuploidy in cells does not necessarily mean CIN is present; a high rate of errors is definitive of CIN. Detection of CIN requires the determination of chromosome missegregation rates, however the ability to detect CIN from fixed tumor tissues is limited [13]. Therefore, when we need to determine CIN using fixed tumor samples in the clinical setting, we usually perform indirect methods such as karyotype analysis, fluorescent *in situ* hybridization, or array-based comparative genomic hybridization analyses. Analysis of atypical mitotic figures and nuclear atypia is considered a useful method to distinguish chromosomally unstable from chromosomally stable malignancies [14–18].

## 3. Mitotic figures

Mitosis is divided into five stages: prophase, prometaphase, metaphase, anaphase, and telophase. During mitosis, chromosomes thicken and condense, allowing them to be visualized by light microscopy. Most malignant tumors show a high mitotic index and for some tumors, a diagnosis of malignancy is based on mitotic index. A higher mitotic index is correlated with malignancy grade and prognosis [19, 20]. Structural chromosomal abnormalities may arise during somatic cell divisions. Cells with CIN have a higher probability of causing chromosome missegregation during mitosis as compared to normal cells, suggesting a close relationship between high mitotic index and CIN in malignancies, possibly as a result of mitotic arrest as opposed to high frequency of mitoses.

Cytological smears and formalin-fixed paraffin-embedded tissue samples are useful materials for evaluating mitotic figures because they are routinely performed in laboratories around the world. Metaphase figures can be evaluated using hematoxylin and eosin (H&E), Giemsa, or Papanicolaou-stained slides examined at high power magnification. The mitotic index value is assessed by counting the number of mitoses per 1000 or 2000 nuclei or per 50 high power fields.

Mitotic figures are defined as figures without a nuclear membrane, which indicates that the cell has passed prophase and in which clear hairy extensions of nuclear material are present. Pyknotic nuclei or nuclei with basophilic cytoplasm are not thought to distinguish mitosis from apoptosis or degenerative cells [21]. Recently, immunohistochemical determination of proliferating cells using primary antibodies for Ki67, PCNA, or phosphohistone H3 has become popular; however, sometimes there is a discrepancy between mitotic index and Ki67 index [22–24]. We believe that this phenomenon represents the frequent mitotic arrest mentioned above.

#### 4. Atypical mitosis

Mitosis is classified into normal and atypical mitosis [25]. An atypical mitotic figure is defined as anything other than the typical form of normal mitosis, including an anaphase bridge, multipolar, ring, dispersed, asymmetrical, and lag-type mitoses [25, 26] (**Figure 1**). Cells in mitosis are often seen in normal tissues exhibiting rapid turnover, such as the epithelium of the gut, but the most important morphologic features of malignancy are atypical and bizarre mitotic figures. In our analysis, 30% of mitosis in pancreatic cancer cells was atypical mitosis, while normal epithelium did not show atypical mitosis and precancerous lesions showed only a few instances of atypical mitosis [9, 18].



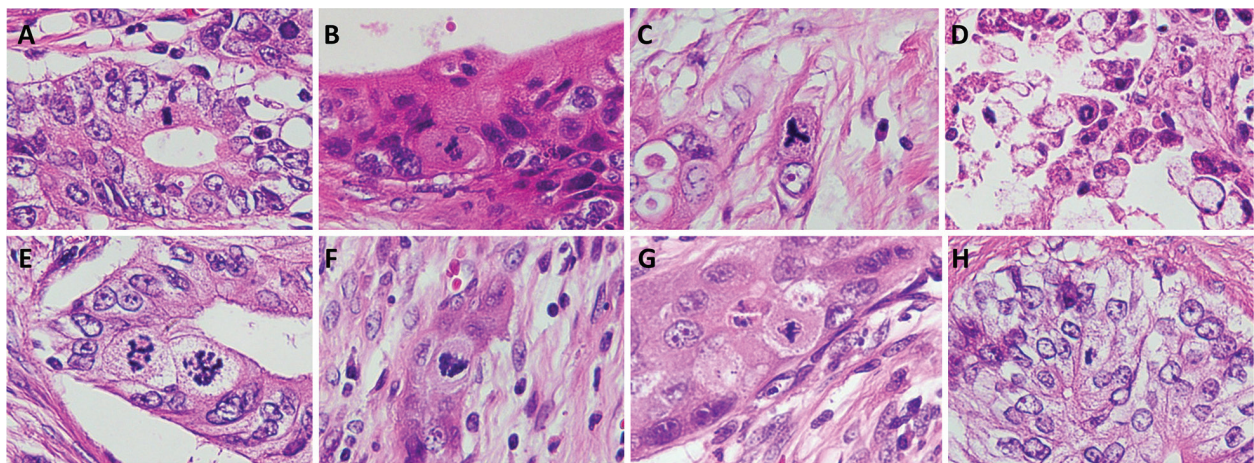

**Figure 1.** Normal and atypical mitosis in cancer cells. A, normal mitosis; B, anaphase bridge; C, multipolar mitosis; D, ring mitosis; E, dispersed mitosis; F, asymmetrical mitosis; G, lag-type mitosis; and H, micronuclei. H&E stain. Original magnification 400×.

An anaphase bridge is defined as a filamentous connection linking two well-separated and parallel-aligned groups of anaphase chromosomes [14, 15]. Telomeres protect each end of the chromosome from fusion; therefore, telomere dysfunction can be observed as an anaphase bridge [15, 17]. A lot of evidence has shown that telomere dysfunction plays a key role in carcinogenesis via induction of CIN [9, 27]; thus, detection of an anaphase bridge has been considered a useful method of indirectly evaluating telomere dysfunction and CIN.



Multipolar mitosis is metaphase with an abnormal configuration of the equatorial plate and the chromosomes are located along several radial axes. These figures are subdivided into tripolar mitoses, quadripolar mitoses, and others. Multipolar mitosis might be associated with multipolar spindles and numerical and functional abnormalities of centrosomes [28, 29]. It has been reported that multipolar mitosis determined by cytologic smears is useful to distinguish malignancies from benign tissue [30, 31]. Recently, we have reported that the existence of multipolar mitosis, but not other atypical mitotic figures, was an independent prognostic factor for in pancreatic cancers [18]. Multipolar mitosis-positive pancreatic cancer cases may have high invasiveness into surrounding tissue and arteries, in part, because of chromosomal instability and abnormality of the centrosome.

Lag-type mitoses are figures with nonattached condensed chromatin in the area of the mitotic figure. These are subdivided into metaphases with nonattached condensed chromatin at one polar side, metaphases with nonattached condensed chromatin at equidistant positions at the two polar sides and others. Furuta et al. has reported lag-type mitosis as a marker of high-risk human papilloma virus associated cervical cancers [32].

Medication-induced atypical mitoses have been reported. Docetaxel, paclitaxel, and colchicine can cause mitotic arrest, ring mitoses, and epithelial atypia mimicking dysplasia [33, 34]. They bind to the  $\beta$ -tubulin subunit of the microtubules of the mitotic spindle apparatus and therefore prevent mitotic spindle formation.

The interrelationship of each atypical mitotic figure has not been well clarified; however, each type of atypical mitosis is a morphologically important marker of CIN.

## 5. Telomere dysfunction

Aging drives telomere dysfunction. Inflammation, alcohol drinking, and diabetes mellitus also accelerate telomere attrition [35–37]. Furthermore, telomere shortening initiates the early phase of carcinogenesis even when there are no histopathological changes [9, 17]. Telomere dysfunction can be seen as nuclear atypia including the presence of micronuclei, nuclear buds, and anaphase bridges [38]. In our analysis, telomere length in the normal pancreatic duct was negatively correlated with mitotic index [9], which is consistent with telomere shortening of 100 base pairs in each mitosis. Normal epithelial cells in pancreatic cancer patients showed shorter telomeres than those in patients without cancers. Furthermore, telomere shortening was correlated to *KRAS* mutation in pancreatic cancer. These data indicate that telomere shortening occurs prior to CIN and drives CIN [39]. As a result, CIN drives gene mutation, deletion, or amplification.

In addition to this pathway, microsatellite instability also induces genetic abnormality and there seems to be organ specificity. Some colon and uterine cancers are caused by microsatellite instability [40], but most pancreatic cancers are microsatellite stable. All of the conventional pancreatic ductal adenocarcinomas showed telomere dysfunction and it progressed

according to malignancy grade of pancreatic carcinogenesis steps [9]. Organ specificity as well as the difference of carcinogens might influence such difference of carcinogenesis steps. In CIN cancers, mitosis and atypical mitosis might have a predictive value of malignancy grade and prognosis [18].

## 6. Morphological markers of chromosomal instability

The usefulness of micronuclei in distinguishing malignant lesions from benign lesions using cytological specimens has been well clarified [41–43]. A micronucleus is the small nucleus that forms whenever a chromosome or its fragment is not incorporated into one of the daughter nuclei during cell division and it serves as an indicator of CIN. Samanta et al. reported that in the evaluation of the number of micronuclei in 1000 cells from fine needle aspiration samples of the breast, cancer cells showed a higher number of micronuclei than benign lesions [44]. Tyagi et al. assessed the number of anaphase bridges, multipolar mitoses, micronuclei, and nuclear budding in 1000 cells in Giemsa stained smears of ascitic fluid and found that these markers were correlated with the cytological diagnosis [30]. Moreover, Verma and Dey counted anaphase bridges, multipolar mitoses per smear, micronuclei and nuclear budding per 1000 carcinoma cells using fine needle aspiration samples of breast cancer and these markers were correlated with cytological grades [31]. We also counted normal and atypical mitoses in 1000 cells using surgically resected pancreatic cancer tissues and they were correlated with tumor stage and prognosis [18]. The number of mitotic figures is sometimes very low even in cancer tissues. For example, the mitotic index of pancreatic cancers was only 0.4%, suggesting the potential need to analyze more than 1000 cells [45].

Micronuclei, nuclear budding, anaphase bridging, and multipolar mitoses have been well evaluated among various morphological markers of CIN. The molecular methods to determine CIN are costly, require expertise, and may not be available in many laboratories. In the future, these aforementioned markers can be applied to diagnose malignancy in difficult cases of suspected malignancy.

### Author details

Yoko Matsuda<sup>1\*</sup>, Junko Aida<sup>2</sup>, Naoshi Ishikawa<sup>2</sup>, Kaiyo Takubo<sup>2</sup>, Toshiyuki Ishiwata<sup>2</sup> and Tomio Arai<sup>1</sup>

\*Address all correspondence to: [yoko\\_matsuda@tmghig.jp](mailto:yoko_matsuda@tmghig.jp)

1 Department of Pathology, Tokyo Metropolitan Geriatric Hospital, Tokyo, Japan

2 Research Team for Geriatric Pathology, Tokyo Metropolitan Institute of Gerontology, Tokyo, Japan

## References

- [1] Weyrer, K, et al.: p53, Ki-ras, and DNA ploidy in human pancreatic ductal adenocarcinomas. *Lab Invest*, 1996. **74**: 279-89.
- [2] Korc, M: Driver mutations: A roadmap for getting close and personal in pancreatic cancer. *Cancer Biol Ther*, 2010. **10**: 588-91. DOI: 13128 [pii]
- [3] Bardeesy, N and DePinho, RA: Pancreatic cancer biology and genetics. *Nat Rev Cancer*, 2002. **2**: 897-909. DOI: 10.1038/nrc949 [pii]
- [4] Hezel, AF, et al.: Genetics and biology of pancreatic ductal adenocarcinoma. *Genes Dev*, 2006. **20**: 1218-49. DOI: 20/10/1218 [pii] 10.1101/gad.1415606
- [5] Pandol, S, et al.: Epidemiology, risk factors, and the promotion of pancreatic cancer: role of the stellate cell. *J Gastroenterol Hepatol*, 2012. **27 Suppl 2**: 127-34. DOI: 10.1111/j.1440-1746.2011.07013.x
- [6] Lillemoe, KD, Yeo, CJ, and Cameron, JL: Pancreatic cancer: State-of-the-art care. *CA Cancer J Clin*, 2000. **50**: 241-68.
- [7] Ishikawa, N, et al.: Changes of telomere status with aging: An update. *Geriatr Gerontol Int*, 2016. **16 Suppl 1**: 30-42. DOI: 10.1111/ggi.12772
- [8] Aida, J, et al.: Short telomeres in an oral precancerous lesion: Q-FISH analysis of leukoplakia. *J Oral Pathol Med*, 2011. **41**: 372-8. DOI: 10.1111/j.1600-0714.2011.01120.x
- [9] Matsuda, Y, et al.: Gradual telomere shortening and increasing chromosomal instability among PanIN grades and normal ductal epithelia with and without cancer in the pancreas. *PLoS One*, 2015. **10**: e0117575. DOI: 10.1371/journal.pone.0117575
- [10] Ikeda, H, et al.: Quantitative fluorescence in situ hybridization measurement of telomere length in skin with/without sun exposure or actinic keratosis. *Hum Pathol*, 2014. **45**: 473-80. DOI: S0046-8177(13)00424-3 [pii] 10.1016/j.humpath.2013.10.009
- [11] Thompson, SL, Bakhoum, SF, and Compton, DA: Mechanisms of chromosomal instability. *Curr Biol*, 2010. **20**: R285-95. DOI: 10.1016/j.cub.2010.01.034
- [12] Negrini, S, Gorgoulis, VG, and Halazonetis, TD: Genomic instability—An evolving hallmark of cancer. *Nat Rev Mol Cell Biol*, 2010. **11**: 220-8. DOI: 10.1038/nrm2858
- [13] McGranahan, N, et al.: Cancer chromosomal instability: Therapeutic and diagnostic challenges. *EMBO Rep*, 2012. **13**: 528-38. DOI: 10.1038/embor.2012.61
- [14] Montgomery, E, et al.: Analysis of anaphase figures in routine histologic sections distinguishes chromosomally unstable from chromosomally stable malignancies. *Cancer Biol Ther*, 2003. **2**: 248-52.

- [15] Takubo, K, et al.: Q-FISH analysis of telomere and chromosome instability in the esophagus with and without squamous cell carcinoma in situ. *J Pathol*, 2010. **221**: 201-9. DOI: 10.1002/path.2704
- [16] Izumiyama-Shimomura, N, et al.: Short telomeres and chromosome instability prior to histologic malignant progression and cytogenetic aneuploidy in papillary urothelial neoplasms. *Urol Oncol*, 2014. **32**: 135-45. DOI: 10.1016/j.urolonc.2012.12.005
- [17] Aida, J, et al.: Telomere lengths in the oral epithelia with and without carcinoma. *Eur J Cancer*, 2010. **46**: 430-8. DOI: 10.1016/j.ejca.2009.10.018
- [18] Matsuda, Y, et al.: Mitotic index and multipolar mitosis in routine histologic sections as prognostic markers of pancreatic cancers: A clinicopathological study. *Pancreatology*, 2016. **16**: 127-32. DOI: S1424-3903(15)00675-4 [pii] 10.1016/j.pan.2015.10.005
- [19] Valente, K, et al.: A histomorphologic grading system that predicts overall survival in diffuse malignant peritoneal mesothelioma with epithelioid subtype. *Am J Surg Pathol*, 2016. **40**: 1243-8. DOI: 10.1097/PAS.0000000000000696
- [20] Weidner, N, et al.: Correlation of bromodeoxyuridine (BRDU) labeling of breast carcinoma cells with mitotic figure content and tumor grade. *Am J Surg Pathol*, 1993. **17**: 987-94.
- [21] van Diest, PJ, et al.: Reproducibility of mitosis counting in 2,469 breast cancer specimens: results from the Multicenter Morphometric Mammary Carcinoma Project. *Hum Pathol*, 1992. **23**: 603-7.
- [22] Jalava, P, et al.: Ki67 immunohistochemistry: A valuable marker in prognostication but with a risk of misclassification: Proliferation subgroups formed based on Ki67 immunoreactivity and standardized mitotic index. *Histopathology*, 2006. **48**: 674-82. DOI: 10.1111/j.1365-2559.2006.02402.x
- [23] Tetzlaff, MT, et al.: Immunodetection of phosphohistone H3 as a surrogate of mitotic figure count and clinical outcome in cutaneous melanoma. *Mod Pathol*, 2013. **26**: 1153-60. DOI: 10.1038/modpathol.2013.59
- [24] Kure, S, et al.: Expression of cancer stem cell markers in pancreatic intraepithelial neoplasias and pancreatic ductal adenocarcinomas. *Int J Oncol*, 2012. **41**: 1314-24. DOI: 10.3892/ijo.2012.1565
- [25] Rubio, CA: Atypical mitoses in colorectal adenomas. *Pathol Res Pract*, 1991. **187**: 508-13. DOI: 10.1016/S0344-0338(11)80015-4
- [26] Van Leeuwen, AM, et al.: Atypical mitotic figures and the mitotic index in cervical intraepithelial neoplasia. *Virchows Arch*, 1995. **427**: 139-44.
- [27] Takubo, K, et al.: Changes of telomere length with aging. *Geriatr Gerontol Int*, 2010. **10** Suppl 1: S197-206. DOI: 10.1111/j.1447-0594.2010.00605.x



- [28] Kalatova, B, et al.: Tripolar mitosis in human cells and embryos: Occurrence, pathophysiology and medical implications. *Acta Histochem*, 2015. **117**: 111-25. DOI: S0065-1281(14)00285-2 [pii] 10.1016/j.acthis.2014.11.009
- [29] Sato, N, et al.: Correlation between centrosome abnormalities and chromosomal instability in human pancreatic cancer cells. *Cancer Genet Cytogenet*, 2001. **126**: 13-9. DOI: S0165-4608(00)00384-8 [pii]
- [30] Tyagi, R, et al.: Analysis of morphological markers of chromosomal instability in ascitic fluid. *Diagn Cytopathol*, 2015. **43**: 855-8. DOI: 10.1002/dc.23249
- [31] Verma, S and Dey, P: Correlation of morphological markers of chromosomal instability in fine needle aspiration cytology with grade of breast cancer. *Cytopathology*, 2014. **25**: 259-63. DOI: 10.1111/cyt.12096
- [32] Furuta, R, et al.: Ectopic chromosome around centrosome in metaphase cells as a marker of high-risk human papillomavirus-associated cervical intraepithelial neoplasias. *Int J Cancer*, 2003. **106**: 167-71. DOI: 10.1002/ijc.11216
- [33] Martinez-Lopez, JI: ECG of the month. Hammer and nails. Atrial fibrillation. *J La State Med Soc*, 1992. **144**: 437-40.
- [34] Mackler, NJ and Pienta, KJ: Drug insight: Use of docetaxel in prostate and urothelial cancers. *Nat Clin Pract Urol*, 2005. **2**: 92-100; quiz 1 p following 112. DOI: 10.1038/ncpuro0099
- [35] Tamura, Y, et al.: beta-cell telomere attrition in diabetes: Inverse correlation between HbA1c and telomere length. *J Clin Endocrinol Metab*, 2014. **99**: 2771-7. DOI: 10.1210/jc.2014-1222
- [36] Aida, J, et al.: Alcoholics show reduced telomere length in the oesophagus. *J Pathol*, 2011. **223**: 410-6. DOI: 10.1002/path.2817
- [37] Ishii, A, et al.: Telomere shortening with aging in the human pancreas. *Exp Gerontol*, 2006. **41**: 882-6. DOI: 10.1016/j.exger.2006.06.036
- [38] Pampalona, J, et al.: Telomere dysfunction and chromosome structure modulate the contribution of individual chromosomes in abnormal nuclear morphologies. *Mutat Res*, 2010. **683**: 16-22. DOI: 10.1016/j.mrfmmm.2009.10.001
- [39] Soler, D, et al.: Telomere dysfunction drives chromosomal instability in human mammary epithelial cells. *Genes Chromosomes Cancer*, 2005. **44**: 339-50. DOI: 10.1002/gcc.20244
- [40] Arai, T, et al.: Hypermethylation of the hMLH1 promoter with absent hMLH1 expression in medullary-type poorly differentiated colorectal adenocarcinoma in the elderly. *Mod Pathol*, 2004. **17**: 172-9. DOI: 10.1038/modpathol.3800018 [pii]
- [41] Hemalatha, A, Suresh, TN, and HarendraKumar, ML: Micronuclei in breast aspirates. Is scoring them helpful? *J Cancer Res Ther*, 2014. **10**: 309-11. DOI: 10.4103/0973-1482.136588

- [42] Goel, S, Bhatia, A, and Dey, P: Spontaneously occurring micronuclei in infiltrating ductal carcinoma of breast: A potential biomarker for aggressive phenotype detection? *Diagn Cytopathol*, 2013. **41**: 296-302. DOI: 10.1002/dc.21836
- [43] Bhatia, A and Kumar, Y: Cancer cell micronucleus: An update on clinical and diagnostic applications. *APMIS*, 2013. **121**: 569-81. DOI: 10.1111/apm.12033
- [44] Samanta, S, Dey, P, and Nijhawan, R: The role of micronucleus scoring in fine needle aspirates of ductal carcinoma of the breast. *Cytopathology*, 2011. **22**: 111-4. DOI: 10.1111/j.1365-2303.2010.00773.x
- [45] Baak, JP: Mitosis counting in tumors. *Hum Pathol*, 1990. **21**: 683-5.

