We are IntechOpen, the world's leading publisher of Open Access books Built by scientists, for scientists



185,000

200M



Our authors are among the

TOP 1% most cited scientists





WEB OF SCIENCE

Selection of our books indexed in the Book Citation Index in Web of Science™ Core Collection (BKCI)

Interested in publishing with us? Contact book.department@intechopen.com

Numbers displayed above are based on latest data collected. For more information visit www.intechopen.com



Anti-Cytokine Therapy for AA Amyloidosis

Keisuke Hagihara, Syota Kagawa, Yuki Kishida and

Junsuke Arimitsu

Additional information is available at the end of the chapter

http://dx.doi.org/10.5772/53315

1. Introduction

Amyloid A (AA) amyloidosis is a serious complication of chronic inflammatory diseases, including rheumatoid arthritis (RA), juvenile idiopathic arthritis (JIA), inflammatory bowel disease (IBD), familial Mediterranean fever (FMF), and others [1]. Several reports suggest a prevalence of about 3 to 6% in rheumatoid arthritis patients [2-5], about 11 to 13% in FMF patients [6,7], and about 1 to 3% in IBD patients [8]. Serum amyloid A (SAA) is well known as a precursor of amyloid A proteins in AA amyloidosis. Insoluble amyloid fibril deposition is derived from the extracellular aggregation of proteolytic fragments of SAA. Human SAA family proteins are apolipoproteins of high-density lipoprotein molecules. Acute phase SAA consists of SAA1 and SAA2, which are mainly produced by proinflammatory cytokines in the liver such as interleukin-1 (IL-1), tumor necrosis factor- α (TNF- α), and interleukin-6 (IL-6), and dramatically increase, by a magnitude of up to 1000 times during inflammation [9, 10]. Long-term overproduction of the SAA protein is a key component of the resultant pathogenic cascade [1]. The physiological roles of the various SAA isotypes remain unclear, but analysis of AA amyloid deposits has shown that SAA1 is the main amyloidogenic factor [11] and SAA1 genotypes are involved in the development of AA amyloidosis [12, 13]. In fact, it is reported that serum levels of SAA are associated with relative risk of death in AA amyloidosis patients. Relatively favorable outcomes are reported in patients with SAA concentrations remaining in the low-normal range (<4 mg per liter) [14, 15]. In Figure 1, the suppression of SAA levels by anti-cytokine therapy that may lead to clinical amelioration of symptoms, prevention of progressive organ deterioration, or recovery from damage caused by amyloid A deposits in the pathogenic cascade of AA amyloidosis is schematically represented. Anti-cytokine therapies have been used for rheumatoid arthritis (RA) and other chronic inflammatory diseas-



© 2013 Hagihara et al.; licensee InTech. This is an open access article distributed under the terms of the Creative Commons Attribution License (http://creativecommons.org/licenses/by/3.0), which permits unrestricted use, distribution, and reproduction in any medium, provided the original work is properly cited.

es, and, as noted, their efficacy has been established in several clinical trials [16], although the best choice of biologic for AA amyloidosis remains controversial.

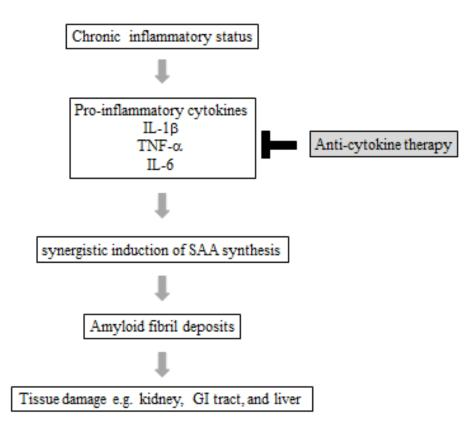

Figure 1. Anti-cytokine therapy for the pathogenesis of AA amyloidosis

In this chapter, we outline the clinical effect of anti-cytokine therapy for AA amyloidosis. We summarize animal models of AA amyloidosis association with pro-inflammatory cytokines, and finally, we show results elucidating the cytokine-driven induction mechanism of SAA. The formation of a transcriptional complex with signal transducer and activator of transcription 3 (STAT3) and nuclear factor κ B (NF- κ B) p65 play a critical role in the synergistic induction of SAA by IL-1, TNF- α , and IL-6. These results provide a rationale for IL-6 blocking therapy as a highly reasonable candidate to normalize the serum levels of SAA in the treatment of AA amyloidosis.

2. Clinical effect of anti-cytokine therapy for AA amyloidosis

In The European League Against Rheumatism (EULAR) recommendations 2010 for the management of RA, the efficacy and safety of biologics were reviewed in patients with RA. We summarize the biologics against TNF- α , IL-1, and IL-6 in Table 1. Five anti-TNF drugs are available, but golimumab and certolizumab have not been reported in the treatment of AA amyloidosis, and we found only 1 report of treatment with adalimumab in a patient with AA amyloidosis complicating JIA [17].

| Anti-TNF drugs | Characteristic | Dosage |
|-----------------------------|--|--|
| Infliximab (IFX) | Chimeric (mouse/human)mAb IgG1 | div. once 8 weekly 3-10mg/kg |
| Adalimumab (ADA) | Human mAb, IgG1 | s.c. once biweekly 40-80mg/body |
| Etanercept (ETN) | Fusion protein of TNF receptor 2 and IgG1 Fc component | s.c. once weekly 25-50mg/body |
| Golimumab (GLM) | Human mAb, IgG1 | s.c. once monthly 50-100mg/body |
| Certolizumab (CZP) | Humanized Fab' fragment conjugated to a polyethylene glycol | s.c. once monthly 400 mg /body |
| IL-1 receptor antagonist | | |
| Anakinra (ANA) | non-glycosylated version of human IL-1RA | s.c. once or twice daily 100mg/body |
| Anti-IL-6 receptor antibody | | |
| Tocilizumab (TCZ) | Humanized mAb, IgG1 | div. once 4 weekly 8mg/kg |

Table 1. Examples of biologics for inflammatory cytokines

2.1. Anti-TNF therapy for AA amyloidosis

Several studies have reported that the efficacy of various anti-TNF drugs in the treatment of patients with AA amyloidosis, and infliximab (IFX) and etanercept (ETN) have been used in many of them (Table 2). In 2002, Elkayam et al. first reported successful treatment of an AA amyloidosis patient with IFX. A 67-year-old woman with RA developed moderately active disease and significant proteinuria. AA amyloidosis was diagnosed by a renal biopsy. After 14 weeks with IFX the patient's SAA decreased from the pre-therapy level of 29 mg/L to 4.5 mg/L. In addition, clinical remission of the nephrotic syndrome was observed as along with stabilization of amyloid deposits confirmed by ¹²³I-labeled SAP scintigraphy after 1 year [18]. In 2003, Verschueren et al. reported that a 26-year-old man with JIA and IBD associated with spondyloarthropathy (HLA B27+) developed significant proteinuria. AA amyloidosis was diagnosed by a renal biopsy. IFX improved the proteinuria after 9 months, but amyloid deposits in renal specimens remained almost the same in the mesangium and in the subendothelial and subepithelial spaces after IFX therapy [19]. Ortiz-Santamaria et al. reported the clinical effect of IFX on 6 patients with AA amyloidosis (5 patients with related RA and 1 with ankylosing spondylitis (AS)). Three patients were withdrawn from the therapy in the first 2 months, 2 because they required hemodialysis and 1 because of an anaphylactic reaction. Serum creatinine levels and proteinuria stabilized in 1 patient and improved in 2 patients during treatment with IFX [20]. Gottenberg et al. reported that 15 patients with AA amyloidosis and renal involvement were treated with TNF inhibitors. Baseline characteristic of the 15 patients were different (RA 5, AS 6, JIA 1, psoriatic arthritis (PA) 1, adult Still's disease (ASD) 1, and Chronic infantile neurologic cutaneous and articular (CINCA) syndrome 1). Ten patients received IFX, 4 received ETN, and 1 underwent both types of treatment. Frequency of diarrhea was markedly reduced in 2 of the 3 patients with digestive tract amyloidosis, while amyloidosis progressed in 7 patients and was stabilized in 5 patients. This retrospective study suggested only the possibility that TNF inhibitors were effective for AA amyloidosis [21].

| Authors | Design | Disease | Drugs | Organ | Results |
|--|------------------------|---|------------------------|-------------|--|
| | | | | dysfunction | |
| Elkayam et al. 2002 [18] | Case report | RA 1 | IFX | Kidney | Proteinuria improved |
| Verscueren et al. 2003 [19] | Case report | IBD+AS 1 | IFX | Kidney | Proteinuria improved |
| Ortiz- Santamaria et al. 2003 [20] | Case series | RA 5, AS 1 | IFX 6 | Kidney | 3 patients withdrawn, stabilized in 1 patient and improved in 2 patients |
| Gottenberg et al. 2003 [21] | Retrospective study | RA 5, AS 6, JIA1, PA1, ASD1 CINCA 1 | IFX10 ETN4 Both1 | Kidney | Progressed in 7 patients and stabilized in 5 patients |
| Smith et al. 2004 [22] | Case report | RA 1 | ETN | Kidney | Proteinuria improved |
| Ravindran et al. 2004 [23] | Case report | RA with Felty's syndrome l | $ETN \rightarrow IFX$ | kidney | Proteinuria improved |
| Metyas et al.2004 [28] | Case report | FMF 1 | IFX | Kidney | Proteinuria improved |

Table 2. Anti-TNF drugs in the treatment with AA amyloidosis patients

Studies of ETN in AA amyloidosis patients are fewer than those of IFX. In 2004 Smith et al. reported that ETN improved proteinuria in a patient with renal amyloidosis complicating RA for 3 years [22]. In 2004, Ravindran et al. published a report of a case of RA with secondary Sjögren's syndrome and Felty's syndrome complicated by AA amyloidosis and nephrotic syndrome, which was treated with ETN for 1 year and IFX for 1 year. After 1 year, the patient's urinary protein was 6 g over 24 h. The patient changed to monotherapy with IFX. Marked reductions in proteinuria as well as a sustained stabilization of renal function were observed. In addition, a regression of AA amyloid, as quantified by ¹²³I-labeled SAP scintigraphy was established [23]. It seems that IFX therapy might be more effective than ETN therapy for AA amyloidosis. In fact, while ETN treatment of patients with AA amyloidosis produced a decrease in SAA, there were no significant changes in serum creatinine or proteinuria [24]. In 2009, Kuroda et al. reported the effects of TNF inhibitors on 14 patients with

AA amyloidosis associated with RA. Four patients were treated with IFX and 10 with ETN. Twenty-four hour urinary protein excretion was significantly decreased in 3 patients, stable in 6, and increased in 3 after initiation of anti-TNF therapy. The gastroduodenal biopsies from 9 patients showed significant reductions in amyloid deposits, which were no longer detectable in 2 patients [25].

In 2010, Nakamura et al. evaluated the efficacy of ETN treatment in 14 patients with RA complicated by AA amyloidosis. The AA amyloidosis improved and stabilized after 89.1 \pm 27.2 weeks. Proteinuria decreased from 2.24 to 0.57 g/day (p < 0.01) and SAA fell from 250 to 26 mg/L. Diarrhea secondary to gastrointestinal AA amyloidosis was less, but serum creatinine levels did not improve.

| Authors | Design | Disease | Drugs | Organ dysfunction | Results |
|--|--|-----------------------------|-----------------|--|--|
| Bosca et al. 2006 [29] | Case report | Crohn's disease 1 | IFX | Kidney | Proteinuria improved |
| Perry et al. 2008 [24] | Case series | Inflammatory arthritis 9 | ETN | Kidney | No significant changes in serum creatinine or proteinuria |
| Kuroda et al. 2009 [25] | Case series | RA 14 | IFX 10 ETN 4 | Kidney GI tract | Proteinuria improved in 3 patients, remained the same in 6 patients, and increased in 3 patients. Gastroduodenal amyloid deposit reduced in 9 patients. |
| Nowak et al. 2009 [17] | Case report | ЛА 1 | ADA | Kidney | Proteinuria improved |
| Nakamura et al. 2010 [26] | Case series | RA 14 | ETN | kiðney | After 89.1± 27.2 weeks, proteinuria decreased and diarrhea was less. Serum creatinine level did not improve. |
| Fernandez- Nebro et al. 2010 [27] | Multicenter, controlled, dynamic prospective cohort study | PA4, JIA1, aSD 1, | IFX 29 ETN 7 | Kidney 94% Liver 8% Gl tract 11% | Proteinuria reduced by 59.7 % during the first 24 months. Serum creatinine level did not improve. The level of acute phase reactants diminished but did not reach the normal level. |

Table 3. Anti-TNF drugs in the treatment with AA amyloidosis patients

In 2010, Fernandez-Nebro et al. reported a multicenter, controlled, dynamic prospective cohort study of 36 patients with AA amyloidosis who were treated with either IFX (29) or ETN (7). As external controls, 35 non-amyloid patients (RA 18, SA 11, PA 5, JIA1, aSD 0, APS 0) treated with TNF drugs were extracted from the *Base de Datos de Productos Biológicos de la Sociedad Española de Reumatología* registry. Long-term anti-TNF treatment reduced the median levels of proteinuria by 59.7% during the first 24 months, while both mean serum creatinine levels and creatinine clearance levels remained stable. Serum levels of CRP decreased, but did not reach the normal level. In a multivariate Cox regression analysis, the duration of amyloidosis and the level of proteinuria were independent predictors of anti-TNF treatment failure, and the level of proteinuria was the only predictor of mortality in AA amyloidosis. The number of infections was 3 times higher in AA amyloidosis patients [27]. In addition, it has been reported that anti-TNF treatment is effective for clinical improvement in AA amyloidosis associated with FMF [28] or Crohn's disease [29]. Taking these findings together, treatment of AA amyloidosis with TNF inhibitors is promising, although anti-TNF therapy does not always lead to the better clinical outcomes or normalize serum levels of SAA in AA amyloidosis patients. For instance, in an open phase I/II trial of IFX, Elliott et al. reported that IFX reduced serum SAA levels in patients with RA from 245 mg/L to 58 mg/L after 1 week of treatment and to 80 mg/L after 2 weeks [30]. In 1999, Charles et al. reported that IFX therapy after 24 weeks decreased SAA levels from 378 mg/L to 56 mg/L, but did not normalize the levels as in the above report [31].

2.2. Anti-IL-1 therapy for AA amyloidosis

IL-1 is a key pro-inflammatory that contributes to pathogenesis of RA. The IL-1 receptor antagonist anakinra (ANA) was thought to be a promising drug for RA, however, it has been reported to be less effective than other biologics for this disease [16]. It has been reported that ANA is effective for Muckle–Wells syndrome caused by a mutation in the gene encoding the protein [32], and we also found several reports that ANA is effective for AA amyloidosis complicating familial cold autoinflammatory syndrome [33], FMF [34], FMA and Behcet's disease [35], and cryopyrin-associated periodic syndrome (CAPS) [36]. In all cases, ANA normalized serum levels of SAA and dramatically improved proteinuria in renal amyloidosis. Unfortunately, these diseases are very rare, thus use of ANA in AA amyloidosis remains limited.

| Authors | Design | Disease | Drugs | Organ dysfunction | Results |
|-----------------------------------|-------------|----------------------------------|-------|----------------------|---------------------------------------|
| Thornto et al. 2007 [33] | Case report | FCAS 1 | ANA | Kidney | Proteinuria improved |
| Moser et al. 2009 [34] | Case report | FMF 1 | ANA | Kidney | Good outcome after transplantation |
| Bilginer et al. 2010 [35] | Case report | FMF and Behçet's disease 1 | ANA | Kidney | Proteinuria improved |
| Aït-Abdesselam et al 2010 [36] | Case report | CAPS 1 | ANA | Kidney | Proteinuria improved |

Table 4. Anti-IL-1 drugs in the treatment with AA dmyloidosis patients

2.3. Anti-IL-6 therapy for AA amyloidosis

IL-6 blocking therapy is effected by tocilizumab (TCZ), which is a humanized anti-IL-6 receptor monoclonal antibody of the IgG1 class. TCZ has been used for the treatment of RA [37], JIA [38], and multicentric Castleman's disease [39]. In the EULAR recommendations 2010 for the management of RA, TCZ was noted for demonstrating efficacy in patients who failed treatment with TNF inhibitors (level of evidence 1B) [16]. In 2003, it was reported that 15 patients with active RA were treated with TCZ biweekly for 6 weeks in an open label phase I/II trial [40]. Serum levels of C-reactive protein and SAA were completely normalized at 6 weeks after TCZ therapy, which identified anti-IL-6 therapy as a promising treatment for AA amyloidosis. In 2006, Okuda et al. first reported successful treatment with TCZ in JIA complicated with AA Amyloidosis [41] in a 26-year-old woman with JIA who initially developed severe intractable diarrhea in 2001, after which AA amyloidosis was confirmed by GI tract and mucosal biopsy. In 2003, the patient presented with proteinuria, and amyloid deposits in the kidneys were confirmed by renal biopsy. At the same time, the patient developed steroid induced glaucoma.

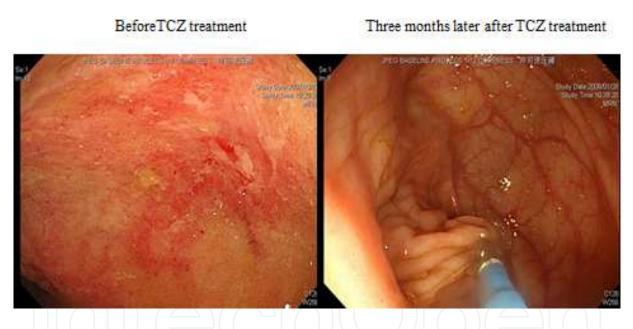

Figure 2. Results of endoscopic examination before and after TCZ therapy. Before TCZ therapy the appearance of the mucosa in the colon was edematous and reddish. After 3 months of TCZ therapy, no abnormality was observed. Quoted from : Nishida S., et al. Ann Rheum Dis. 2009 [49] unpublished data.

In patients who showed severe disease activity despite aggressive treatment with MTX at a dosage of 15 mg/week and prednisolone at a dosage of 10 mg/day, TCZ immediately normalized the serum levels of SAA, from 242.7 μ g/mL to 2.49 μ g/mL after the first dose. Gastrointestinal symptoms such as diarrhea and abdominal pain disappeared after 1 month and proteinuria improved after 2 months. Moreover, gastrointestinal biopsy specimens showed dramatic regression of AA protein deposits. We also experienced successful treatment of AA amyloidosis with TCZ for a 50-year-old woman with RA, who had failed TNF inhibitor including ETN and IFX, and had developed severe diarrhea and weight loss. AA amyloid de-

posits were confirmed by colon biopsy. TCZ administration immediately normalized serum levels of SAA, stopped the diarrhea, and diminished the disease activity of RA. Notably, 3 months after TCZ treatment, amyloid A protein deposits had completely disappeared (fig.2 and fig.3) [42].

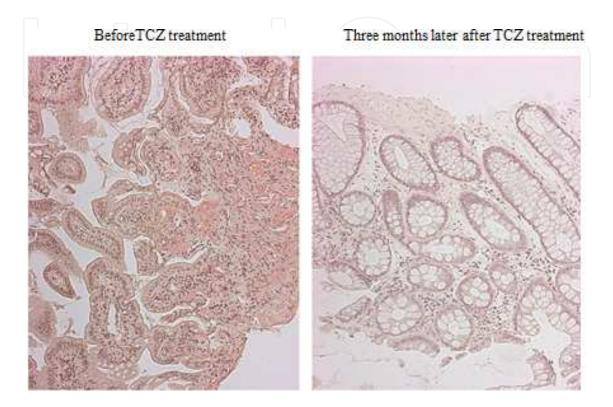

Figure 3. Results of colon biopsy before and after TCZ therapy massive amyloid deposits had disappeared 3 months later after TCZ treatment. Quoted from : Nishida S., et al. Ann Rheum Dis. 2009 [49] unpublished data.

| | Design | Disease | Drugs | Organ dysfunction | Results | |
|-----------------------------|-------------|---------------------|------------------|----------------------|---|--|
| Okuda et al. 2006 [41] | Case report | ЛА 1 | TCZ | Kidney GI tract | Proteinuria improved GI symptoms disappeared | |
| Nishida et al. 2009 [42] | Case report | RA 1 | ETN,IFX → TCZ | GI tract | Severe diarrhea improved | |
| Sato et al. 2009 [43] | Case report | RA 1 | TCZ | GI tract | Severe diarrhea improved | |
| Inoue et al. 2010 [44] | Case report | RA1 | TCZ | GI tract | Paralytic ileus improved | |
| Kishida et al. 2011 [45] | Case report | JIA with HB 1 | TCZ | Kidney GI tract | Proteinuria improved Amyloid deposits in GI tract disappeared | |

Table 5. Anti-IL-6 drugs in the treatment with AA amyloidosis patients

In 2009, Sato et al. reported that TCZ relieved severe diarrhea in AA amyloidosis associated with RA. A 53-year-old woman with RA went into hypovolemic shock because of severe watery diarrhea. AA amyloidosis was confirmed by colon biopsy. A 60 mg dosage of prednisolone therapy and glucocorticoid pulse therapy with 1 g dosage of methylprednisolone did not ameliorate the severe diarrhea. After TCZ administration, the life-threatening diarrhea lessened within about 6 h. However, the patient developed a perforation of the small intestine 2 days after TCZ administration. After successful surgery, administration of TCZ resumed and reduced AA amyloid deposits [43]. In 2010, Inoue et al. reported that TCZ resolved paralytic ileus related to AA amyloidosis of the GI tract associated with RA. After 3 courses of TCZ treatment, a colon biopsy revealed no amyloid deposition [44]. In addition, Kishida et al. reported that TCZ therapy improved proteinuria and amyloid deposits in duodenal mucosa for a patient with adult-onset Still's disease complicated by AA amyloidosis [45]. These dramatic effects of TCZ on AA amyloidosis provide material for bedside-tobench research and have indicated that TCZ might be more promising in the treatment of AA amyloidosis than anti-TNF or IL-1 inhibitors, although further clinical studies are needed to further evaluate its efficacy and safety, and the question remains as to how TCZ immediately normalizes the SAA levels.

Next, we summarize animal models of pro-inflammatory cytokines associated with AA amyloidosis.

3. AA amyloidosis model mice

AA amyloidosis is the most common form of systemic amyloid disease induced in animals [46]. Mice especially have been used to induce amyloidosis. Several strains (CBA/J, C57B1/6J, C3H/Hej, BALB/cJ) are susceptible [47]. Animal models are considered pivotal for the study of genetic risk factors. The murine model of AA amyloidosis faithfully reproduces the pathogenesis of its human counterpart. Of the major substances used to induce amyloid in animal species, casein has been preferred [47]. Silver nitrate [48], Freund adjuvant [49], and lipopolysaccharide [50] injection also induce AA amyloidosis. Several drugs have been evaluated using the above animal models. For example, in clinical trials, tenidap treatment reduced levels of CRP and SAA in RA patients [51], and in 1996, Husebekk et al. reported that tenidap inhibited amyloid deposits in an AA amyloidosis model using CBA/J mice induced by complete Freund adjuvant [52]. However, they did not examine the levels of IL-1, TNF- α , and IL-6.

Triptolide isolated from *Tripterygium wilfordii* has anti-inflammatory effects on adjuvant-induced arthritis in rats and on immune cells including T cells, B cells, and monocyte [53, 54]. Cui et al. reported that triptolide inhibited splenic amyloid deposition in both rapid and chronic induction models of AA amyloidosis induced by casein in ICR mice. Triptolide also immediately decreased SAA and IL-6 levels without changes in IL-1 or TNF- α . They suggested that triptolide inhibits experimental murine amyloidosis via suppression of IL-6 [55]. Mihara et al. examined whether the anti-IL-6 receptor antibody MR16-1 inhibited the development of AA-amyloidosis in a transient and chronic mouse model using C57BL/6 mice induced by amyloid enhancing factor (AEF) and complete Freund adjuvant. In the transient model, administration of MR16-1 before the injection of AEF and adjuvant completely prevented amyloid deposition and normalized SAA production. A chronic model was induced by AEF injection into IL-6 transgenic mice. One week later MR16-1 was injected intravenously. MR16-1 decreased amyloid deposition even when injected 1 week after AEF injection, although MR16-1 only partially inhibited SAA and IL-6 levels in IL-6 transgenic mice [56]. Mice that constitutively express the human interleukin 6 (huIL6) proteins from a heritable transgene (H2-Ld-IL-6) begin to develop severe systemic AA amyloidosis. These mice were observed in a hunched posture and moribund state when they were as young as 3 to 5 months of age. The result suggested the possibility that AA amyloidosis is due to genetic rather than environmental factors [57]. In a search, we found no report indicating that the effects of TNF inhibitors in AA Amyloidosis model mice had been examined. IL-1 receptor antagonist partially decreased the mRNA of SAA in C57BL/6 mice using silver nitrate [58]. These studies in mouse models have provided strong evidence to support a pivotal role for IL-6 in the induction of SAA.

Next we describe the molecular mechanisms of the synergistic induction of SAA by IL-1, TNF- α , and IL-6.

4. Molecular mechanisms of serum amyloid A transcription

The former transcription model reported that the SAA2 gene is induced by NF- κ B and CAAT enhancer-binding protein β (C/EBP β) in response to stimulation by IL-1 together with IL-6 [59]. However, this induction model does not fully explain clinical results (fig. 4). Even if IL-6 signal transduction is inhibited, activation of NF- κ B signal still remains. However, anti-IL-6 therapy, but not anti-TNF [20, 21, 25-27] or IL-1 therapy [16], normalized the serum levels of SAA in AA amyloidosis patients [41-45]. It remains unclear whether STAT3, which is the main transcription factor of IL-6 signal transduction, plays a role in the transcriptional activation of the SAA gene. We investigated the exact induction mechanism of SAA by proinflammatory cytokines, and especially focused on the SAA1 gene, which is reported as a main amyloidogenic factor in AA amyloidosis [9].

4.1. IL-6 plays a critical role in the synergistic induction of the SAA gene by proinflammatory cytokines

We first established SAA isoforms via real time quantitative RT-PCR assay to examine various combination effects of proinflammatory cytokines. IL-6 and IL-1 or IL-6 and TNF- α induced synergistic expression of the SAA1 gene, but not IL-1 and TNF- α (fig. 5A). We confirmed the above results using each specific inhibitor in a triple stimulation with IL-6, IL-1, and TNF- α . Only Anti-IL-6R monoclonal antibody (Mab) completely inhibited the synergistic induction of both SAA1 and SAA2 mRNA (fig. 5B). We obtained almost the same

results with 3 typical hepatic cell lines, HepG2, Hep3B, and PLC/PRF/5. These results were in good agreement with clinical results of anti-cytokine therapy in inflammatory diseases that indicated that IL-6 plays a pivotal role in the synergistic induction of the SAA1 gene. Next, we sought to identify the signal transduction mechanism to activate the SAA1 gene. IL-6 signal transduction has 2 pathways. One is a MAPK-C/EBP β pathway and the other is a JAK-STAT pathway [62]. The JAK2 inhibitor AG490, but not the MEK1/2 inhibitor U0126, repressed the SAA1 gene expression in response to IL-1 β + IL-6 (fig. 5C) [60]. These data suggested that the JAK-STAT pathway plays an important role in SAA gene induction.

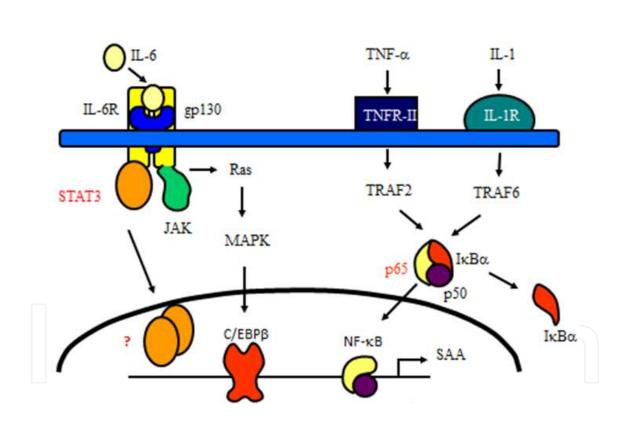

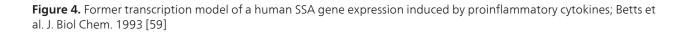

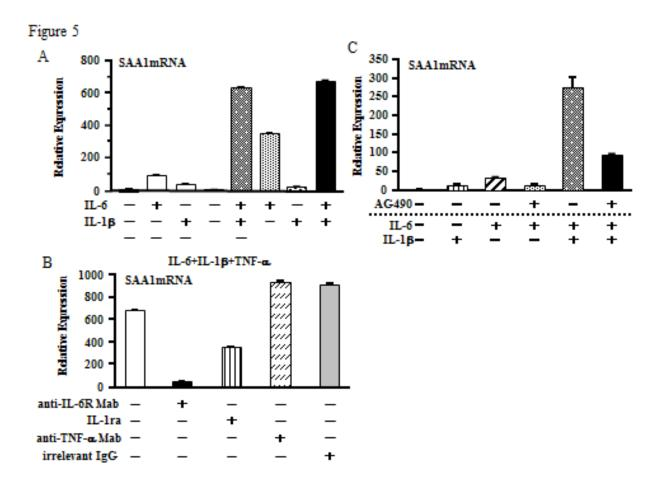

Figure 5. A) Combined effects of IL-6 (10 ng/mL), IL-1 β (0.1 ng/mL), and/or TNF- α (10 ng/mL) on the induction of SAA 1. (B) Inhibitory effects of anti-IL-6R monoclonal antibody (Mab) (25 μ g/ μ L), IL-1 receptor antagonist (Ra) (100 ng/mL), and anti-TNF- α Mab (4 μ g/ μ L) on the synergistic induction of SAA1 generated by triple stimulation of IL-6, IL-1 β , and TNF- α . Each specific reagent was incubated with HepG2 cells for 30 min prior to cytokine stimulation. (C) Effects of Jak2 kinase inhibitor-AG490 (100 μ M) on synergistic induction of SAA1 mRNA. HepG2 cells were treated with AG490 or DMSO alone for 30 min before cytokine stimulation. SAA1 mRNA levels in HepG2 cells were measured by real-time quantitative RT-PCR at 6 h after cytokine stimulation. Values are reported as mean (SD) of duplicate measurements.

4.2. Essential role of STAT3 for transcriptional activity of the SAA1 gene via the NF-κB RE-containing region after formation of a complex with NF-κB p65.

STAT3 binds to a γ -interferon activation sequence (GAS) such as sequence (-TTNNNGAA), and C-reactive protein (CRP), the acute-phase protein that is active in the response to IL-6, has a STAT3 response element (RE) (-TTCCCGAA) in its promoter [61]. However, the typical STAT3 RE was not found in the human SAA1 promoter. To examine the effect of STAT3 on SAA1 promoter activity, pEF-BOS dominant negative STAT3 Y705F (dn STAT3) or pEF-BOS wild type STAT3 (wt STAT3) HepG2 cells were co-transfected with pGL3-SAA1 promoter luciferase construct (-796/+24) (pGL3-SAA1) [63]. The co-expression of dn STAT3 completely inhibited pGL3-STAT1 expression, whereas the co-expression of wt STAT3 enhanced the transcriptional activity stimulated with IL-1 β + IL-6 (fig. 6A). These results indi-

cated that STAT3 plays a critical role in the transcriptional activity of the SAA1 gene. We examined the possibility that STAT3 might act on the transcriptional activity of SAA through the C/EBP β and NF- κ B RE-containing region.

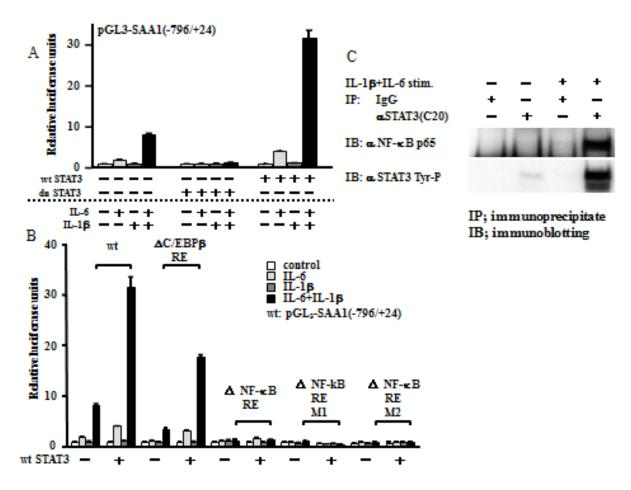

Figure 6. A) HepG2 cells were transfected with 0.5 μ g of pGL3-SAA1 (-796/+24) alone, or co-transfected with 0.5 μ g of pEF-BOS dominant negative STAT3 (dn STAT3) or pEF-BOS wild type STAT3 (wt STAT3), respectively. (B) 0.5 μ g of wt STAT3 was co-transfected with 0.5 μ g of pGL3-SAA1(-796/+24), pGL3-SAA1 Δ C/EBP β RE, pGL3-SAA1 Δ NF- κ B RE, pGL3-SAA1 NF- κ B RE M1 (**AGATCTATT**TCC), or M2 (CAGGGACTT**GTAC**). Cytokine stimulation was performed with IL-6 and/or IL-1 β for 3 h. The relative luciferase activity is expressed as mean (SD) of triplicate cultures and transfections. (C) Nuclear extracts of HepG2 cells stimulated with IL-1 and IL-6 were immunoprecipitated with the anti-STAT3 C-20 antibody. Western blots were performed as shown. IP: immunoprecipitate, IB: immunoblotting.

In our experimental results, the transcriptional activity of the SAA1 gene was partly decreased by deletion of CEBP- β RE and completely diminished by deletion of NF- κ B RE with co-expression of wt STAT3. These results suggest that STAT3 is involved in the transcriptional activity of SAA, most likely through NF- κ B RE (fig. 6B). Competitive binding of STAT3 and NF- κ B has been found in a rat γ -fibrinogen gene promoter that included a CTGGGAATCCC sequence [64]. It was reported that TCC was important for NF- κ B binding and that CTGGGAA was necessary for STAT3 binding. Based on these reports, we created 2 mutant constructs, pGL3-SAA1 NF- κ B RE M1 (AGATCTATTTCCC) and M2 (CAGG-GACTTGTAC). We expected that STAT3 would bind to NF- κ B RE M2 but not to NF- κ B RE M1. However, neither transfection with NF- κ B RE M1 nor M2 resulted in transcriptional activity, even when WT STAT3 was co-expressed (fig. 6B). We hypothesized that STAT3 forms a complex with NF- κ B and augments the transcriptional activity of the human SAA gene. To examine our hypothesis, we performed IP-western blot for STAT3 and NF- κ B. Figure 6C clearly shows that STAT3 is associated with NF- κ B p65 following IL-1 β + IL-6 treatment [63]. However, no specific band of NF- κ B p50 was detected. These findings were consistent with those reported by Betts et al. that overexpression of NF- κ B p65 but not p50 enhanced the transcriptional activity of human SAA2 in a dose-dependent manner [59], and demonstrating that crosstalk between STAT3 and NF- κ B p65 contributes to the transcriptional augmentation of SAA by IL-1 β + IL-6 stimulation.

4.3. STAT3 acts on the SAA1 promoter by means of a newly discovered *cis*-acting mechanism.

Next, we investigated how STAT3 contributes to the formation of the transcriptional complex comprising NF-κB, C/EBPβ, and STAT3. STAT3 is reportedly associated with p300 [65], which indicates the possibility that heteromeric complex formation of STAT3, NF-kB p65, and p300 is involved in the transcriptional activity of the human SAA gene. To examine this possibility, we performed a chromatin immunoprecipitation (Ch-IP) assay using chromatin isolated from HepG2 cells. STAT3 and p300 were clearly recruited to the SAA1 promoter region (-226 /+24) in response to IL-6 or IL-1 β + IL-6, and weakly recruited by IL-1 β . NF- κ B p65 was recruited by IL-1 or IL-1 β + IL-6 and weakly recruited by IL-6 [63] (fig. 7A). When we performed a luciferase assay using pGL3-SAA1 (-226/+24) co-transfected with p300 wt in pCMVβ (wt p300) and wt STAT3, we found that co-expression of wt p300 alone did not augment the luciferase activity of pGL3-SAA1 (-226/+24), but that co-expression of wt p300 with wt STAT3 dramatically enhanced the luciferase activity in a dose-dependent manner (fig. 7B). These results suggest that STAT3 interacts with p300 in the transcriptional activity of the human SAA gene by forming a transcriptional complex with NF-kB p65 and p300 on the SAA promoter region. However, it still remains to be determined how STAT3 binds to the promoter region of the SAA1 gene, because no typical STAT3 RE has been located. To address this, we performed DNA affinity chromatography using a wt SAA1 probe. We hypothesized that the formation of a STAT3-NF-kB p65 complex might confer STAT3 binding affinity to the SAA1 promoter. From our result and study of rat γ -fibrinogen, we focused our attention on the 3' site of NF-kB RE (CAGGGACTTTCCCCAGGGAC) as a candidate STAT3 binding site because the sequence contiguous to the NF-κB RE might have influenced the binding affinity of STAT3. To test this hypothesis, we created SAA1 mt NF-кB RE M3 (CAGGGACTTTCCCAGATCTA). As expected, the specific bands of STAT3 from the nuclear extracts of HepG2 cells after IL-1 β + IL-6 stimulation were decreased by the SAA1 mt NF-κB RE M3 compared to the wt SAA1 probe, although the specific bands of NF-κB p65 were found almost intact, as with the wt SAA1 (fig. 7C). We were able to demonstrate that STAT3 acts on the human SAA promoter via a newly discovered cis-acting mechanism, namely, the formation of a heteromeric complex containing STAT3, NF-KB 65, and p300.

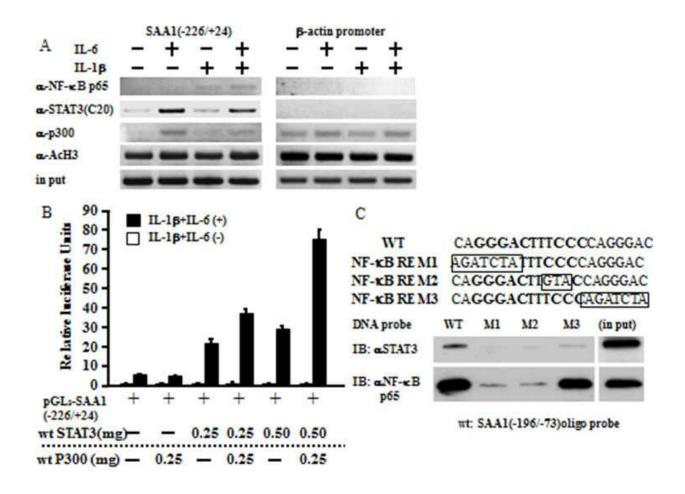

Figure 7. A) ChIP assays demonstrate recruitment patterns of STAT3, NF- κ B p65 and p300 on the SAA1 promoter (-226/+24) from HepG2 cells treated with IL-6 and/or IL-1 • for 30 min. Anti-AcH3 antibody was used as a positive control for this assay. (B) HepG2 cells were transfected with pGL3-SAA1 (-226/+24) (0.5 µg), 0.25 µg of p300 wild type in pCMV β (wt p300), and/or 0.25–0.5 µg of wt STAT3. IL-1 and IL-6 stimulation was performed for 3 h. Relative luciferase activity is expressed as the mean (SD) of triplicate cultures and transfections. (C) DNA affinity chromatography was performed with 200 µg of the nuclear extracts from HepG2 cells after cytokine stimulation. The nuclear extracts were mixed with 1 µg of biotinylated DNA probe and 50 µl of streptavidin-Dynabeads was added to the samples, mixed, and collected with a magnet. The trapped proteins were analyzed by western blotting.

We have formulated a schematic model to describe the synergistic induction of the human SAA gene by IL-1 β , TNF- α , and IL-6 stimulation (fig. 8A). This model explains the effect of anti-cytokine therapy on the transactivation of SAA. Anti-TNF α or anti-IL-1 therapy reduced NF- κ B signaling pathways but they were not eliminated, because the NF- κ B signaling pathway is activated by various stimulations, including toll-like receptors and other cytokines [66]. Consequently, the transcriptional complex on the SAA promoter remained after Anti-TNF α or IL-1 therapy (fig. 8B). On the other hand, IL-6 family cytokines, excluding IL-6 but including oncostatin M, IL-11, and LIF, have little influence on the production of acute phase proteins [68]. IL-6 blocking therapy inhibits the activation of STAT3 and C/EBP β , and prevents the formation of the transcriptional complex on the SAA promoter (fig. 8C). It is well known anti-TNF- α decreases serum levels of IL-6 [67], which indicates that the effect of anti-TNF- α therapy represes the serum levels of SAA by decreasing IL-6.

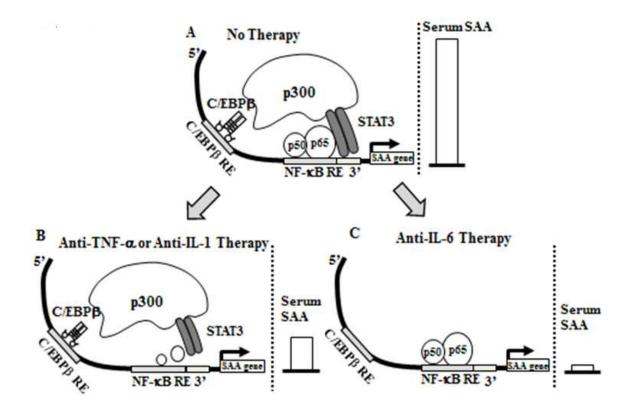

Figure 8. Effects of anti-cytokine therapy on the cytokine-driven transcriptional activity of human SAA gene. (A) Cytokine stimulation caused the formation around NF- κ B RE of a heteromeric complex with STAT3 and NF- κ B p65. STAT3, which is assumed to interact with the 3'-site of NF- κ B RE, recruits the co-activator p300, which then coordinate the interaction of NF- κ B p65, STAT3, and C/EBP, β thus resulting in the augmentation of transcriptional activity of human SAA gene. (B) anti-TNF α or IL-1 therapy reduce the activity of NF- κ B signaling pathway, however, transcriptional complex are still remained. (C) anti-IL-6 therapy inhibits the activation of STAT3 and C/EBP, β , and eliminates the formation of the transcriptional complex on the SAA promoter.

5. Conclusion

Patients with AA amyloidosis whose SAA concentrations remain in the low-normal range [14, 15] have been reported to have a better prognosis. From the clinical point of view, our findings indicate that anti-IL-6 therapy is the most rational and promising therapy for AA amyloidosis patients via normalization of SAA level. In addition, our study is a new clinical research approach 'from bedside to bench' and directly lead to a better understanding of the pathogenesis of several inflammatory diseases.

Acknowledgement

This. study was supported by the Ministry of Education, Culture, Sports, Science and Technology of Japan, the Ministry of Health, Labor and Welfare of Japan, and the Osaka Foundation for Promotion of Clinical Immunology.

Author details

Keisuke Hagihara, Syota Kagawa, Yuki Kishida and Junsuke Arimitsu

*Address all correspondence to: k.hagihara@imed3.med.osaka-u.ac.jp

Department of Kampo medicine (Traditional Japanese medicine), Osaka University Graduate School of Medicine, Osaka, Japan

References

- [1] Pettersson T, Konttinen YT & Maury CPJ. Treatment strategies for amyloid A amyloidosis. Expert Opinion on Pharmacotherapy 2008;9(12) 2117-2128.
- [2] De Beer FC, Mallya RK, Fagan EA, Lanham JG, Hughes GR, Pepys MB. Serum amyloid-A protein concentration in inflammatory diseases and its relationship to the incidence of reactive systemic amyloidosis. Lancet 1982;31(2) 231-234.
- [3] Myllykangas-Luosujärvi R, Aho K, Kautiainen H, Hakala M. Amyloidosis in a nationwide series of 1666 subjects with rheumatoid arthritis who died during 1989 in Finland. Rheumatology 1999;38(6) 499-503.
- [4] Laiho K, Tiitinen S, Kaarela K, Helin H, Isomäki H. Secondary amyloidosis has decreased in patients with inflammatory joint disease in Finland. Clin Rheumatol 1999;18(2) 122-123.
- [5] Hazenberg BP, van Rijswijk MH. Where has secondary amyloid gone? Ann Rheum Dis 2000;59(8) 577-579.
- [6] Tunca M, Akar S, Onen F, Ozdogan H, Kasapcopur O, Yalcinkaya F, Tutar E, Ozen S, Topaloglu R, Yilmaz E, Arici M, Bakkaloglu A, Besbas N, Akpolat T, Dinc A, Erken E. Turkish FMF Study Group. Familial Mediterranean fever (FMF) in Turkey: results of a nationwide multicenter study. Medicine 2005;84(1) 1-11.
- [7] Touitou I, Sarkisian T, Medlej-Hashim M, Tunca M, Livneh A, Cattan D, Yalçinkaya F, Ozen S, Majeed H, Ozdogan H, Kastner D, Booth D, Ben-Chetrit E, Pugnère D, Michelon C, Séguret F, Gershoni-Baruch R. International Study Group for Phenotype-Genotype Correlation in Familial Mediterranean Fever. Country as the primary risk factor for renal amyloidosis in familial Mediterranean fever. Arthritis Rheum 2007;56(5) 1706-1712.
- [8] Greenstein AJ, Sachar DB, Panday AK, Dikman SH, Meyers S, Heimann T, Gumaste V, Werther JL, Janowitz HD. Amyloidosis and inflammatory bowel disease. A 50-year experience with 25 patients. Medicine 1992;71(5) 261-270.
- [9] Uhlar CM, Whitehead AS. Serum amyloid A, the major vertebrae acute-phase reactant. Eur J Biochem 1999;265(2):501-23.

- [10] Buxbaum JN, Tagoe CE. The genetics of the amyloidoses. Annu Rev Med 2000;51 543-569.
- [11] Liepnieks JJ, Kluve-Beckerman B, Benson MD. Characterization of amyloid A protein in human secondary amyloidosis: the predominant deposition of serum amyloid A1. Biochim Biophys Acta 1995;1270(1) 81-86.
- [12] Baba S, Masago SA, Takahashi T, Kasama T, Sugimura H, Tsugane S, Tsutsui Y, Shirasawa H. A novel allelic variant of serum amyloid A, SAA1c: genomic evidence, evolution, frequency, and implication as a risk factor for reactive systemic AAamyloidosis. Hum Mol Genet 1995;4(6) 1083-1087.
- [13] Moriguchi M, Terai C, Kaneko H, Koseki Y, Kajiyama H, Uesato M, Inada S, Kamatani N. A novel single nucleotide polymorphism at the 50-flanking region of SAA1 associated with risk of type AA amyloidosis secondary to rheumatoid arthritis. Arthritis Rheum 2001;44(6) 1256-1272.
- [14] Gillmore JD, Lovat LB, Persey MR, Pepys MB, Hawkins PN. Amyloid load and clinical outcome in AA amyloidosis in relation to circulating concentration of serum amyloid A protein. Lancet 2001;358(9275) 24-29.
- [15] Lachmann HJ, Goodman HJ, Gilbertson JA, Gallimore JR, Sabin CA, Gillmore JD, Hawkins PN. Natural history and outcome in systemic AA amyloidosis. N Engl J Med 2007;356(23) 2361-2371.
- [16] Nam JL, Winthrop KL, van Vollenhoven RF, Pavelka K, Valesini G, Hensor EM, Worthy G, Landewé R, Smolen JS, Emery P, Buch MH. Current evidence for the management of rheumatoid arthritis with biological disease-modifying antirheumatic drugs: a systematic literature review informing the EULAR recommendations for the management of RA. Ann Rheum Dis 2010;69(6) 976-986.
- [17] Nowak B, Jeka S, Wiland P, Szechiński J. Rapid and complete resolution of ascites and hydrothorax due to nephrotic syndrome caused by renal amyloidosis in a patient with juvenile chronic arthritis treated with adalimumab. Joint Bone Spine 2009;76(2) 217-219.
- [18] Elkayam O, Hawkins, PN, Lachmann H, Yaron M & Caspi D. Rapid and complete resolution of proteinuria due to renal amyloidosis in a patient with rheumatoid arthritis treated with infliximab. Arthritis & Rheumatism 2002;46(10) 2571-2573.
- [19] Verschueren P, Lensen F, Lerut E, Claes K, De Vos R, Van Damme B, Westhovens R. Benefit of anti-TNF alpha treatment for nephrotic syndrome in a patient with juvenile inflammatory bowel disease associated spondyloarthropathy complicated with amyloidosis and glomerulonephritis. Ann Rheum Dis 2003;62(4) 368-369.
- [20] Ortiz-Santamaria V, Valls-Roc M, Sanmarti M & Olive A. Anti-TNF treatment in secondary amyloidosis. Rheumatology 2003;42(11) 1425-1426.
- [21] Gottenberg J-E, Merle-Vincent F, Bentaberry F, Allanore Y, Berenbaum F, Fautrel B, Combe B, Durbach A, Sibilia J, Dougados M & Mariette X. Anti-tumor necrosis factor

alpha therapy in fifteen patients with AA amyloidosis secondary to inflammatory arthritides: a followup report of tolerability and efficacy. Arthritis & Rheumatism 2003;48(7) 2019-2024.

- [22] Smith GR, Tymms KE, Falk M. Etanercept treatment of renal amyloidosis complicating rheumatoid arthritis. Intern Med J 2004;34(9-10) 570-572.
- [23] Ravindran J, Shenker N, Bhalla AK, Lachmann H & Hawkins P. Case report: response in proteinuria due to AA amyloidosis but not Felty's syndrome in a patient with rheumatoid arthritis treated with TNF-alpha blockade. Rheumatology 2004;43(2) 669-672.
- [24] Perry ME, Stirling A, Hunter JA. Effect of etanercept on serum amyloid A protein (SAA) levels in patients with AA amyloidosis complicating inflammatory arthritis. Clin Rheumatol 2008;27(7) 923-925.
- [25] Kuroda T, Wada Y, Kobayashi D, Murakami S, Sakai T, Hirose S, Tanabe N, Saeki T, Nakano M, Narita I. Effective anti-TNF-alpha therapy can induce rapid resolution and sustained decrease of gastroduodenal mucosal amyloid deposits in reactive amyloidosis associated with rheumatoid arthritis. J Rheumatol 2009;36(11) 2409-2415.
- [26] Nakamura T, Higashi S, Tomoda K, Tsukano M, Shono M. Etanercept can induce resolution of renal deterioration in patients with amyloid A amyloidosis secondary to rheumatoid arthritis. Clin Rheumatol 2010;29(12) 1395-1401.
- [27] Fernández-Nebro A, Olivé A, Castro MC, Varela AH, Riera E, Irigoyen MV, García de Yébenes MJ, García-Vicuña R. Long-term TNF-alpha blockade in patients with amyloid A amyloidosis complicating rheumatic diseases. Am J Med 2010;123(5) 454-461.
- [28] Metyas S, Arkfeld DG, Forrester DM, Ehresmann GR. Infliximab treatment of Familial Mediterranean fever and its effect on secondary AA amyloidosis. J Clin Rheumatol 2004;10(3) 134-137.
- [29] Boscá MM, Pérez-Baylach CM, Solis MA, Antón R, Mayordomo E, Pons S, Mínguez M, Benages A. Secondary amyloidosis in Crohn's disease: treatment with tumour necrosis factor inhibitor. Gut 2006;55(2) 294-295.
- [30] Elliott MJ, Maini RN, Feldmann M, Long-Fox A, Charles P, Katsikis P, Brennan FM, Walker J, Bijl H, Ghrayeb J, et al. Treatment of rheumatoid arthritis with chimeric monoclonal antibodies to tumor necrosis factor alpha. Arthritis Rheum 1993;36(12) 1681-1690.
- [31] Charles P, Elliott MJ, Davis D, Potter A, Kalden JR, Antoni C, Breedveld FC, Smolen JS, Eberl G, deWoody K, Feldmann M, Maini RN. Regulation of cytokines, cytokine inhibitors, and acute-phase proteins following anti-TNF-alpha therapy in rheumatoid arthritis. J Immunol 1999;163(3) 1521-1528.
- [32] Hawkins PN, Lachmann HJ, McDermott MF. Interleukin-1-receptor antagonist in the Muckle-Wells syndrome. N Engl J Med 2003;348(25) 2583-2584.

- [33] Thornton BD, Hoffman HM, Bhat A, Don BR. Successful treatment of renal amyloidosis due to familial cold autoinflammatory syndrome using an interleukin 1 receptor antagonist. Am J Kidney Dis 2007;49(3) 477-481.
- [34] Moser C, Pohl G, Haslinger I, Knapp S, Rowczenio D, Russel T, Lachmann HJ, Lang U, Kovarik J. Successful treatment of familial Mediterranean fever with Anakinra and outcome after renal transplantation. Nephrol Dial Transplant 2009;24(2) 676-678.
- [35] Bilginer Y, Ayaz NA, Ozen S. Anti-IL-1 treatment for secondary amyloidosis in an adolescent with FMF and Behçet's disease. Clin Rheumatol 2010;29(2) 209-210.
- [36] Aït-Abdesselam T, Lequerré T, Legallicier B, François A, Le Loët X, Vittecoq O. Anakinra efficacy in a Caucasian patient with renal AA amyloidosis secondary to cryopyrin-associated periodic syndrome. Joint Bone Spine 2010;77(6) 616-617.
- [37] Nishimoto N, Yoshizaki K, Miyasaka N, Yamamoto K, Kawai S, Takeuchi T, Hashimoto J, Azuma J, Kishimoto T. Treatment of rheumatoid arthritis with humanized anti-interleukin-6 receptor antibody: a multicenter, double-blind, placebo-controlled trial. Arthritis Rheum 2004;50(6) 1761-1769.
- [38] Yokota S, Miyamae T, Imagawa T, Iwata N, Katakura S, Mori M, Woo P, Nishimoto N, Yoshizaki K, Kishimoto T. Therapeutic efficacy of humanized recombinant antiinterleukin-6 receptor antibody in children with systemic-onset juvenile idiopathic arthritis. Arthritis Rheum 2005;52(3) 818-825.
- [39] Nishimoto N, Kanakura Y, Aozasa K, Johkoh T, Nakamura M, Nakano S, Nakano N, Ikeda Y, Sasaki T, Nishioka K, Hara M, Taguchi H, Kimura Y, Kato Y, Asaoku H, Kumagai S, Kodama F, Nakahara H, Hagihara K, Yoshizaki K, Kishimoto T. Humanized anti-interleukin-6 receptor antibody treatment of multicentric Castleman disease. Blood 2005;106(8) 2627-2632.
- [40] Nishimoto N, Yoshizaki K, Maeda K, Kuritani T, Deguchi H, Sato B, Imai N, Suemura M, Kakehi T, Takagi N, Kishimoto T. Toxicity, pharmacokinetics, and dosefinding study of repetitive treatment with the humanized anti-interleukin 6 receptor antibody MRA in rheumatoid arthritis. Phase I/II clinical study. J Rheumatol 2003;30(7) 1426-1435.
- [41] Okuda Y, Takasugi K. Successful use of a humanized anti-interleukin-6 receptor antibody, tocilizumab, to treat amyloid A amyloidosis complicating juvenile idiopathic arthritis. Arthritis Rheum 2006;54(9) 2997-3000.
- [42] Nishida S, Hagihara K, Shima Y, Kawai M, Kuwahara Y, Arimitsu J, Hirano T, Narazaki M, Ogata A, Yoshizaki K, Kawase I, Kishimoto T, Tanaka T. Rapid improvement of AA amyloidosis with humanised anti-interleukin 6 receptor antibody treatment. Ann Rheum Dis 2009;68(7) 1235-1236.
- [43] Sato H, Sakai T, Sugaya T, Otaki Y, Aoki K, Ishii K, Horizono H, Otani H, Abe A, Yamada N, Ishikawa H, Nakazono K, Murasawa A, Gejyo F. Tocilizumab dramati-

cally ameliorated life-threatening diarrhea due to secondary amyloidosis associated with rheumatoid arthritis. Clin Rheumatol 2009;28(9) 1113-1116.

- [44] Inoue D, Arima H, Kawanami C, Takiuchi Y, Nagano S, Kimura T, Shimoji S, Mori M, Tabata S, Yanagita S, Matsushita A, Nagai K, Imai Y, Takahashi T. Excellent therapeutic effect of tocilizumab on intestinal amyloid a deposition secondary to active rheumatoid arthritis. Clin Rheumatol 2010;29(10) 1195-1197.
- [45] Kishida D, Okuda Y, Onishi M, Takebayashi M, Matoba K, Jouyama K, Yamada A, Sawada N, Mokuda S, Takasugi K. Successful tocilizumab treatment in a patient with adult-onset Still's disease complicated by chronic active hepatitis B and amyloid A amyloidosis. Mod Rheumatol 2011;21(2) 215-218.
- [46] Gruys E, Snel FW. Animal models for reactive amyloidosis. Baillieres Clin Rheumatol 1994;8(3) 599-611.
- [47] Cohen AS, Shirahama T. Animal model for human disease: spontaneous and induced amyloidosis. Am J Pathol 1972;68(2) 441-444.
- [48] Ishihara T. Experimental amyloidosis using silver nitrate--electron microscopic study on the relationship between silver granules, amyloid fibrils and reticuloendothelial system. Acta Pathol Jpn 1973;23(3) 439-464.
- [49] Sri Ram J, DeLellis RA, Glenner GG. Amyloid. IV. Is human amyloid immunogenic? Int Arch Allergy Appl Immunol 1968;34(3) 269-282.
- [50] Sipe JD. Induction of the acute-phase serum protein SAA requires both RNA and protein synthesis. Br J Exp Pathol 1978;59(3) 305-310.
- [51] Blackburn WD Jr, Prupas HM, Silverfield JC, Poiley JE, Caldwell JR, Collins RL, Miller MJ, Sikes DH, Kaplan H, Fleischmann R, et al. Tenidap in rheumatoid arthritis. A 24-week double-blind comparison with hydroxychloroquine-plus-piroxicam, and piroxicam alone. Arthritis Rheum 1995;38(10) 1447-1456.
- [52] Husebekk A, Stenstad T. Experimental AA-amyloidosis in mice is inhibited by treatment with the anti-rheumatic drug tenidap. Scand J Immunol 1996;43(5) 551-555.
- [53] Chang DM, Chang WY, Kuo SY, Chang ML. The effects of traditional antirheumatic herbal medicines on immune response cells. J Rheumatol 1997;24(3) 436-441.
- [54] Qiu D, Zhao G, Aoki Y, Shi L, Uyei A, Nazarian S, Ng JC, Kao PN. Immunosuppressant PG490 (triptolide) inhibits T-cell interleukin-2 expression at the level of purinebox/nuclear factor of activated T-cells and NF-kappaB transcriptional activation. J Biol Chem 1999;274(19) 13443-13450.
- [55] Cui D, Hoshii Y, Kawano H, Sugiyama S, Gondo T, Liu Y, Ishihara T. Experimental AA amyloidosis in mice is inhibited by treatment with triptolide, a purified traditional Chinese medicine. Int Immunopharmacol 2007;7(9) 1232-1240.

- [56] Mihara M, Shiina M, Nishimoto N, Yoshizaki K, Kishimoto T, Akamatsu K. Anti-interleukin 6 receptor antibody inhibits murine AA-amyloidosis. J Rheumatol 2004;31(6) 1132-1138.
- [57] Wall JS, Richey T, Allen A, Donnell R, Kennel SJ, Solomon A. Quantitative tomography of early-onset spontaneous AA amyloidosis in interleukin 6 transgenic mice.
 Comp Med 2008;58(6) 542-550.
- [58] Grehan S, Herbert J, Whitehead AS. Down-regulation of the major circulating precursors of proteins deposited in secondary amyloidosis by a recombinant mouse interleukin-1 receptor antagonist. Eur J Immunol 1997;27(10) 2593-2599.
- [59] Betts JC, Cheshire JK, Akira S, Kishimoto T, Woo P. The role of NF-kappa B and NF-IL6 transactivating factors in the synergistic activation of human serum amyloid A gene expression by interleukin-1 and interleukin-6. J Biol Chem 1993;268(34) 25624-25631.
- [60] Hagihara K, Nishikawa T, Isobe T, Song J, Sugamata Y, Yoshizaki K. IL-6 plays a critical role in the synergistic induction of human serum amyloid A (SAA) gene when stimulated with proinflammatory cytokines as analyzed with an SAA isoform realtime quantitative RT-PCR assay system. Biochem Biophys Res Commun 2004;314(2) 363-369.
- [61] Zhang Z, Fuentes NL, Fuller GM. Characterization of the IL-6 responsive elements in the gamma fibrinogen gene promoter. J Biol Chem 1995;270(41) 24287-24291.
- [62] Akira S. IL-6-regulated transcription factors. Int J Biochem Cell Biol 1997;29(12) 1401-1418.
- [63] Hagihara K, Nishikawa T, Sugamata Y, Song J, Isobe T, Taga T, Yoshizaki K. Essential role of STAT3 in cytokine-driven NF-kappaB-mediated serum amyloid A gene expression. Genes Cells 2005;10(11) 1051-1063.
- [64] Zhang Z, Fuller GM. Interleukin 1beta inhibits interleukin 6-mediated rat gamma fibrinogen gene expression. Blood 2000;96(10) 3466-3472.
- [65] Nakashima K, Yanagisawa M, Arakawa H, Kimura N, Hisatsune T, Kawabata M, Miyazono K, Taga T. Synergistic signaling in fetal brain by STAT3-Smad1 complex bridged by p300. Science 1999;284(5413) 479-482.
- [66] Li Q, Verma IM. NF-kappaB regulation in the immune system. Nat Rev Immunol 2002;2(10) 725-734.
- [67] Feldmann M, Maini RN. Anti-TNF alpha therapy of rheumatoid arthritis: what have we learned? Annu Rev Immunol 2001;19 163-196.
- [68] Feldmann M, Brennan FM, Maini RN. Role of cytokines in rheumatoid arthritis. Annu Rev Immunol 1996;14 397-440.