

# We are IntechOpen, the world's leading publisher of Open Access books Built by scientists, for scientists

6,900

Open access books available

186,000

International authors and editors

200M

Downloads

Our authors are among the

154

Countries delivered to

TOP 1%

most cited scientists

12.2%

Contributors from top 500 universities



WEB OF SCIENCE™

Selection of our books indexed in the Book Citation Index  
in Web of Science™ Core Collection (BKCI)

Interested in publishing with us?  
Contact [book.department@intechopen.com](mailto:book.department@intechopen.com)

Numbers displayed above are based on latest data collected.  
For more information visit [www.intechopen.com](http://www.intechopen.com)



# Impact of White Matter Damage After Stroke

Robert Lindenberg<sup>1,2</sup> and Rüdiger J. Seitz<sup>3,4</sup>

<sup>1</sup>*Department of Neurology, Beth Israel Deaconess Medical Center and Harvard Medical School, Boston, Massachusetts,*

<sup>2</sup>*Department of Neurology, Charité – Universitätsmedizin Berlin, Berlin,*

<sup>3</sup>*Department of Neurology, University Hospital Düsseldorf and Biomedical Research Centre, Heinrich-Heine-University Düsseldorf*

<sup>4</sup>*Florey Neuroscience Institutes, Melbourne, Victoria,*

<sup>1</sup>USA

<sup>2,3</sup>Germany

<sup>4</sup>Australia

## 1. Introduction

Ischemic stroke is one of the leading causes of persistent disability in Western countries (Bejot *et al.*, 2007). It results from cessation of blood supply due to an occlusion of a cerebral artery. Many patients benefit from thrombolysis with the approved drug recombinant tissue plasminogen activator (rtPA). Nevertheless, the clinical effect of intravenously administered rtPA is variable (Hallevi *et al.*, 2009; Wahlgren *et al.*, 2008) which is of particular importance for middle cerebral artery (MCA) stroke: It has been demonstrated that early artery recanalisation yields unevenly distributed, circumscribed infarct lesions within the MCA territory with a great potential for functional recovery; in contrast, failed recanalisation results in large infarcts with a limited potential for functional recovery (Figure 1). Accordingly, an important factor contributing to recovery from stroke is the early restoration of cerebral blood flow. Spontaneous recovery is known to continue for the subsequent weeks to months (Cramer, 2008). Furthermore, recovery can be facilitated by dedicated rehabilitative training with greater effects in greater dosing of training (Kwakkel, 2006) even years after the stroke (Stinear *et al.*, 2007).

Animal studies (Dancause *et al.*, 2005) as well as imaging and electrophysiological studies in humans (Butefisch *et al.*, 2006) have suggested that recovery is brought about by cerebral plasticity. Cerebral plasticity pertains to *functional* changes such as synaptic efficiency as well as *structural* changes such as synaptic sprouting (Dancause *et al.*, 2005; Nudo *et al.*, 1996). Even in the adult brain, a loss of hand motor function due to small cortical lesions within the sensorimotor cortex can be completely restored (Binkofski and Seitz, 2004). However, there are limits to plasticity. For example, severe damage to major pathways such as the pyramidal tract (PT) can be compensated for to some extent, but full functional recovery is often not possible (Lang and Schieber, 2004).

To date, neuroimaging studies of brain infarcts have mostly examined grey matter alterations. Recent advances in diffusion tensor imaging (DTI) and lesion-symptom

mapping techniques provided novel ways to investigate the white matter in the context of recovery from stroke (Johansen-Berg *et al.*, 2010). The crucial role of the white matter for functional outcome can be illustrated by the observation that small cortical infarcts, e.g. in the precentral gyrus, typically allow for profound recovery from stroke, whereas infarcts of similar volume in the peri-ventricular white matter or the internal capsule may induce a severe and persistent hemiparesis (Kretschmann, 1988; Wenzelburger *et al.*, 2005). Focusing on DTI and lesion mapping, we will discuss recent studies that established white matter damage as an important factor for functional outcome in the acute stroke phase. Furthermore, alterations of fibre tracts will be presented as a critical determinant of functional recovery due to cerebral plasticity in the subacute and chronic phases after stroke.

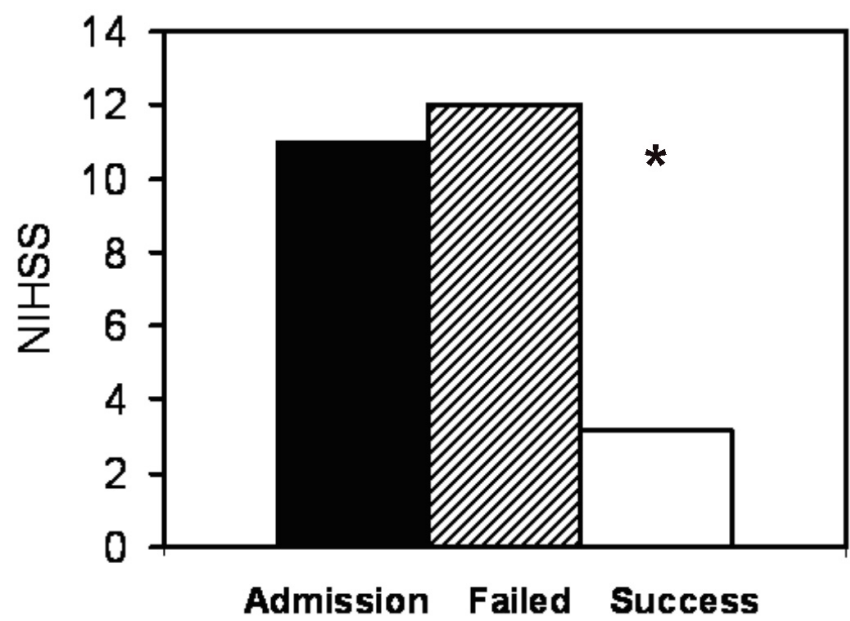

Fig. 1. Neurological deficit as assessed with the NIHSS in 108 MCA stroke patients. Successful thrombolysis with early MCA recanalization resulted in a significant neurological improvement (\*:  $p<0.0001$ ). Adapted from (Seitz *et al.*, 2009).

2. Lesion mapping in the acute phase after stroke

Different modalities of magnetic resonance imaging (MRI) are widely used to visualise brain lesions. In acute stroke, perfusion-weighted imaging (PWI) and diffusion-weighted imaging (DWI) can identify the area of acute ischemia. After reperfusion, PWI deficits can be resolved (Davis *et al.*, 2008; Seitz *et al.*, 2005), and also DWI alterations are partly reversible (Kranz and Eastwood, 2009). By use of lesion mapping it has been found that the hemispheric white matter is preferentially affected in patients with major MCA stroke as compared to patients with lesion regression (Stoeckel *et al.*, 2007). Similarly, patients with a lacking response to rtPA and no recanalization of the MCA, showed larger brain lesions with greater hemispheric white matter damage than those with successful thrombolysis (Seitz *et al.*, 2009). The large infarct lesions in patients non-responsive to thrombolysis occurred adjacent to the insular cortex and basal ganglia in the internal capsule and periventricular white matter and were predicted by the maximal perfusion deficit in the acute phase of stroke. These infarcts corresponded to the type II.2 MCA infarcts as described

recently (Seitz and Donnan, 2010). Note the close topographic correspondence of the mean area of the most severe perfusion deficit, the DWI abnormalities, and the lesion overlap in the periventricular white matter found in the patients with severe MCA stroke (Figure 2). Since the structural alterations project onto the corona radiate, the corresponding damage of well-defined fibre bundles – such as corticospinal motor tracts – can be assessed specifically by electrophysiology and MRI techniques such as DTI in order to correlate imaging measures with parameters of functional outcome.

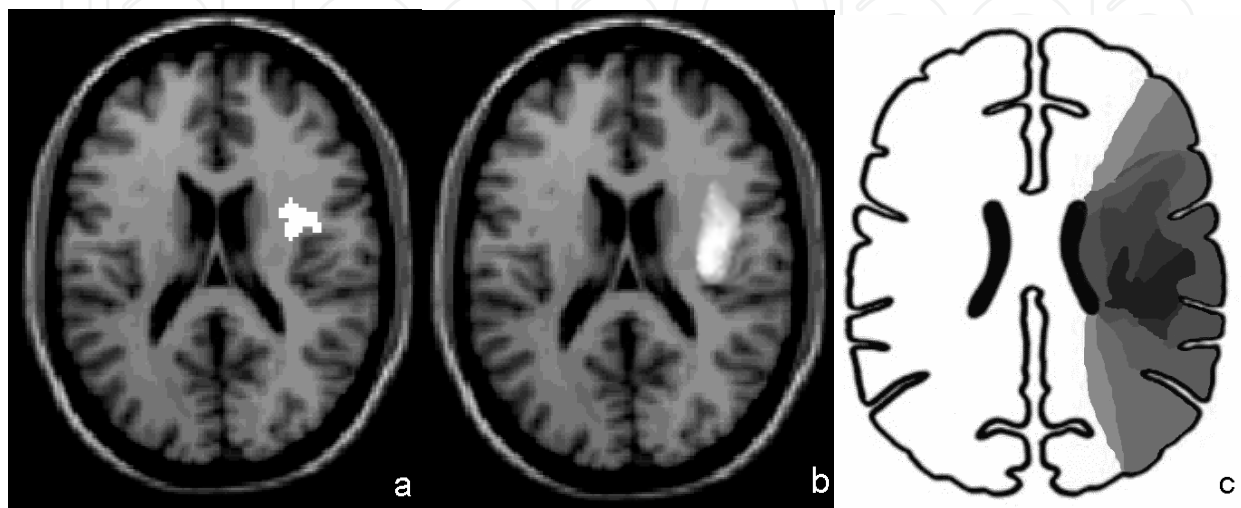

Fig. 2. Lesion pattern in severe MCA stroke. a) Area of the maximal PWI deficit in severely as compared to slightly affected patients. b) Area of common DWI-changes before acute stroke therapy (n=64). c) Overlap of the residual infarct lesions in hemispheric white matter (n=13). Adapted from (Seitz *et al.*, 2009; Stoeckel *et al.*, 2007).

### 3. Diffusion tensor imaging: Methodological considerations

DTI allows for inferences of the microstructural status of regions of interest in the white matter or reconstructed tracts (Beaulieu, 2009). DTI is a DWI technique that uses the measurement of Brownian motion of water molecules in different directions to reconstruct three-dimensional images of diffusivity (Jones, 2008). Whereas molecules can diffuse relatively freely in water, structural boundaries such as cell membranes or myelin sheaths cause restrictions and yield anisotropic diffusion (Beaulieu, 2002). The degree of diffusion anisotropy can then be used to characterise neural tissue and reveal potential pathological processes (Beaulieu, 2002; Jones, 2008). As an example, Figure 3 shows images of fibre distributions according to the main directions of diffusivity in each voxel of the image. Here, the colour-coding allows for the detection of diffusion abnormalities. Main diffusion directions of single voxels also provide the basis for deterministic tractography, which reconstructs trajectories through a combination of adjacent voxels with similar main directions. Probabilistic tractography, in contrast, propagates numerous pathways through the tensor field so that each voxel can be coded with a number that reflects its likelihood of being connected with a given seed region from which the tracking is started (see (Jones, 2008) for a review).

With both the deterministic and probabilistic approaches, major fibre bundles can be reliably reconstructed (Mori and Zhang, 2006; Wakana *et al.*, 2004). Furthermore,

tractography not only allows for the visualisation of tract alterations after lesions, but can be used to quantify those alterations (Johansen-Berg and Behrens, 2006). Furthermore, fractional anisotropy (FA) has been used to describe microstructural abnormalities of white matter. FA indicates the coherence of aligned fibres and is calculated from directional diffusivities (axial and radial). Based on animal experiments, axial diffusivity is thought to primarily reflect axonal integrity whereas radial diffusivity has been suggested to relate to myelin degradation (Acosta-Cabronero *et al.*, 2009; Naismith *et al.*, 2009; Sidaros *et al.*, 2008; Song *et al.*, 2003; Sun *et al.*, 2008). However, the model of a specific relationship of directional diffusivities with discrete pathological processes such as axonal damage or demyelination is controversial, especially in regions of complex fibre architecture (Wheeler-Kingshott and Cercignani, 2009). Interpretations of these parameters with respect to “fibre integrity” should therefore be made with caution.

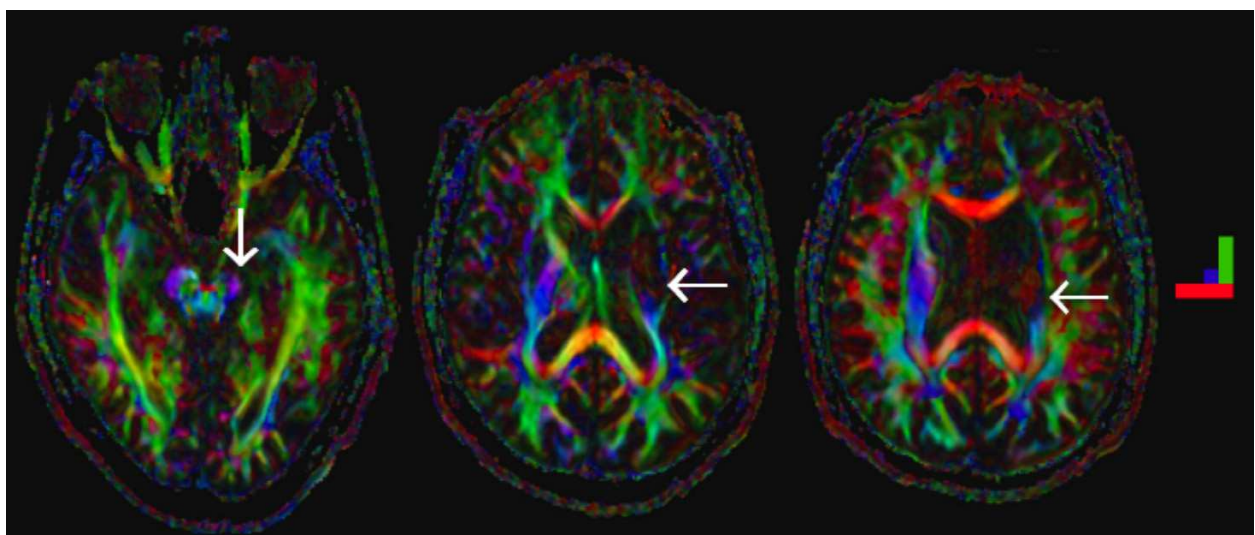

Fig. 3. DTI image of a patient with persistent hemiplegia in a striatocapsular infarct. Arrows point to severe diffusion alteration of corticospinal fibres descending in the posterior limb of the internal capsule and the cerebral pedunculus. The colour bar indicates the spatial orientation of fibres; blue: predominantly inferior – superior orientation, green: predominantly anterior – posterior orientation, red: predominantly left – right orientation.

#### 4. Assessing the impact of white matter damage on motor function using DTI

Although the concept of disconnection syndromes is well established and helps explaining functional deficits after lesions (Geschwind, 1965a; Geschwind, 1965b), the involvement of the white matter in stroke has not received much attention until recently (e.g., Catani and ffytche, 2005). White matter damage has been found to be particularly prominent in large cerebral infarcts with hemispatial neglect, apraxia and severe hemiparesis (Karnath *et al.*, 2009; Pazzaglia *et al.*, 2008; Seitz *et al.*, 2009; Stoeckel *et al.*, 2007). However, it is not merely the size of the infarct but preferentially its location that determines the functional outcome after stroke (Binkofski *et al.*, 1996; Chen *et al.*, 2000; Zhu *et al.*, 2010).

The importance of corticospinal fibres for recovery of motor function after stroke has been demonstrated with different imaging modalities as well as electrophysiological measures (Binkofski *et al.*, 1996; Fries *et al.*, 1991; Schaechter *et al.*, 2008; Stinear *et al.*, 2007). Based on animal studies, it has been suggested that so-called alternate motor fibres (aMF) can



compensate for motor impairment after severe damage to the PT (Lang and Schieber, 2004). In monkeys and cats, the cortico-reticulo-spinal and cortico-rubro-spinal tracts may mediate motor functions in case of PT lesions (Canedo, 1997), whereas these tracts have been described as functionally redundant in healthy animals (Kennedy, 1990). In more detail, it has been observed that damage to the PT and the rubro-spinal tract of monkeys yielded therapy-refractory impairment of the contralateral upper extremity, but monkeys with lesions to the PT that spared the rubro-spinal tract were able to recover considerably (Lawrence & Kuypers, 1968a; Lawrence & Kuypers, 1968b). Furthermore, changes in the synaptic organization of rubro-spinal neurons in response to PT lesions have been reported in monkeys (Belhaj-Saïf & Cheney, 2000).

The first neuroimaging study that translated these findings into motor recovery after human stroke combined structural MRI and electrophysiology to demonstrate that, despite severe degeneration of the PT, motor evoked potentials (MEP) could still be elicited from the ipsilesional motor cortex in patients who had recovered from stroke (Fries *et al.*, 1991). Similarly, patients with hemiparesis due to focal PT lesions were still able to execute individuated finger movements contralateral to the lesion, but with reduced selectivity (Lang and Schieber, 2004). These studies in humans illustrate the role of aMF after stroke similar to that observed in non-human primates.

Using diffusivity parameters and tractography, researchers can examine fibre degeneration at different stages of motor recovery after stroke (Kang *et al.*, 2000; Lindberg *et al.*, 2007; Thomalla *et al.*, 2004; Werring *et al.*, 2000). In the chronic stage, structural damage to the PT could be related to measures of functional impairment (Schaechter *et al.*, 2009; Stinear *et al.*, 2007). Besides the PT, DTI has been applied to reconstruct aMF using deterministic fibre tracking algorithms and, thereby, to explore their role for motor recovery after stroke (Lindenberg *et al.*, 2010). Consistent with previous animal and human studies mentioned above, the differential affection of PT and aMF yielded a three-tier classification system suggesting that (1) when both PT and aMF could be reconstructed, patients showed only mild impairment, (2) when damage occurred to the PT but aMF remained relatively preserved, patients were only moderately impaired, and (3) when pronounced damage to both the PT and aMF was visible, patients were most severely impaired (Figure 4). In addition, DTI-based tractography allows to topographically relate lesions to corticospinal fibres and provides insights into their somatotopic organisation (Konishi *et al.*, 2005; Kunimatsu *et al.*, 2003; Lee *et al.*, 2005; Nelles *et al.*, 2008; Newton *et al.*, 2006; Yamada *et al.*, 2004). Furthermore, the calculation of the overlap between lesion and tracts can explain some of the variance in motor outcome after stroke (Zhu *et al.*, 2010).

## 5. Predicting functional potential for motor recovery using DTI

One of the most important clinical questions after stroke is a patient's potential for recovery from stroke-induced deficits. Small cortical infarcts in the precentral gyrus typically allow for a profound recovery from hemiparesis. In contrast, infarcts of similar volume in the periventricular hemispheric white matter or the posterior limb of the internal capsule may induce a severe persistent hemiparesis (Kretschmann, 1988). Electrophysiological studies suggest that the functional integrity of ipsilesional motor circuits as well as inter-hemispheric interactions play a major role in motor recovery from hemiparesis after stroke (Perez and Cohen, 2009). Although transcranial magnetic stimulation (TMS) has been shown to strongly correlate with motor impairment in the acute and subacute phase after stroke, its

predictive value appears unclear in the chronic stage (Talelli *et al.*, 2006). However, a combination of TMS and DTI-derived parameters of corticospinal tracts proved to be useful in estimating a patient's potential for recovery when undergoing motor rehabilitation even years after the stroke (Stinear *et al.*, 2007). Similarly, DTI in the acute stroke phase helped predicting outcome at three months (Jang *et al.*, 2008).

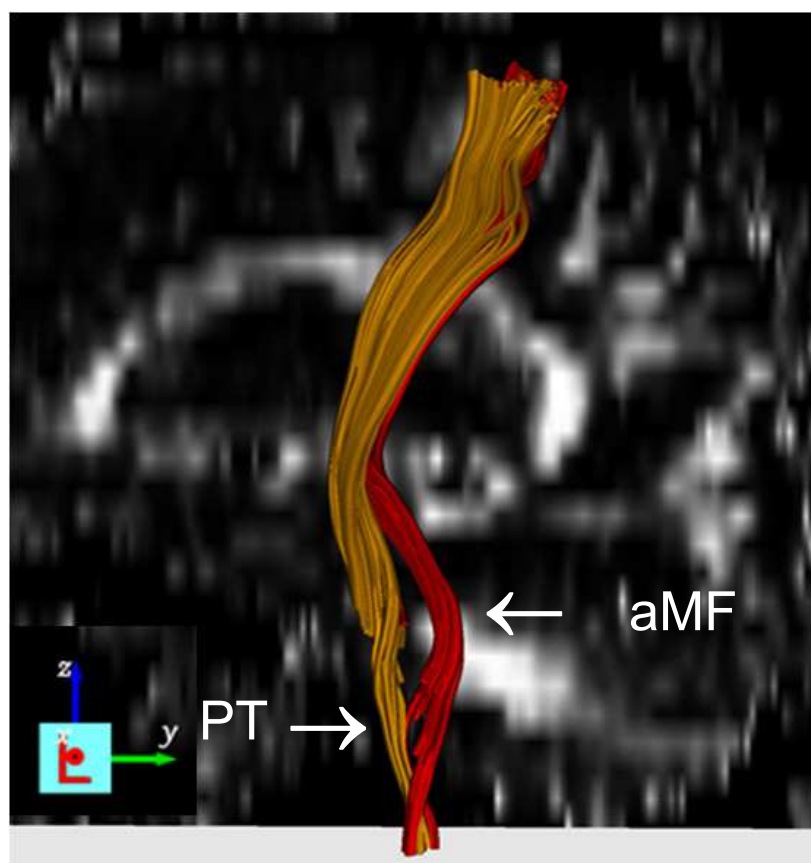

Fig. 4. The course of the pyramidal tract (PT) and alternate motor fibres (aMF) from the white matter underlying the precentral gyrus to the brainstem in a healthy subject.

In order to define predictors of therapeutic response to novel rehabilitation techniques such as non-invasive brain stimulation, it may be useful to examine transcallosal motor fibres as well. Using transcranial direct current stimulation (tDCS) or repetitive TMS, it has been demonstrated that both the up-regulation of intact portions of the ipsilesional and down-regulation of contralesional motor cortices facilitates motor recovery after stroke (Schlaug *et al.*, 2008). Together with evidence from electrophysiological investigations (Perez and Cohen, 2009) and functional MRI (Carter *et al.*, 2009; Grefkes *et al.*, 2008), there is ample evidence for the importance of inter-hemispheric interactions in functional recovery from a stroke. To complement these findings, a study in healthy subjects revealed an association of function and microstructure of transcallosal motor connections (Wahl *et al.*, 2007). In chronic stroke patients, DTI-derived measures of transcallosal motor fibres as well as ipsilesional corticospinal tracts (PT and aMF) could be used to explain the therapeutic response to rehabilitation: the more the diffusivity profiles resembled those observed in healthy subjects, the greater a patient's potential for functional recovery (Lindenberg *et al.*, 2011). Thus, diffusivity profiles of motor tracts, particularly, in combination with electrophysiological

measures can serve as predictors of a patient's potential for spontaneous recovery as well as in response to different types of neurorehabilitation techniques.

## 6. Impact of white matter damage for functional deficits beyond hemiparesis

Brain infarcts with white matter involvement lead to disconnection of areas in perilesional tissue, but also remote locations. This has been shown using positron emission tomography of cerebral blood flow and metabolism as well as with MRI (Feeney and Baron, 1986). Lesion analysis by use of statistical parametric mapping revealed that cortical infarcts result in remote changes in the ipsilesional thalamus, while striatocapsular infarcts induce changes in the contralesional cerebellum (Seitz *et al.*, 1994). Consequently, functional changes occur in regions spatially distant from the area of infarction, an event which has been termed diaschisis. In the chronic phase after stroke, scar formation and fibre degeneration have been shown to result in brain atrophy (Kraemer *et al.*, 2004). Many patients retain functional impairments which can be documented by dedicated investigations including neuropsychology, electrophysiology and DTI. A clinical example is ataxic hemiplegia resulting from infarct lesions around the internal capsule with cortico-cerebellar disconnection (Classen *et al.*, 1995). Similarly, callosal infarcts can induce a lasting decoupling of both hands (Seitz *et al.*, 2004). Infarcts in the frontal parasagittal white matter can produce a deficit of visual face processing probably due to disruption of fronto-occipitotemporal projections (Schafer *et al.*, 2007). Lesion studies in neglect have demonstrated subcortical white matter involvement in the peri-insular area and the internal capsule (Karnath *et al.*, 2004). In Gerstmann's syndrome it has been shown recently that the different parietal cortical subareas which process finger naming, colour naming, right-left orientation, and calculation can all be impaired by a single subcortical white matter lesion affecting the point of convergence of their subcortical projections (Rusconi *et al.* 2009). These data are of considerable interest given the impact of white matter abnormalities for cognitive decline and the development of dementia after stroke (Dufouil *et al.*, 2009). Taken together, many clinically well-established syndromes are likely to result from cortico-cortical and cortico-subcortical disconnections.

## 7. Fibre tract changes in white matter and cerebral plasticity

As observed in lesion experiments, intensive rehabilitation allowed animals with damage of corticospinal tracts to recover considerably (Maier *et al.*, 2008). In these animals, collateral fibres increased their innervation density and extended toward the ventral and dorsal horn in response to forced limb use. In contrast, animals that were impeded in their usage of the affected limbs remained impaired and did not show such plastic changes. This highlights the importance of examining white matter structures to determine the extent of potential recovery. In monkeys it has been found that damage of white matter adjacent to lesions in the visual cortex determined the extent of remote and transneuronal degeneration in the dorsal geniculate and retina (Cowey *et al.*, 1999). Preliminary results in humans undergoing intonation-based speech therapy for chronic aphasia suggest plastic changes in the contralesional arcuate fasciculus associated with improvement in speech production (Schlaug *et al.*, 2009). In healthy subjects, it has already been demonstrated that DTI allows for the detection of white matter changes in response to training, as indicated by an increase in FA after training (Scholz *et al.*, 2009). Taken together, homologous contralesional regions



or partially preserved perilesional areas and their associated fibre tracts seem to exhibit plastic reorganisation upon dedicated training. However, more work in experimental animals is needed to come to a better understanding which microstructural and physicochemical changes underlie the signal changes assessed with DTI in men. In the future, DTI may serve as a surrogate marker of cerebral plasticity and help evaluating a patient's response to rehabilitation.

## 8. Conclusions

White matter changes after stroke are important determinants for presentation and severity of the neurological deficits as well as for prospects of recovery or secondary cognitive decline. Notably, DTI appears to be a valuable tool for predicting the individual patient's perspective for recovery in order to tailor an optimized rehabilitation regime.

## 9. References

- Acosta-Cabronero J, Williams GB, Pengas G, Nestor PJ. Absolute diffusivities define the landscape of white matter degeneration in Alzheimer's disease. *Brain* 2009; Epub ahead of print.
- Beaulieu C. The basis of anisotropic water diffusion in the nervous system - a technical review. *NMR Biomed* 2002; 15: 435-55.
- Beaulieu C. The biological basis of diffusion anisotropy. In: Johansen-Berg H, Behrens TE, editors. *Diffusion MRI: From quantitative measurement to in vivo neuroanatomy*. London: Academic Press; 2009. p. 105-26.
- Bejot Y, Benatru I, Rouaud O, Fromont A, Besancenot JP, Moreau T, et al. Epidemiology of stroke in Europe: geographic and environmental differences. *J Neurol Sci* 2007; 262: 85-8.
- Binkofski F, Seitz RJ. Modulation of the BOLD-response in early recovery from sensorimotor stroke. *Neurology* 2004; 63: 1223-9.
- Binkofski F, Seitz RJ, Arnold S, Classen J, Benecke R, Freund HJ. Thalamic metabolism and corticospinal tract integrity determine motor recovery in stroke. *Ann Neurol* 1996; 39: 460-70.
- Butefisch CM, Kleiser R, Seitz RJ. Post-lesional cerebral reorganisation: evidence from functional neuroimaging and transcranial magnetic stimulation. *J Physiol Paris* 2006; 99: 437-54.
- Canedo A. Primary motor cortex influences on the descending and ascending systems. *Prog Neurobiol* 1997; 51: 287-335.
- Carter AR, Astafiev SV, Lang CE, Connor LT, Rengachary J, Strube MJ, et al. Resting inter-hemispheric fMRI connectivity predicts performance after stroke. *Ann Neurol* 2009; 67: 365-75.
- Catani M, ffytche DH. The rises and falls of disconnection syndromes. *Brain* 2005; 128: 2224-39.
- Chen CL, Tang FT, Chen HC, Chung CY, Wong MK. Brain lesion size and location: effects on motor recovery and functional outcome in stroke patients. *Arch Phys Med Rehabil* 2000; 81: 447-52.
- Classen J, Kunesch E, Binkofski F, Hilperath F, Schlaug G, Seitz RJ, et al. Subcortical origin of visuomotor apraxia. *Brain* 1995; 118 ( Pt 6): 1365-74.

- Cowey A, Stoerig P, Williams C. Variance in transneuronal retrograde ganglion cell degeneration in monkeys after removal of striate cortex: effects of size of the cortical lesion. *Vision Res* 1999; 39: 3642-52.
- Cramer SC. Repairing the human brain after stroke: I. Mechanisms of spontaneous recovery. *Ann Neurol* 2008; 63: 272-87.
- Dancause N, Barbay S, Frost SB, Plautz EJ, Chen D, Zoubina EV, et al. Extensive cortical rewiring after brain injury. *J Neurosci* 2005; 25: 10167-79.
- Davis SM, Donnan GA, Parsons MW, Levi C, Butcher KS, Peeters A, et al. Effects of alteplase beyond 3 h after stroke in the Echoplanar Imaging Thrombolytic Evaluation Trial (EPITHET): a placebo-controlled randomised trial. *Lancet Neurol* 2008; 7: 299-309.
- Dufouil C, Godin O, Chalmers J, Coskun O, MacMahon S, Tzourio-Mazoyer N, et al. Severe cerebral white matter hyperintensities predict severe cognitive decline in patients with cerebrovascular disease history. *Stroke* 2009; 40: 2219-21.
- Feeney DM, Baron JC. Diaschisis. *Stroke* 1986; 17: 817-30.
- Fries W, Danek A, Witt TN. Motor responses after transcranial electrical stimulation of cerebral hemispheres with a degenerated pyramidal tract. *Ann Neurol* 1991; 29: 646-50.
- Geschwind N. Disconnexion syndromes in animals and man. I. *Brain* 1965a; 88: 237-94.
- Geschwind N. Disconnexion syndromes in animals and man. II. *Brain* 1965b; 88: 585-644.
- Grefkes C, Nowak DA, Eickhoff SB, Dafotakis M, Kust J, Karbe H, et al. Cortical connectivity after subcortical stroke assessed with functional magnetic resonance imaging. *Ann Neurol* 2008; 63: 236-46.
- Hallevi H, Albright KC, Martin-Schild SB, Barreto AD, Morales MM, Bornstein N, et al. Recovery after ischemic stroke: criteria for good outcome by level of disability at day 7. *Cerebrovasc Dis* 2009; 28: 341-8.
- Jang SH, Bai D, Son SM, Lee J, Kim DS, Sakong J, et al. Motor outcome prediction using diffusion tensor tractography in pontine infarct. *Ann Neurol* 2008; 64: 460-5.
- Johansen-Berg H, Behrens TE. Just pretty pictures? What diffusion tractography can add in clinical neuroscience. *Curr Opin Neurol* 2006; 19: 379-85.
- Johansen-Berg H, Scholz J, Stagg CJ. Relevance of structural brain connectivity to learning and recovery from stroke. *Front Syst Neurosci* 2010; 4: 146.
- Jones DK. Studying connections in the living human brain with diffusion MRI. *Cortex* 2008; 44: 936-52.
- Kang DW, Chu K, Yoon BW, Song IC, Chang KH, Roh JK. Diffusion-weighted imaging in Wallerian degeneration. *J Neurol Sci* 2000; 178: 167-9.
- Karnath HO, Fruhmann Berger M, Kuker W, Rorden C. The anatomy of spatial neglect based on voxelwise statistical analysis: a study of 140 patients. *Cereb Cortex* 2004; 14: 1164-72.
- Karnath HO, Rorden C, Ticini LF. Damage to white matter fiber tracts in acute spatial neglect. *Cereb Cortex* 2009; 19: 2331-7.
- Konishi J, Yamada K, Kizu O, Ito H, Sugimura K, Yoshikawa K, et al. MR tractography for the evaluation of functional recovery from lenticulostriate infarcts. *Neurology* 2005; 64: 108-13.
- Kraemer M, Schormann T, Hagemann G, Qi B, Witte OW, Seitz RJ. Delayed shrinkage of the brain after ischemic stroke: preliminary observations with voxel-guided morphometry. *J Neuroimaging* 2004; 14: 265-72.

- Kranz PG, Eastwood JD. Does diffusion-weighted imaging represent the ischemic core? An evidence-based systematic review. *AJNR Am J Neuroradiol* 2009; 30: 1206-12.
- Kretschmann HJ. Localisation of the corticospinal fibres in the internal capsule in man. *J Anat* 1988; 160: 219-25.
- Kunimatsu A, Aoki S, Masutani Y, Abe O, Mori H, Ohtomo K. Three-dimensional white matter tractography by diffusion tensor imaging in ischaemic stroke involving the corticospinal tract. *Neuroradiology* 2003; 45: 532-5.
- Kwakkel G. Impact of intensity of practice after stroke: issues for consideration. *Disabil Rehabil* 2006; 28: 823-30.
- Lang CE, Schieber MH. Reduced muscle selectivity during individuated finger movements in humans after damage to the motor cortex or corticospinal tract. *J Neurophysiol* 2004; 91: 1722-33.
- Lee JS, Han MK, Kim SH, Kwon OK, Kim JH. Fiber tracking by diffusion tensor imaging in corticospinal tract stroke: Topographical correlation with clinical symptoms. *Neuroimage* 2005; 26: 771-6.
- Lindberg PG, Skejo PH, Rounis E, Nagy Z, Schmitz C, Wernegren H, et al. Wallerian degeneration of the corticofugal tracts in chronic stroke: a pilot study relating diffusion tensor imaging, transcranial magnetic stimulation, and hand function. *Neurorehabil Neural Repair* 2007; 21: 551-60.
- Lindenberg R, Renga V, Zhu LL, Betzler F, Alsop D, Schlaug G. Structural integrity of corticospinal motor fibers predicts motor impairment in chronic stroke. *Neurology* 2010; 74: 280-7.
- Lindenberg R, Zhu LL, Rüber T, Schlaug G. Predicting functional motor potential in chronic stroke patients using diffusion tensor imaging. *Hum Brain Mapp* 2011; epub ahead of print.
- Maier IC, Baumann K, Thallmair M, Weinmann O, Scholl J, Schwab ME. Constraint-induced movement therapy in the adult rat after unilateral corticospinal tract injury. *J Neurosci* 2008; 28: 9386-403.
- Mori S, Zhang J. Principles of diffusion tensor imaging and its applications to basic neuroscience research. *Neuron* 2006; 51: 527-39.
- Naismith RT, Xu J, Tutlam NT, Snyder A, Benzinger T, Shimony J, et al. Disability in optic neuritis correlates with diffusion tensor-derived directional diffusivities. *Neurology* 2009; 72: 589-94.
- Nelles M, Gieseke J, Flacke S, Lachenmayer L, Schild HH, Urbach H. Diffusion tensor pyramidal tractography in patients with anterior choroidal artery infarcts. *AJNR Am J Neuroradiol* 2008; 29: 488-93.
- Newton JM, Ward NS, Parker GJ, Deichmann R, Alexander DC, Friston KJ, et al. Non-invasive mapping of corticofugal fibres from multiple motor areas--relevance to stroke recovery. *Brain* 2006; 129: 1844-58.
- Nudo RJ, Wise BM, SiFuentes F, Milliken GW. Neural substrates for the effects of rehabilitative training on motor recovery after ischemic infarct. *Science* 1996; 272: 1791-4.
- Pazzaglia M, Smania N, Corato E, Aglioti SM. Neural underpinnings of gesture discrimination in patients with limb apraxia. *J Neurosci* 2008; 28: 3030-41.
- Perez MA, Cohen LG. Interhemispheric inhibition between primary motor cortices: what have we learned? *J Physiol* 2009; 587: 725-6.

- Rusconi E, Pinel P, Eger E, LeBihan D, Thirion B, Dehaene S, et al. A disconnection account of Gerstmann syndrome: functional neuroanatomy evidence. *Ann Neurol* 2009; 66: 654-62.
- Schaechter JD, Fricker ZP, Perdue KL, Helmer KG, Vangel MG, Greve DN, et al. Microstructural status of ipsilesional and contralesional corticospinal tract correlates with motor skill in chronic stroke patients. *Hum Brain Mapp* 2009; 30: 3461-74.
- Schaechter JD, Perdue KL, Wang R. Structural damage to the corticospinal tract correlates with bilateral sensorimotor cortex reorganization in stroke patients. *Neuroimage* 2008; 39: 1370-82.
- Schafer R, Popp K, Jorgens S, Lindenberg R, Franz M, Seitz RJ. Alexithymia-like disorder in right anterior cingulate infarction. *Neurocase* 2007; 13: 201-8.
- Schlaug G, Marchina S, Norton A. Evidence for plasticity in white-matter tracts of patients with chronic Broca's aphasia undergoing intense intonation-based speech therapy. *Ann N Y Acad Sci* 2009; 1169: 385-94.
- Schlaug G, Renga V, Nair D. Transcranial direct current stimulation in stroke recovery. *Arch Neurol* 2008; 65: 1571-6.
- Scholz J, Klein MC, Behrens TE, Johansen-Berg H. Training induces changes in white-matter architecture. *Nat Neurosci* 2009; 12: 1370-1.
- Seitz RJ, Donnan GA. Role of neuroimaging in promoting long-term recovery from ischemic stroke. *J Magn Reson Imaging* 2010; 32: 756-72.
- Seitz RJ, Kleiser R, Butefisch CM, Jorgens S, Neuhaus O, Hartung HP, et al. Bimanual recoupling by visual cueing in callosal disconnection. *Neurocase* 2004; 10: 316-25.
- Seitz RJ, Meisel S, Weller P, Junghans U, Wittsack HJ, Siebler M. Initial ischemic event: perfusion-weighted MR imaging and apparent diffusion coefficient for stroke evolution. *Radiology* 2005; 237: 1020-8.
- Seitz RJ, Schlaug G, Kleinschmidt A, Knorr U, Nebeling B, Wirtzwar A, et al. Remote depressions of cerebral metabolism in hemiparetic stroke: Topography and relation to motor and somatosensory functions. *Hum Brain Mapp* 1994; 1: 81-100.
- Seitz RJ, Sondermann V, Wittsack HJ, Siebler M. Lesion patterns in successful and failed thrombolysis in middle cerebral artery stroke. *Neuroradiology* 2009; 51: 865-71.
- Sidaros A, Engberg AW, Sidaros K, Liptrot MG, Herning M, Petersen P, et al. Diffusion tensor imaging during recovery from severe traumatic brain injury and relation to clinical outcome: a longitudinal study. *Brain* 2008; 131: 559-72.
- Song SK, Sun SW, Ju WK, Lin SJ, Cross AH, Neufeld AH. Diffusion tensor imaging detects and differentiates axon and myelin degeneration in mouse optic nerve after retinal ischemia. *Neuroimage* 2003; 20: 1714-22.
- Stinear CM, Barber PA, Smale PR, Coxon JP, Fleming MK, Byblow WD. Functional potential in chronic stroke patients depends on corticospinal tract integrity. *Brain* 2007; 130: 170-80.
- Stoeckel MC, Wittsack HJ, Meisel S, Seitz RJ. Pattern of cortex and white matter involvement in severe middle cerebral artery ischemia. *J Neuroimaging* 2007; 17: 131-40.
- Sun SW, Liang HF, Cross AH, Song SK. Evolving Wallerian degeneration after transient retinal ischemia in mice characterized by diffusion tensor imaging. *Neuroimage* 2008; 40: 1-10.



- Talelli P, Greenwood RJ, Rothwell JC. Arm function after stroke: neurophysiological correlates and recovery mechanisms assessed by transcranial magnetic stimulation. *Clin Neurophysiol* 2006; 117: 1641-59.
- Thomalla G, Glauche V, Koch MA, Beaulieu C, Weiller C, Rother J. Diffusion tensor imaging detects early Wallerian degeneration of the pyramidal tract after ischemic stroke. *Neuroimage* 2004; 22: 1767-74.
- Wahl M, Lauterbach-Soon B, Hattingen E, Jung P, Singer O, Volz S, et al. Human motor corpus callosum: topography, somatotopy, and link between microstructure and function. *J Neurosci* 2007; 27: 12132-8.
- Wahlgren N, Ahmed N, Eriksson N, Aichner F, Bluhmki E, Davalos A, et al. Multivariable analysis of outcome predictors and adjustment of main outcome results to baseline data profile in randomized controlled trials: Safe Implementation of Thrombolysis in Stroke-MONitoring Study (SITS-MOST). *Stroke* 2008; 39: 3316-22.
- Wakana S, Jiang H, Nagae-Poetscher LM, van Zijl PCM, Mori S. Fiber Tract-based Atlas of Human White Matter Anatomy. *Radiology* 2004; 230: 77-87.
- Wenzelburger R, Kopper F, Frenzel A, Stolze H, Klebe S, Brossmann A, et al. Hand coordination following capsular stroke. *Brain* 2005; 128: 64-74.
- Werring DJ, Toosy AT, Clark CA, Parker GJ, Barker GJ, Miller DH, et al. Diffusion tensor imaging can detect and quantify corticospinal tract degeneration after stroke. *J Neurol Neurosurg Psychiatry* 2000; 69: 269-72.
- Wheeler-Kingshott CA, Cercignani M. About "axial" and "radial" diffusivities. *Magn Reson Med* 2009; 61: 1255-60.
- Yamada K, Ito H, Nakamura H, Kizu O, Akada W, Kubota T, et al. Stroke patients' evolving symptoms assessed by tractography. *J Magn Reson Imaging* 2004; 20: 923-9.
- Zhu LL, Lindenberg R, Alexander MP, Schlaug G. Lesion load of the corticospinal tract predicts motor impairment in chronic stroke. *Stroke* 2010; 41: 910-5.

IntechOpen



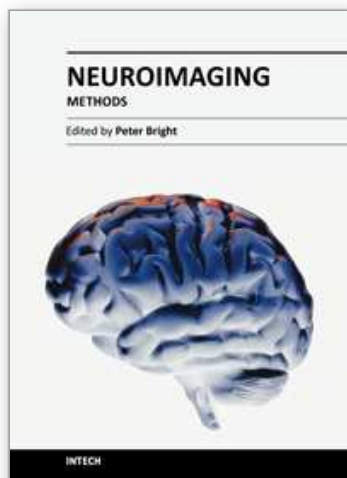

## **Neuroimaging - Methods**

Edited by Prof. Peter Bright

ISBN 978-953-51-0097-3

Hard cover, 358 pages

**Publisher** InTech

**Published online** 17, February, 2012

**Published in print edition** February, 2012

Neuroimaging methodologies continue to develop at a remarkable rate, providing ever more sophisticated techniques for investigating brain structure and function. The scope of this book is not to provide a comprehensive overview of methods and applications but to provide a 'snapshot' of current approaches using well established and newly emerging techniques. Taken together, these chapters provide a broad sense of how the limits of what is achievable with neuroimaging methods are being stretched.

### **How to reference**

In order to correctly reference this scholarly work, feel free to copy and paste the following:

Robert Lindenberg and Rüdiger J. Seitz (2012). Impact of White Matter Damage After Stroke, Neuroimaging - Methods, Prof. Peter Bright (Ed.), ISBN: 978-953-51-0097-3, InTech, Available from:  
<http://www.intechopen.com/books/neuroimaging-methods/impact-of-white-matter-damage-after-stroke>

**INTech**  
open science | open minds

### **InTech Europe**

University Campus STeP Ri  
Slavka Krautzeka 83/A  
51000 Rijeka, Croatia  
Phone: +385 (51) 770 447  
Fax: +385 (51) 686 166  
[www.intechopen.com](http://www.intechopen.com)

### **InTech China**

Unit 405, Office Block, Hotel Equatorial Shanghai  
No.65, Yan An Road (West), Shanghai, 200040, China  
中国上海市延安西路65号上海国际贵都大饭店办公楼405单元  
Phone: +86-21-62489820  
Fax: +86-21-62489821

© 2012 The Author(s). Licensee IntechOpen. This is an open access article distributed under the terms of the [Creative Commons Attribution 3.0 License](https://creativecommons.org/licenses/by/3.0/), which permits unrestricted use, distribution, and reproduction in any medium, provided the original work is properly cited.

IntechOpen

IntechOpen