

We are IntechOpen, the world's leading publisher of Open Access books Built by scientists, for scientists

6,900

Open access books available

185,000

International authors and editors

200M

Downloads

Our authors are among the

154

Countries delivered to

TOP 1%

most cited scientists

12.2%

Contributors from top 500 universities



WEB OF SCIENCE™

Selection of our books indexed in the Book Citation Index
in Web of Science™ Core Collection (BKCI)

Interested in publishing with us?
Contact book.department@intechopen.com

Numbers displayed above are based on latest data collected.
For more information visit www.intechopen.com



Microemboli Monitoring in Ischemic Stroke

Titto Idicula and Lars Thomassen
*University of Bergen,
 Norway*

1. Introduction

Circulating microemboli in the arterial system were detected using ultrasound as early as 1969 (Spencer, Lawrence et al. 1969) (Fig 1). Microemboli to brain can be detected with high sensitivity using transcranial Doppler by insonating the middle cerebral arteries.

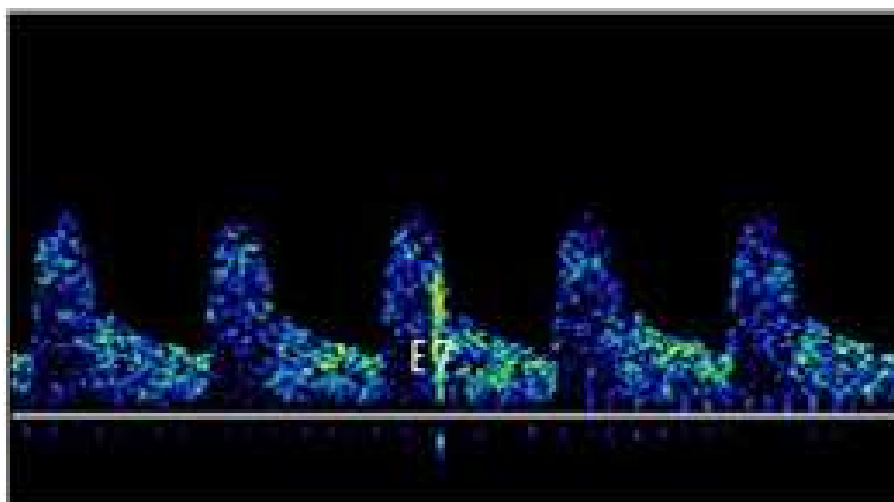

Fig. 1. Microemboli from middle cerebral artery detected by TCD.

The detection is made possible because of the acoustic impedance between microemboli and blood, which increases the ultrasound intensity. Microemboli are transient ($<100\text{ms}$), high intensity ($> 3\text{dB}$) and unidirectional signal which are accompanied by a characteristic click or chirp sound (Ringelstein, Droste et al. 1998). The origin of microemboli are usually from an atheromatous plaque in the carotid artery or the aorta, from the heart chambers in patients with atrial fibrillation, or from prosthetic heart valves.

2. Characteristics of microemboli

The detected signals are either of gaseous or solid embolic material (Russell, Madden et al. 1991). Solid microemboli consist of platelet aggregates, thrombus or whole blood (Markus and Brown 1993). Platelet aggregates are usually ruptured off an atheromatous plaque because of the shear stress on vessel wall (Kessler 1992). Postmortem studies have shown

that solid microemboli contain lipids in addition to small birefringent particles (Brown, Moody et al. 1996). The gaseous microemboli usually originates from a prosthetic heart valve. It is created by mechanically induced cavitations. A reliable differentiation between gaseous and solid microemboli is not possible with single frequency probe that are being currently used in most centers (Dittrich, Ritter et al. 2002). Newly available dual frequency probes can reliably differentiate between solid and gaseous microemboli. However, such differentiation is not of much significance in most patient subgroups.

3. Impact of microemboli on brain

Solid microemboli are much bigger than gaseous microemboli, having an approximate diameter of 100 μm and 4 μm respectively. The larger size of solid microemboli compared to capillaries (diameter 7-10 μm) can cause blockade of microcirculation. Solid microemboli, which predominantly arises from atheromatous plaque, can cause injury to the brain, which may manifest as cognitive impairment. Histological studies have shown that such microemboli leads to loss of enzymatic activities of endothelial cells leading to degeneration of capillaries (Brown, Moody et al. 1996). These microemboli usually disappear from brain within two weeks, but can persist there for up to 6 months. In contrast gaseous microemboli, predominantly seen in patients with prosthetic valve, have no deleterious effect on brain (Kaps, Hansen et al. 1997).

4. Prevalence

Prevalence of microemboli varies in different patient sub-groups. An estimated prevalence of 1-5% is estimated in the general population based on small control groups from different studies (Daffertshofer, Ries et al. 1996) (Georgiadis, Lindner et al. 1997). The prevalence is higher in high-risk patients who are vulnerable to thromboembolic events.

4.1 Prevalence in acute ischemic stroke

A large proportion of ischemic stroke is of embolic etiology. Therefore, assessing the prevalence of microemboli following ischemic stroke is of great interest. Very few studies have assessed the prevalence of microemboli in the acute phase of stroke because of the technical difficulties. The available studies in the acute phase of stroke (<24 hours) have shown the prevalence of microemboli to be between 19-49% (Sliwka, Lingnau et al. 1997; Delcker, Schnell et al. 2000; Iguchi, Kimura et al. 2008; Idicula, Naess et al. 2010). However monitoring beyond the first 24 hours after stroke shows a lower prevalence ranging from 6 to 32% (Tong and Albers 1995; Del Sette, Angeli et al. 1997; Koennecke, Mast et al. 1998; Valton, Larrue et al. 1998; Kaposzta, Young et al. 1999; Lund, Rygh et al. 2000; Serena, Segura et al. 2000; Gucuyener, Uzuner et al. 2001; Poppert, Sadikovic et al. 2006). The prevalence of microemboli in the largest of those studies (n=653) was less than 6% (Poppert, Sadikovic et al. 2006). It seems like there is an inverse relationship between timing of monitoring and the prevalence of microemboli following acute ischemic stroke. Table 1 shows the prevalence of microemboli following ischemic stroke in various studies.

Author	Monitoring	n	Prevalence(%)
Iguchi	< 24 hrs	125	49
Delcker	< 24 hrs	61	43
Sliwka	< 24 hrs	100	19
Idicula	< 24 hrs	40	25
Del Sette	> 24 hrs	75	12
Gucuyener	> 24 hrs	359	32
Koennecke	> 24 hrs	145	24
Lund	> 24 hrs	83	27
Poppert	> 24 hrs	653	6
Serena	> 24 hrs	182	9
Tong	> 24 hrs	38	11
Valton	> 24 hrs	73	21

Table 1. The prevalence of microemboli in various studies performed before and after 24 hours of stroke onset in various studies.

4.2 Prevalence in atherosclerotic carotid artery disease

The prevalence of microemboli is high in patients with large artery disease as in carotid artery stenosis. Table 2 shows a review of all studies in which prevalence of microemboli was assessed in symptomatic and asymptomatic carotid stenosis (Babikian, Hyde et al. 1994; Siebler, Kleinschmidt et al. 1994; Markus and Harrison 1995; Daffertshofer, Ries et al. 1996; Georgiadis, Lindner et al. 1997; Markus and MacKinnon 2005; Spence, Tamayo et al. 2005; Zuromskis, Wetterholm et al. 2008).

Author	n	Symptomatic(%)	Asymptomatic(%)
Zuromskis	197	32	4.5
Georgiadis	500	52	7
Siebler	89	82	
Babikian	75	28	
Daffertshofer	280	9	
Markus	38	34	3.5
Markus	230	48	
Spence	319		10

Table 2. Shows the prevalence of microemboli in symptomatic and asymptomatic carotid artery disease.

While the prevalence of microemboli in patients with carotid stenosis ranged from 20-90%, most of the studies showed a prevalence of more than 30% in symptomatic carotid stenosis (Markus and Harrison 1995). The large variation in the prevalence of microemboli in different studies may be attributed to differences in the timing of study, use of antiplatelet agents at the time of monitoring and the sample population itself. However the studies, which compared prevalence of microemboli in symptomatic and asymptomatic side, clearly shows a higher prevalence in the symptomatic side. A recent pooled analysis of microemboli in patients with symptomatic and asymptomatic carotid stenosis showed a prevalence of 42% and 8% respectively (Ritter, Dittrich et al. 2008).

4.3 Prevalence in intracranial stenosis

The prevalence microemboli in intracranial stenosis is less well studied compared to carotid stenosis. A review of those studies is given in table 3.

Author	n	Symptomatic	Asymptomatic
Wong	60	15	0
Nabavi	14	14	7
Gao	114	22	
Wong	30	33	
Droste	33	15	
Segura	29	36	

Table 3. Shows the prevalence of microemboli in the symptomatic and asymptomatic intracranial stenosis in various studies.

The available data shows that the prevalence of microemboli in intracranial stenosis to be between 7-33% (Nabavi, Georgiadis et al. 1996; Segura, Serena et al. 2001; Wong, Gao et al. 2001; Droste, Junker et al. 2002; Wong, Gao et al. 2002; Gao, Wong et al. 2004). The prevalence of microemboli in the largest of those studies (n=114) was 22%. The prevalence of microemboli in asymptomatic stenosis were between 0-7% (Nabavi, Georgiadis et al. 1996; Wong, Gao et al. 2001). A pooled analysis of patients with intracranial stenosis shows the prevalence of microemboli in the symptomatic and asymptomatic side to be 25% and 0% respectively (Ritter, Dittrich et al. 2008). Overall, the prevalence of microemboli in intracranial stenosis is lower compared to carotid artery stenosis. Lower prevalence of microemboli in intracranial stenosis may be because of the technical difficulty in performing microemboli monitoring in the presence of intracranial stenosis as well as the difference in plaque morphology.

4.4 Prevalence in various cardiac diseases

Microemboli from the heart originate either from the heart chambers itself or from prosthetic heart valves. Parallel to the known risk factors for cardioembolic stroke, microemboli are often observed in atrial fibrillation, prosthetic heart valves, patent foramen ovale, acute myocardial infarction and left ventricular dysfunction. The highest prevalence of microemboli is seen in patients with prosthetic heart valves, about 60% with mechanical prosthetic heart valves and about 10% with biological prosthetic heart valves (Eicke, Barth et al. 1996). In patients with atrial fibrillation, the prevalence of microemboli seems to be higher in symptomatic atrial fibrillation (29%) as opposed to asymptomatic atrial fibrillation (10%) (Kumral, Balkir et al. 2001). Similarly, there is a higher prevalence of microemboli in valvular atrial fibrillation as opposed to non-valvular atrial fibrillation corresponding to a higher risk for thromboembolic events (Kumral, Balkir et al. 2001). Except for mechanical prosthetic heart valves, the overall prevalence of microemboli in various heart conditions seems to be lesser than in carotid artery disease.

5. Application of microemboli monitoring

5.1 Application of microemboli monitoring in acute stroke

It is optimal to perform microemboli monitoring closer to the onset of symptoms because of the inverse relationship between timing of monitoring and the prevalence of microemboli

(Forteza, Babikian et al. 1996). The technical difficulty and the need for manpower make it difficult to perform monitoring within the first 24 hours after stroke onset. However, it may still be adequate to perform monitoring after the first 24 hours. Identification of microemboli will help us understand the etiology, predict outcome and assess the effectiveness of secondary prophylaxis.

5.1.1 Assessing the etiology of stroke

TOAST is one of the commonly used classifications to define stroke etiology. However, this classification fails to clearly define etiology in more than one third of the patients (Kolominsky-Rabas, Weber et al. 2001). More tools are needed to determine stroke etiology reliably. Microemboli are generally found in patients with embolic etiologies, both of arterial and of cardiac origin. A review of studies conducted in ischemic stroke patients shows that microemboli are mostly present when an embolic source is present (Del Sette, Angeli et al. 1997; Sliwka, Lingnau et al. 1997; Koennecke, Mast et al. 1998; Kaposzta, Young et al. 1999; Lund, Rygh et al. 2000; Serena, Segura et al. 2000; Poppert, Sadikovic et al. 2006; Iguchi, Kimura et al. 2008; Idicula, Naess et al. 2010). Some studies have, however, shown the presence of microemboli in lacunar stroke, even though less frequent than in other etiologies (Koennecke, Mast et al. 1998; Lund, Rygh et al. 2000; Iguchi, Kimura et al. 2008). Microemboli were absent in all lacunar stroke patients in most other studies including the largest of them (Poppert, Sadikovic et al. 2006). Even though the specificity of microemboli in determining an embolic etiology is not fully known, the presence of microemboli strongly suggests the possibility of an embolic source. Further differentiation between large-artery and cardioembolic stroke can also be made based on characteristics of microemboli. Bilateral microemboli may suggest microemboli from heart or arch of aorta (Kaposzta, Young et al. 1999), whereas unilateral microemboli suggest carotid artery stenosis or intracranial artery stenosis. This can especially be relevant when two potential embolic sources are simultaneously present as in carotid stenosis along with atrial fibrillation. Specificity of bilateral microemboli in determining cardiac source of embolism can further be improved by recording both the proximal carotid arteries and both middle cerebral arteries simultaneously.

5.1.2 Predicting outcome after stroke

The value of microemboli in predicting outcome and future vascular events following an ischemic stroke is known only to a limited extent due to the lack of sufficient studies. A review of all studies involving 602 patients reveals an interesting finding. All except one study showed that microemboli is an independent predictor of future vascular events with an odds ratio of 4 or above (Valton, Larrue et al. 1998; Censori, Partziguian et al. 2000; Gao, Wong et al. 2004; Markus and MacKinnon 2005; Iguchi, Kimura et al. 2008; Idicula, Naess et al. 2010). It infers that microemboli monitoring may be of value in predicting recurrence following acute ischemic stroke.

The functional outcome or disability after stroke is, however, less well predicted by the presence or absence of microemboli. Two studies in which data on functional outcome was available failed to observe any association between microemboli and functional outcome (Delcker, Schnell et al. 2000; Idicula, Naess et al. 2010). One of the studies showed a trend towards higher mortality among patients with microemboli, but the association was not significant after adjusting for confounding factors (Idicula, Naess et al. 2010). Thus, there is a paucity of evidence to suggest that microemboli predict poor functional outcome after ischemic stroke.

5.1.3 Assessing efficacy of secondary prophylaxis

Many platelet inhibitors are approved for secondary prophylaxis after ischemic stroke. It is difficult to predict which of the approved agents would be a better alternative in an individual patient. Microembolic mostly consist of platelet aggregates. Therefore, their measurement may be used as a surrogate marker for evaluating anti-platelet effect (Wong 2005). Glycoprotein IIb/IIIa receptor antagonist such as tirofiban infusion has shown to reduce the rate of microemboli and the effect was reversible with the cessation of infusion (Junghans and Siebler 2003). Administration of intravenous and oral acetylsalicylic acid (ASA) has shown to reduce the frequency of microemboli rapidly (Goertler, Baeumer et al. 1999; Goertler, Blaser et al. 2001). Several small studies have shown that dual antiplatelet therapy might lead to rapid decline in microembolic frequency (Esagunde, Wong et al. 2006). The studies were not double blinded randomized studies. However, they showed that the frequency of microemboli was significantly reduced after administering antiplatelet agents. It indicates the potential of measuring microemboli as a surrogate marker of anti-platelet effect. This is particularly important in patients with recent symptomatic carotid stenosis.

In CARESS trial, a randomized double-blind study, patients with symptomatic carotid stenosis were randomized to either aspirin alone or aspirin and clopidogrel. Patients who received dual anti-platelet therapy with aspirin and clopidogrel had significantly lower microemboli compared to patients who received aspirin alone (Markus, Droste et al. 2005). Subsequently, fewer recurrent ischemic events were observed in patients who received dual antiplatelet therapy (Mackinnon, Aaslid et al. 2005). Dual antiplatelet therapy with aspirin and clopidogrel may be an optimal choice at least in a subgroup of high-risk stroke patients who can be identified with the help of microemboli monitoring. However, the long-term outcome or the optimal duration of dual antiplatelet therapy is not known yet. On the contrary, the effect of anticoagulation on microemboli is highly uncertain. Except for some anecdotal reports, there is no evidence that anticoagulation would abort microemboli (Poppert, Sadikovic et al. 2006).

5.2 Application of microemboli monitoring in carotid artery and intracranial artery stenosis

Microemboli from an unstable carotid plaque often represent inflammation within the plaque (Jander, Sitzler et al. 1998). Studies with FDG-PET in patients with carotid plaque have shown that patients with microemboli are more likely to have inflammation within the plaque (Moustafa, Izquierdo-Garcia et al. 2010). Plaque specimens in patients undergoing endarterectomy have shown that presence of microemboli is strongly associated with plaque fissuring and luminal thrombosis (Sitzler, Siebler et al. 1995). In patients with symptomatic carotid stenosis, microemboli is an indicator of plaque instability (Siebler, Kleinschmidt et al. 1994). Carotid endarterectomy results in drastic reduction or disappearance of microemboli (Orlandi, Parenti et al. 1997). Similarly, patients with asymptomatic carotid stenosis microemboli have proven to be a known marker of future vascular events as shown in several studies (Siebler, Nachtmann et al. 1995; Molloy and Markus 1999). Thus, the presence of microemboli might help choose the right therapeutic option including endarterectomy especially in patients with asymptomatic stenosis. Microemboli monitoring is also important in patients with intracranial artery disease as well. Even though there are technical difficulties in performing microemboli monitoring in the presence of intracranial stenosis, the presence of microemboli provides valuable information to choose appropriate

management. The frequency of microemboli in the presence of intracranial artery stenosis has shown to be associated with the number of infarcts on imaging (Wong, Gao et al. 2002). In patients with frequent microemboli, dual antiplatelet agents has shown to reduce the frequency of microemboli from intracranial stenosis as in carotid artery stenosis (Sebastian, Derksen et al. 2011), arguing in favour of using it in those patients.

5.3 Application of microemboli monitoring in heart diseases

The clinical and prognostic significance of microemboli in patients with atrial fibrillation and prosthetic valves is unclear. Only few studies have shown that anticoagulation may reduce microembolic frequency in patients with atrial fibrillation (Tinkler, Cullinane et al. 2002). It is difficult to choose between anticoagulation versus anti-platelet agents based on the presence or absence of microemboli. However, the presence of microemboli may prompt the use either anticoagulation or anti-platelet agents in patients with atrial fibrillation regardless of any thromboembolic events.

5.4 Application of microemboli monitoring in special situations

5.4.1 Arterial dissection

As in embolic stroke, microemboli are often seen in patients with dissection. More microemboli are present in patients who present with stroke symptoms as opposed to local symptoms (Ritter, Dittrich et al. 2008). Presence of microemboli seems to be a predictor of stroke recurrence (Molina, Alvarez-Sabin et al. 2000). Microemboli are seen both in dissection of carotid and vertebral arteries, and possibly predict thromboembolic events (Droste, Junker et al. 2001). Presence of microemboli may be a determining factor in choosing the right medication, favoring anticoagulation over antiplatelet agents (Engelter, Brandt et al. 2007).

5.4.2 Monitoring during and after carotid endarterectomy

Presence of microemboli during carotid endarterectomy is an indicator of new ischemic events (Ackerstaff, Moons et al. 2000) (Ackerstaff, Jansen et al. 1995). Presence of microemboli should alert the physician to change the surgical technique. Ongoing microemboli after endarterectomy indicates other sources of emboli, which prompt reassessment of the operated carotid as well as searching for other sources.

6. Uncertainties and future directives

Microembolic signals have been identified in a number of clinical neurovascular settings with a variety of embolic sources, but predominantly in patients with large vessel atherosclerosis. In these patients microembolic signals may be an independent predictor of future stroke or TIA, but the association between microembolic signals and long-term clinical outcome has not always been found (Lund, Rygh et al. 2000; Abbott, Chambers et al. 2005). Research has mainly focused on quantity, i.e. presence or frequency of microemboli, but less on quality, i.e. size or constituents of microemboli due to technical limitations. After years of studies, the relevance of microemboli in the individual patient with acute stroke remains elusive and uncertainty prevails. There may be several reasons for this, of which the timing of assessment may be of great relevance. Studies have been performed within 24 hours, 48 hours, 72 hours, or even 7 days. The implications of microemboli in the early hours after stroke may be different from those at later stages. The number of microemboli seems to

be inversely associated with the time from stroke onset. Early microemboli may reflect an ongoing acute vascular process, which might be satisfactorily controlled with adequate antithrombotic and statin treatment. Late microemboli persisting in spite of adequate treatment may reflect a true malignant vascular process with a high risk of future stroke. And in between, there is a transition time zone with microemboli of possibly varying long-term clinical relevance. Embolization is, however, not a continuous or a random process. Embolization occurs with temporal clustering and may occur outside the microemboli monitoring time window. Strength of TCD monitoring is its time resolution. It is conceivable that repeated microemboli monitoring over time will yield more information than what a short glimpse at one single time-point does. The temporal variability of embolization underlines the need for repeated long-lasting microemboli monitoring to improve estimation of true embolic load and pattern of embolization (Mackinnon, Aaslid et al. 2005).

The size of an embolus is of obvious relevance. Although embolic signals become more intense with increasing thrombus size, there is currently no method for estimating size (Martin, Chung et al. 2009). Low-intensity signals are routinely rejected in standard monitoring set-up, but there may be many real microemboli among these low-intensity microemboli signals, and the presence of low-intensity microemboli signals significantly increases the chance of finding high-intensity microemboli signals (Telman, Sprecher et al. 2011). Therefore, low-intensity microemboli signals need increased attention as a possible marker of clinically significant embolization. Quality of microemboli may be further analyzed using transcranial power M-mode Doppler and an energy signature. This approach may define a subgroup of patients with malignant microemboli, who have larger baseline infarcts, and worse clinical outcome (Choi, Saqqur et al. 2010). In general, careful assessment of diffusion-weighted MRI may give indirect evidence of the size of microemboli (Droste, Knapp et al. 2007).

Microemboli are markers of disease activity, not the disease itself. Microemboli have been associated with carotid plaque inflammation (Moustafa, Izquierdo-Garcia et al. 2010), coagulopathies (Seok, Kim et al. 2010) and platelet activation markers (Ritter, Jurk et al. 2009). Adding information on basic disease mechanisms may improve our understanding of the complex pathophysiology of acute embolic stroke as defined by MES monitoring.

7. Conclusion

The assessment of microemboli in acute stroke needs to move from quantity to quality, taking into account the natural variability in embolization rates and the temporal clustering of embolization. There is need to establish optimal monitoring protocols with extensive time windows. The emboli as such need to be understood within the complex framework of acute stroke, including vessel wall or cardiac pathology, inflammation and coagulation, as well as end-organ damage. Multimodal approach, including transcranial microemboli monitoring, is a prerequisite for future advances in embolic stroke.

8. References

- Abbott, A. L., B. R. Chambers, et al. (2005). "Embolic signals and prediction of ipsilateral stroke or transient ischemic attack in asymptomatic carotid stenosis: a multicenter prospective cohort study." *Stroke* 36(6): 1128-33.

- Ackerstaff, R. G., C. Jansen, et al. (1995). "The significance of microemboli detection by means of transcranial Doppler ultrasonography monitoring in carotid endarterectomy." *J Vasc Surg* 21(6): 963-9.
- Ackerstaff, R. G., K. G. Moons, et al. (2000). "Association of intraoperative transcranial doppler monitoring variables with stroke from carotid endarterectomy." *Stroke* 31(8): 1817-23.
- Babikian, V. L., C. Hyde, et al. (1994). "Clinical correlates of high-intensity transient signals detected on transcranial Doppler sonography in patients with cerebrovascular disease." *Stroke* 25(8): 1570-3.
- Brown, W. R., D. M. Moody, et al. (1996). "Histologic Studies of Brain Microemboli in Humans and Dogs After Cardiopulmonary Bypass." *Echocardiography* 13(5): 559-566.
- Censori, B., T. Partziguian, et al. (2000). "Doppler microembolic signals predict ischemic recurrences in symptomatic carotid stenosis." *Acta Neurol Scand* 101(5): 327-31.
- Choi, Y., M. Saqqur, et al. (2010). "Relative energy index of microembolic signal can predict malignant microemboli." *Stroke* 41(4): 700-6.
- Daffertshofer, M., S. Ries, et al. (1996). "High-intensity transient signals in patients with cerebral ischemia." *Stroke* 27(10): 1844-9.
- Del Sette, M., S. Angeli, et al. (1997). "Microembolic signals with serial transcranial Doppler monitoring in acute focal ischemic deficit. A local phenomenon?" *Stroke* 28(7): 1311-3.
- Delcker, A., A. Schnell, et al. (2000). "Microembolic signals and clinical outcome in patients with acute stroke--a prospective study." *Eur Arch Psychiatry Clin Neurosci* 250(1): 1-5.
- Dittrich, R., M. A. Ritter, et al. (2002). "Microembolus detection by transcranial doppler sonography." *Eur J Ultrasound* 16(1-2): 21-30.
- Droste, D. W., K. Junker, et al. (2002). "Circulating microemboli in 33 patients with intracranial arterial stenosis." *Cerebrovasc Dis* 13(1): 26-30.
- Droste, D. W., K. Junker, et al. (2001). "Clinically silent circulating microemboli in 20 patients with carotid or vertebral artery dissection." *Cerebrovasc Dis* 12(3): 181-5.
- Droste, D. W., J. Knapp, et al. (2007). "Diffusion weighted MRI imaging and MES detection in the assessment of stroke origin." *Neurol Res* 29(5): 480-4.
- Eicke, B. M., V. Barth, et al. (1996). "Cardiac microembolism: prevalence and clinical outcome." *J Neurol Sci* 136(1-2): 143-7.
- Engelter, S. T., T. Brandt, et al. (2007). "Antiplatelets versus anticoagulation in cervical artery dissection." *Stroke* 38(9): 2605-11.
- Esagunde, R. U., K. S. Wong, et al. (2006). "Efficacy of dual antiplatelet therapy in cerebrovascular disease as demonstrated by a decline in microembolic signals. A report of eight cases." *Cerebrovasc Dis* 21(4): 242-6.
- Forteza, A. M., V. L. Babikian, et al. (1996). "Effect of time and cerebrovascular symptoms of the prevalence of microembolic signals in patients with cervical carotid stenosis." *Stroke* 27(4): 687-90.
- Gao, S., K. S. Wong, et al. (2004). "Microembolic signal predicts recurrent cerebral ischemic events in acute stroke patients with middle cerebral artery stenosis." *Stroke* 35(12): 2832-6.

- Georgiadis, D., A. Lindner, et al. (1997). "Intracranial microembolic signals in 500 patients with potential cardiac or carotid embolic source and in normal controls." *Stroke* 28(6): 1203-7.
- Goertler, M., M. Baeumer, et al. (1999). "Rapid decline of cerebral microemboli of arterial origin after intravenous acetylsalicylic acid." *Stroke* 30(1): 66-9.
- Goertler, M., T. Blaser, et al. (2001). "Acetylsalicylic acid and microembolic events detected by transcranial Doppler in symptomatic arterial stenoses." *Cerebrovasc Dis* 11(4): 324-9.
- Gucuyener, D., N. Uzuner, et al. (2001). "Micro embolic signals in patients with cerebral ischaemic events." *Neurol India* 49(3): 225-30.
- Idicula, T. T., H. Naess, et al. (2010). "Microemboli-monitoring during the acute phase of ischemic stroke: is it worth the time?" *BMC Neurol* 10: 79.
- Iguchi, Y., K. Kimura, et al. (2008). "Microembolic signals at 48 hours after stroke onset contribute to new ischaemia within a week." *J Neurol Neurosurg Psychiatry* 79(3): 253-9.
- Jander, S., M. Sitzler, et al. (1998). "Inflammation in high-grade carotid stenosis: a possible role for macrophages and T cells in plaque destabilization." *Stroke* 29(8): 1625-30.
- Junghans, U. and M. Siebler (2003). "Cerebral microembolism is blocked by tirofiban, a selective nonpeptide platelet glycoprotein IIb/IIIa receptor antagonist." *Circulation* 107(21): 2717-21.
- Kapozsata, Z., E. Young, et al. (1999). "Clinical application of asymptomatic embolic signal detection in acute stroke: a prospective study." *Stroke* 30(9): 1814-8.
- Kaps, M., J. Hansen, et al. (1997). "Clinically silent microemboli in patients with artificial prosthetic aortic valves are predominantly gaseous and not solid." *Stroke* 28(2): 322-5.
- Kessler, C. M. (1992). "Intracerebral platelet accumulation as evidence for embolization of carotid origin." *Clin Nucl Med* 17(9): 728-9.
- Koennecke, H. C., H. Mast, et al. (1998). "Frequency and determinants of microembolic signals on transcranial Doppler in unselected patients with acute carotid territory ischemia. A prospective study." *Cerebrovasc Dis* 8(2): 107-12.
- Kolominsky-Rabas, P. L., M. Weber, et al. (2001). "Epidemiology of ischemic stroke subtypes according to TOAST criteria: incidence, recurrence, and long-term survival in ischemic stroke subtypes: a population-based study." *Stroke* 32(12): 2735-40.
- Kumral, E., K. Balkir, et al. (2001). "Microembolic signal detection in patients with symptomatic and asymptomatic lone atrial fibrillation." *Cerebrovasc Dis* 12(3): 192-6.
- Lund, C., J. Rygh, et al. (2000). "Cerebral microembolus detection in an unselected acute ischemic stroke population." *Cerebrovasc Dis* 10(5): 403-8.
- Mackinnon, A. D., R. Aaslid, et al. (2005). "Ambulatory transcranial Doppler cerebral embolic signal detection in symptomatic and asymptomatic carotid stenosis." *Stroke* 36(8): 1726-30.
- Markus, H. S. and M. M. Brown (1993). "Differentiation between different pathological cerebral embolic materials using transcranial Doppler in an in vitro model." *Stroke* 24(1): 1-5.
- Markus, H. S., D. W. Droste, et al. (2005). "Dual antiplatelet therapy with clopidogrel and aspirin in symptomatic carotid stenosis evaluated using doppler embolic signal

- detection: the Clopidogrel and Aspirin for Reduction of Emboli in Symptomatic Carotid Stenosis (CARESS) trial." *Circulation* 111(17): 2233-40.
- Markus, H. S. and M. J. Harrison (1995). "Microembolic signal detection using ultrasound." *Stroke* 26(9): 1517-9.
- Markus, H. S. and A. MacKinnon (2005). "Asymptomatic embolization detected by Doppler ultrasound predicts stroke risk in symptomatic carotid artery stenosis." *Stroke* 36(5): 971-5.
- Martin, M. J., E. M. Chung, et al. (2009). "Thrombus size and Doppler embolic signal intensity." *Cerebrovasc Dis* 28(4): 397-405.
- Molina, C. A., J. Alvarez-Sabin, et al. (2000). "Cerebral microembolism in acute spontaneous internal carotid artery dissection." *Neurology* 55(11): 1738-40.
- Molloy, J. and H. S. Markus (1999). "Asymptomatic embolization predicts stroke and TIA risk in patients with carotid artery stenosis." *Stroke* 30(7): 1440-3.
- Moustafa, R. R., D. Izquierdo-Garcia, et al. (2010). "Carotid plaque inflammation is associated with cerebral microembolism in patients with recent transient ischemic attack or stroke: a pilot study." *Circ Cardiovasc Imaging* 3(5): 536-41.
- Nabavi, D. G., D. Georgiadis, et al. (1996). "Detection of microembolic signals in patients with middle cerebral artery stenosis by means of a bigate probe. A pilot study." *Stroke* 27(8): 1347-9.
- Orlandi, G., G. Parenti, et al. (1997). "Silent cerebral microembolism in asymptomatic and symptomatic carotid artery stenoses of low and high degree." *Eur Neurol* 38(1): 39-43.
- Poppert, H., S. Sadikovic, et al. (2006). "Embolic signals in unselected stroke patients: prevalence and diagnostic benefit." *Stroke* 37(8): 2039-43.
- Ringelstein, E. B., D. W. Droste, et al. (1998). "Consensus on microembolus detection by TCD. International Consensus Group on Microembolus Detection." *Stroke* 29(3): 725-9.
- Ritter, M. A., R. Dittrich, et al. (2008). "Prevalence and prognostic impact of microembolic signals in arterial sources of embolism. A systematic review of the literature." *J Neurol* 255(7): 953-61.
- Ritter, M. A., K. Jurk, et al. (2009). "Microembolic signals on transcranial Doppler ultrasound are correlated with platelet activation markers, but not with platelet-leukocyte associates: a study in patients with acute stroke and in patients with asymptomatic carotid stenosis." *Neurol Res* 31(1): 11-6.
- Russell, D., K. P. Madden, et al. (1991). "Detection of arterial emboli using Doppler ultrasound in rabbits." *Stroke* 22(2): 253-8.
- Sebastian, J., C. Derksen, et al. (2011). "The role of transcranial Doppler embolic monitoring in the management of intracranial arterial stenosis." *J Neuroimaging* 21(2): e166-8.
- Segura, T., J. Serena, et al. (2001). "Embolism in acute middle cerebral artery stenosis." *Neurology* 56(4): 497-501.
- Seok, J. M., S. G. Kim, et al. (2010). "Coagulopathy and embolic signal in cancer patients with ischemic stroke." *Ann Neurol* 68(2): 213-9.
- Serena, J., T. Segura, et al. (2000). "Microembolic signal monitoring in hemispheric acute ischaemic stroke: a prospective study." *Cerebrovasc Dis* 10(4): 278-82.
- Siebler, M., A. Kleinschmidt, et al. (1994). "Cerebral microembolism in symptomatic and asymptomatic high-grade internal carotid artery stenosis." *Neurology* 44(4): 615-8.

- Siebler, M., A. Nachtmann, et al. (1995). "Cerebral microembolism and the risk of ischemia in asymptomatic high-grade internal carotid artery stenosis." *Stroke* 26(11): 2184-6.
- Sitzer, M., M. Siebler, et al. (1995). "Cerebral microembolism in atherosclerotic carotid artery disease: facts and perspectives." *Funct Neurol* 10(6): 251-8.
- Sliwka, U., A. Lingnau, et al. (1997). "Prevalence and time course of microembolic signals in patients with acute stroke. A prospective study." *Stroke* 28(2): 358-63.
- Spence, J. D., A. Tamayo, et al. (2005). "Absence of microemboli on transcranial Doppler identifies low-risk patients with asymptomatic carotid stenosis." *Stroke* 36(11): 2373-8.
- Spencer, M. P., G. H. Lawrence, et al. (1969). "The use of ultrasonics in the determination of arterial aeroembolism during open-heart surgery." *Ann Thorac Surg* 8(6): 489-97.
- Telman, G., E. Sprecher, et al. (2011). "Potential relevance of low-intensity microembolic signals by TCD monitoring." *Neurol Sci* 32(1): 107-11.
- Tinkler, K., M. Cullinane, et al. (2002). "Asymptomatic embolisation in non-valvular atrial fibrillation and its relationship to anticoagulation therapy." *Eur J Ultrasound* 15(1-2): 21-7.
- Tong, D. C. and G. W. Albers (1995). "Transcranial Doppler-detected microemboli in patients with acute stroke." *Stroke* 26(9): 1588-92.
- Valton, L., V. Larrue, et al. (1998). "Microembolic signals and risk of early recurrence in patients with stroke or transient ischemic attack." *Stroke* 29(10): 2125-8.
- Wong, K. S. (2005). "Is the measurement of cerebral microembolic signals a good surrogate marker for evaluating the efficacy of antiplatelet agents in the prevention of stroke?" *Eur Neurol* 53(3): 132-9.
- Wong, K. S., S. Gao, et al. (2002). "Mechanisms of acute cerebral infarctions in patients with middle cerebral artery stenosis: a diffusion-weighted imaging and microemboli monitoring study." *Ann Neurol* 52(1): 74-81.
- Wong, K. S., S. Gao, et al. (2001). "A pilot study of microembolic signals in patients with middle cerebral artery stenosis." *J Neuroimaging* 11(2): 137-40.
- Zuromskis, T., R. Wetterholm, et al. (2008). "Prevalence of micro-emboli in symptomatic high grade carotid artery disease: a transcranial Doppler study." *Eur J Vasc Endovasc Surg* 35(5): 534-40.

IntechOpen



Acute Ischemic Stroke

Edited by Prof. Julio Cesar Garcia Rodriguez

ISBN 978-953-307-983-7

Hard cover, 236 pages

Publisher InTech

Published online 18, January, 2012

Published in print edition January, 2012

Despite significant technological advances in recent years, their impact on our overall health and social, well-being is not always clear to see. Perhaps, one of the best examples of this can be highlighted by the fact that mortality rates as a result of cerebrovascular diseases have hardly changed, if at all. This places cerebrovascular diseases as one of the most prominent causes of both disability and death. In Cuba, for instance, a total of 22,000 cases of cerebrovascular diseases are reported each year in a country where life expectancy should increase to 80 years in the near future. In such a situation, to have a book that includes in a clear and summarized way, a group of topics directly related to the preclinical investigations advances and the therapeutic procedures for the cerebrovascular disease in its acute phase constitutes a useful tool for the wide range of the contributors to this affection's problems solution. In this group is included students, professors, researchers, and health policy makers whose work represents one of the greatest social and human impact challenges of the XXI century basic and clinical neurosciences.

How to reference

In order to correctly reference this scholarly work, feel free to copy and paste the following:

Titto Idicula and Lars Thomassen (2012). Microemboli Monitoring in Ischemic Stroke, *Acute Ischemic Stroke*, Prof. Julio Cesar Garcia Rodriguez (Ed.), ISBN: 978-953-307-983-7, InTech, Available from: <http://www.intechopen.com/books/acute-ischemic-stroke/microemboli-monitoring-in-ischemic-stroke>

INTECH
open science | open minds

InTech Europe

University Campus STeP Ri
Slavka Krautzeka 83/A
51000 Rijeka, Croatia
Phone: +385 (51) 770 447
Fax: +385 (51) 686 166
www.intechopen.com

InTech China

Unit 405, Office Block, Hotel Equatorial Shanghai
No.65, Yan An Road (West), Shanghai, 200040, China
中国上海市延安西路65号上海国际贵都大饭店办公楼405单元
Phone: +86-21-62489820
Fax: +86-21-62489821

© 2012 The Author(s). Licensee IntechOpen. This is an open access article distributed under the terms of the [Creative Commons Attribution 3.0 License](https://creativecommons.org/licenses/by/3.0/), which permits unrestricted use, distribution, and reproduction in any medium, provided the original work is properly cited.

IntechOpen

IntechOpen