We are IntechOpen, the world's leading publisher of Open Access books Built by scientists, for scientists

6,900
Open access books available

185,000
International authors and editors

200M
Downloads

Our authors are among the

154
Countries delivered to

TOP 1%
most cited scientists

12.2%
Contributors from top 500 universities



WEB OF SCIENCE™

Selection of our books indexed in the Book Citation Index in Web of Science™ Core Collection (BKCI)

Interested in publishing with us?
Contact book.department@intechopen.com

Numbers displayed above are based on latest data collected.
For more information visit www.intechopen.com



Chapter 4

Chronic Total Occlusion (CTO): Scientific Benefit and Principal Interventional Approach

Michael Behnes and Kambis Mashayekhi

Additional information is available at the end of the chapter

http://dx.doi.org/10.5772/intechopen.68303

Abstract

Chronic total occlusion (CTO) of coronary arteries are found in about 20% of patients undergoing percutaneous coronary intervention (PCI) and in about 50% of post-CABG patients. Specialized centers can now achieve success rates of over 85%, which is a result of technical advancements in retrograde techniques irrespective of the CTO anatomy. Due to the complexity of retrograde CTO-techniques, a consensus paper issued by the EuroCTO-Club requires interventional cardiologists to have sufficient experience in antegrade approaches (>300 antegrade CTO-cases, 50/year) with additional retrograde training (25 retrograde cases each as first and second operator) before becoming an independent retrograde operator. The increased investment in time and technical resources may only be justified if the patient has a clear clinical benefit. However, technical advancements and the clearer evidence that complete revascularization can be achieved in patients with coronary multivessel disease have attracted growing interest in recent years from interventional cardiologists in treating CTO. The chapter will review current knowledge in the interventional treatment of CTO and focuses on indications and the potential benefits for the individual patient being based on the current state of scientific evidence.

Keywords: chronic total occlusion, CTO, percutaneous coronary intervention, PCI

1. Introduction

Chronic total occlusions (CTO) of coronary arteries are defined as a complete coronary arterial occlusion (thrombolysis in myocardial infarction, TIMI grade 0) being present for more than 3 months. About 20% of patients undergoing percutaneous coronary interventions (PCI) reveal a CTO, whereas in patients with prior coronary artery bypass grafting (CABG), CTOs are even more common in more than 50% [1]. Although registry data demonstrate an improvement of the patients' symptoms such as angina pectoris or dyspnea [2] and a reduction of

INTECH
open science | open minds

© 2017 The Author(s). Licensee InTech. This chapter is distributed under the terms of the Creative Commons Attribution License (http://creativecommons.org/licenses/by/3.0), which permits unrestricted use, distribution, and reproduction in any medium, provided the original work is properly cited. CC BY

adverse cardiac events [3, 4] after successful revascularization of a CTO, the overall clinical benefit is still under controversial debate, since prospective randomized controlled studies are still lacking [5, 6]. This is due partly to the greater complexity of catheter-based interventional techniques and the higher demand for materials compared to PCIs of nonchronically occlusive coronary lesions. In contrast, over the last decade, modern and novel developments of special techniques and materials increased the success rates of CTO revascularization in specialized centers toward more than 85% alongside acceptable low complication rates. This technical advance and the growing scientific evidence envisaging potential complete coronary revascularization in patients suffering from coronary multivessel disease [7, 8] have pushed CTO-PCIs into the spotlight of modern interventional cardiology.

2. Indication to revascularize a CTO

In more than 50% left ventricular (LV) function is still preserved in the territory of supply of the CTO artery [9], whereas the maintaining supply by collateral connections (CCs) is sufficient for only 20% of CTO patients while preventing exercise-induced myocardial ischemia [10, 11]. The fractional flow reserve (FFR) distally of the CTO lesion is usually less than 0.5 reflecting an insufficient collateral circulation [12]. Accordingly, exercise-testing oftentimes reveals an exercise-induced myocardial ischemia in the territory of supply of the chronically occluded coronary artery.

No prospective randomized controlled studies have been published yet evaluating clinical endpoints in patients with CTO-PCI compared to patients being treated conservatively by optimal medical therapy. However, there are numerous observational studies comparing a successful with unsuccessful CTO-PCI. A meta-analysis of these retrospective registry data show an improvement of angina pectoris and a decrease of consecutive need for CABG surgery after successful CTO-PCI [2].

Although symptoms' relief instead of prognostic benefit represents the primary indication for an elective CTO-PCI, the prognostic aspect is debated increasingly as a potential indication. Accordingly, there are still only retrospective cohort studies available suggesting a potential prognostic benefit after successful CTO-PCI [13]. The largest CTO registry from the UK database demonstrated a 30% improvement of long-term survival both for patients with successful PCI of at least one CTO as well as for those with complete coronary revascularization in 13,433 CTO patients [14].

Sub-analyses of the New York State Registry including more than 21,000 patients with elective coronary stent implantation showed that a complete revascularization was associated with an improved adjusted long-term survival compared to incomplete revascularization including CTOs [8]. These data support the concept targeting the complete revascularization including the revascularization of coronary CTOs.

Figure 1 shows own data from a recent monocentric analysis including 1,642 CTO-patients. The prognostic benefit of a CTO-PCI depends on the extend of coronary artery disease and is most prominent in patients with a coronary three-vessel disease [15].

http://dx.doi.org/10.5772/intechopen.68303

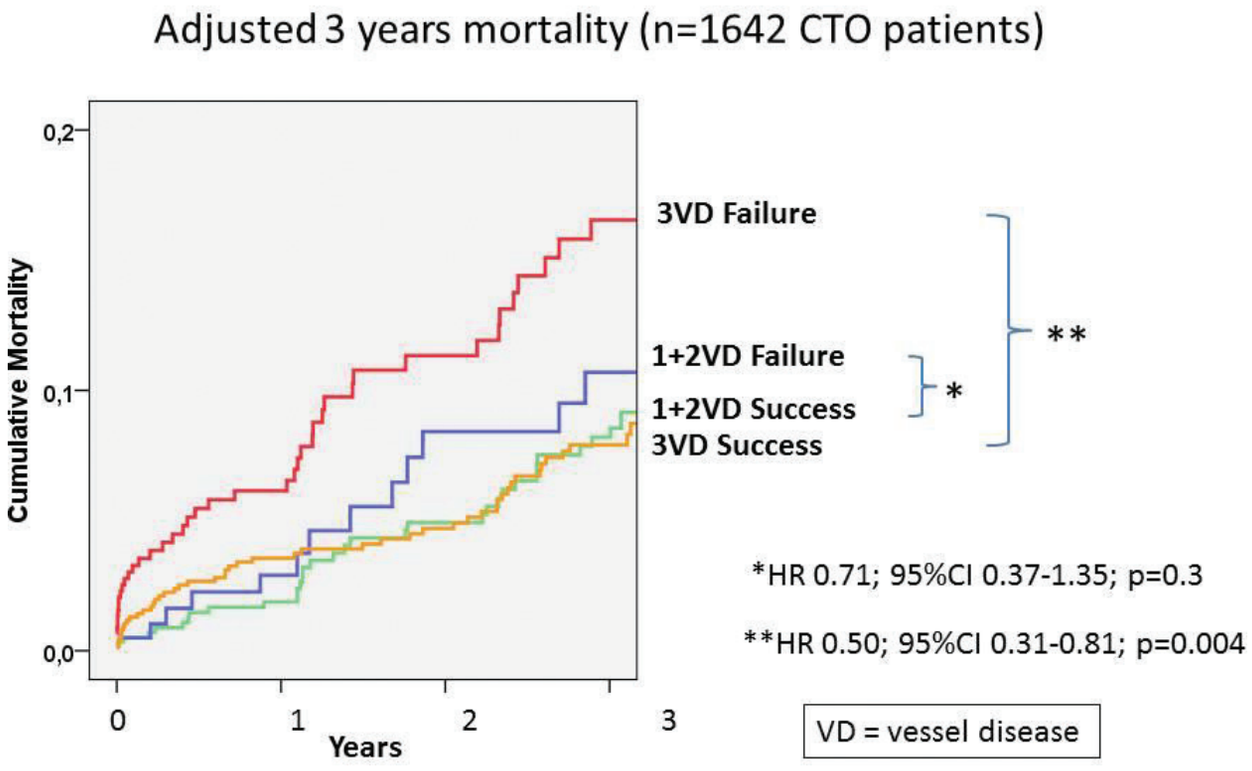


Figure 1. Adjusted 3-year mortality of 1,642 CTO patients presenting at the University Heart Centre Bad Krozingen, Germany. A clear prognostic benefit is shown for complete coronary revascularization, especially in patients with a coronary three-vessel disease including a CTO (HR, hazard ratio; CI, confidence interval) a CTO (HR, hazard ratio; CI, confidence interval) [15].

A main mechanism for a beneficial prognostic influence of a successful CTO-PCI may consist in an improved tolerance for future acute coronary syndromes. A sub-analysis from the HORIZONS-AMI-study showed that patients with an ST segment elevation myocardial infarction (STEMI) and a concomitant CTO revealed a significantly increased mortality both in the acute phase and within long-term follow-up, especially in the presence of a coronary three-vessel disease [16]. Another registry database demonstrated that the presence of a CTO was associated with the future development of malignant ventricular arrhythmias in patients with an ischemia-related LV dysfunction [17].

The so-called EURO-CTO-study has just finished the recruiting phase. It represents the first prospective and randomized CTO-study comparing CTO-PCIs with optimal medical treatment focusing on the improvement of predefined clinical endpoints (i.e., quality of live at 1 year, death or myocardial infarction at 3 years). Furthermore, the prospective DECISION-PCI-study from Korea randomizes CTO patients either to PCI or optimal medical treatment in order to evaluate the influence of CTO-PCI on cardiovascular mortality and future myocardial infarction at 5 years.

Whether LV function being assessed by cardiovascular magnetic resonance imaging (cMRI) might be improved is currently being evaluated within the REVASC-study, in which 200 patients with CTOs are randomized to PCI or optimal medical treatment. Within a prior smaller cMRI study, regional LV function depended on the extend of transmural scarring after myocardial infarction [18], whereas a further meta-analysis of registry data demonstrated an improvement of global LV ejection fraction (LVEF) of 4.7% [19].

3. Principal approaches during CTO-PCI

As shown in **Figure 2**, the principal factors on which the indication for revascularization of a CTO depends on comprise the following:

- Extend of patient's symptoms under optimal medical therapy.
- Exercise testing.
- Global and regional ventricular function and viability.
- Severity of coronary artery disease.
- Localization and morphology of the CTO.

Considering these factors before CTO-PCI allows the estimation of the potential benefit for the patient, as well as the technical severity and risk being associated with the intervention. Using the so-called J-CTO-score reveals optimal graduation of the complexity of the CTO-lesion itself and is more commonly being applied by experienced CTO operators [20].

The latest European guidelines for myocardial revascularization from the year 2014 [21] recommended a class IIa, with a level of evidence B ("*Percutaneous recanalization of CTOs may be considered in patients with suspected ischemia reduction in a corresponding myocardial territory and/or angina relief.*"), and retrograde recanalization techniques are recommended only by a class IIB, level of evidence C ("*Retrograde recanalization of CTOs may be considered after a failed antegrade approach or as the primary approach for selected patients.*").

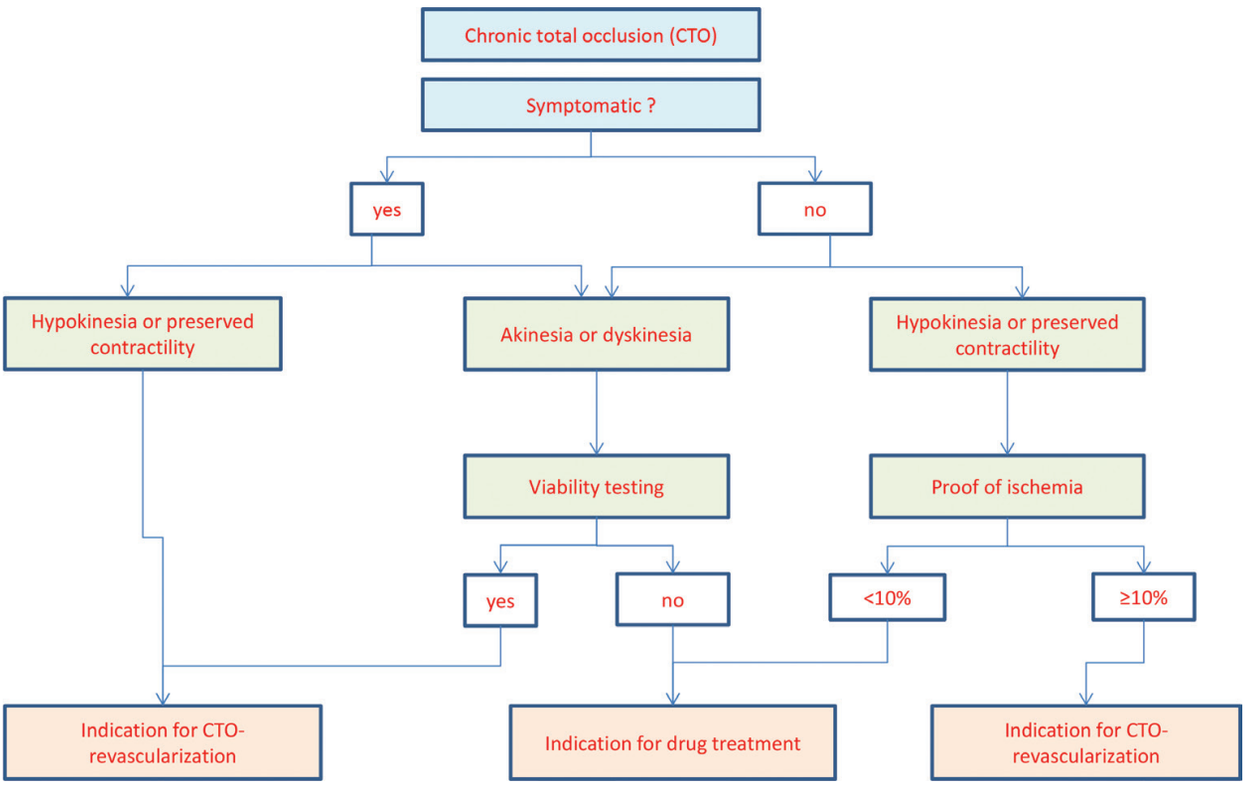


Figure 2. Indications for CTO-revascularization.

This lower recommendation class compared to the PCI of nonchronically occluded coronary lesions is in conflict to the nowadays very high success rates and low complication rates of CTO-PCIs being performed by experienced interventionalists. For instance, patients with prior CABG and a complex morphology of occluded native coronary arteries as well as consecutively occluded bypasses years after CABG surgery may benefit most from a technically demanding and long-lasting antegrade-retrograde but finally successful recanalization of native coronary arteries, as these patients may become free from limiting symptoms in daily life [22].

4. Antegrade recanalization techniques

The close cooperation of members of national and international CTO-expert groups such as the EuroCTO-club in collaboration with Japanese CTO-specialists refined and improved specific CTO techniques for more than 10 years. As a result, their experiences consolidated and were summarized including numerous publications about technical approaches and interventional steps in the so-called expert consensus statements [9, 23, 24].

The primary aim is to advance a coronary guide wire through the CTO lesion into the distal true lumen of the coronary artery. Most interventionalists at first apply a soft, polymer-jacked recanalization wire with a reduced tip diameter, which passes the CTO lesion in about 40% into the right direction usually through microchannels or soft tissue at the site of the occlusion. In the case of hard and severely calcified parts of the occlusion, a so-called "wire escalation strategy" is required using recanalization wires with increasing tip loads. Within a next step, a medium-heavy, very well guidable recanalization wire is used, when the course of the CTO lesion is unclear. In contrast, when the course of the CTO-lesion is recognizable again, a harder recanalization wire with a reduce tip diameter is used, which in turn reveals an increasing force to penetrate the CTO-tissue and is targeted actively into the true distal coronary arterial lumen. The correct distal position of the wire has to be confirmed in two different angulations by contralateral contrast injections through the contralateral coronary artery (i.e., from LCA in the case of RCA-CTO and from RCA in the case of LCA-CTO). This makes a double arterial access necessary for most CTO-PCIs. When the recanalization wire does not pass the distal end of the CTO into the true vessel lumen, the so-called "parallel-wire technique" may be applied. Here, the first wire marks the false pathway, whereas a second mostly harder wire is used additionally and usually enters then the distal lumen. A crucial technical device are microcatheters—catheters of very narrow diameters—which will be advanced over and to the tip of the recanalization wires. They secure the achieved recanalization pathway and thereby exchanging to other recanalization wires becomes possible.

After successful wire passage through the CTO-lesion, predilation with increasing balloon sizes will be performed with final implantation of drug-eluting coronary stents, which ensure valuable long-term results [25].

The success rates of the above-described antegrade recanalization techniques reach 55–80% depending of characteristics of patients and CTO lesions [26–29].

5. Retrograde recanalization techniques

In about 50% of CTOs, very complex occlusions are present being characterized by a straight nontapered proximal cap, long length or torturous course of the lesion, diffuse alterations of the distal vessel, or prior failures of recanalization attempts [20]. Retrograde recanalization techniques were introduced by Japanese CTO experts and have increased significantly the success rates of these complex CTOs without increasing peri-interventional complication rates [30–32]. The main goal of all retrograde techniques is to advance successfully a coronary wire to the distal end of the CTO lesion using collateral connections originating from the contra-lateral coronary artery. Additionally, ipsilateral retrograde techniques without using contra-lateral collaterals can be applied [33, 34]. **Figure 3** shows schematically an occlusion of the right coronary artery (RCA) and wire positioning using epi-myocardial collateral connections to the distal end of the CTO (**Figure 3A**, **B**). This retrograde wire marks exactly the distal end of the occlusion and can afterwards be targeted precisely by an antegrade wire, which will be able to be advanced antegradely and parallel to the retrograde "marker" wire into the distal vessel lumen (so-called "marker wire" technique, **Figure 3C**, **D**).

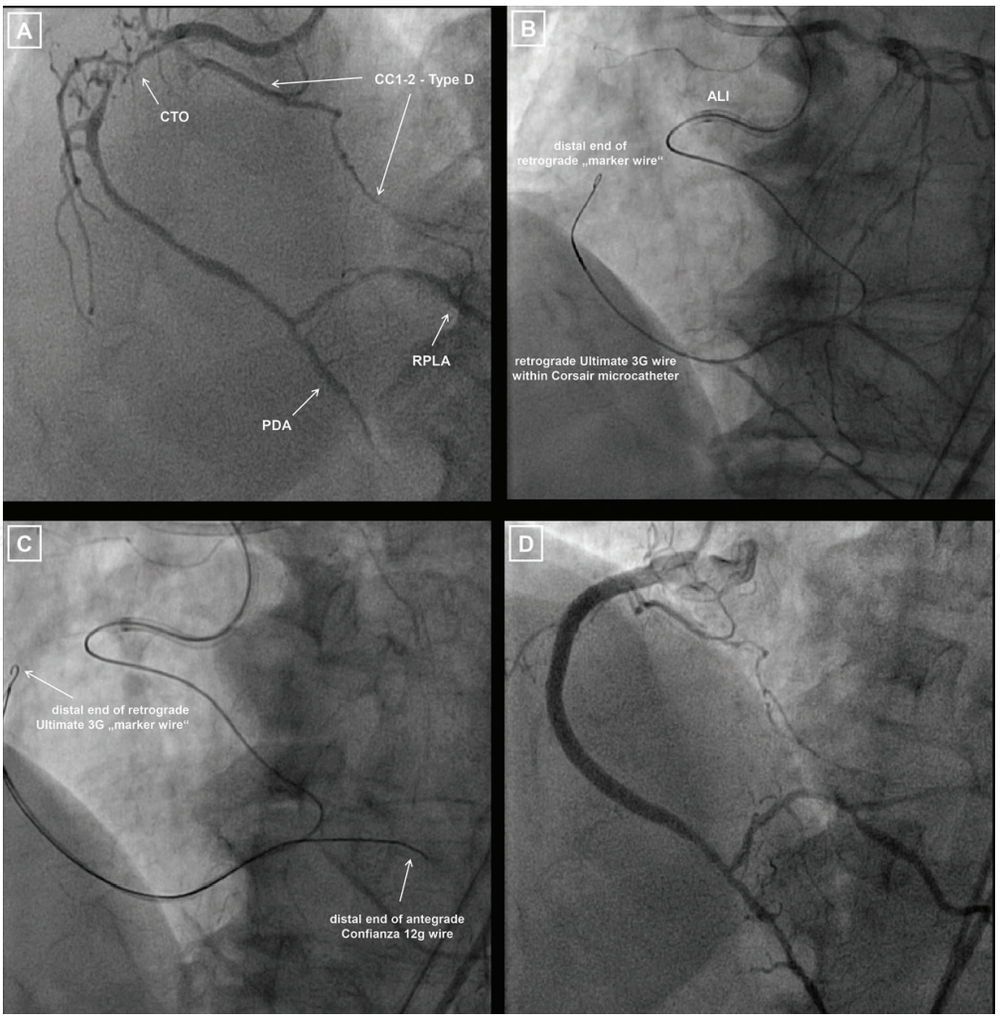


Figure 3. "Marker-wire" technique (CTO, chronic total occlusion) [34].

http://dx.doi.org/10.5772/intechopen.68303

Occasionally, more complex retrograde techniques may be performed, such as the "reverse-CART" ("controlled antegrade and retrograde tracking")-technique [35, 36]. Here, balloon inflation over the antegrade wire creates space within the CTO lesion, which alleviates the entry of the retrograde wire, which may then advance parallel to the antegrade wire into the antegrade guiding catheter (**Figure 4A**, **B**). A consecutively introduced microcatheter protects

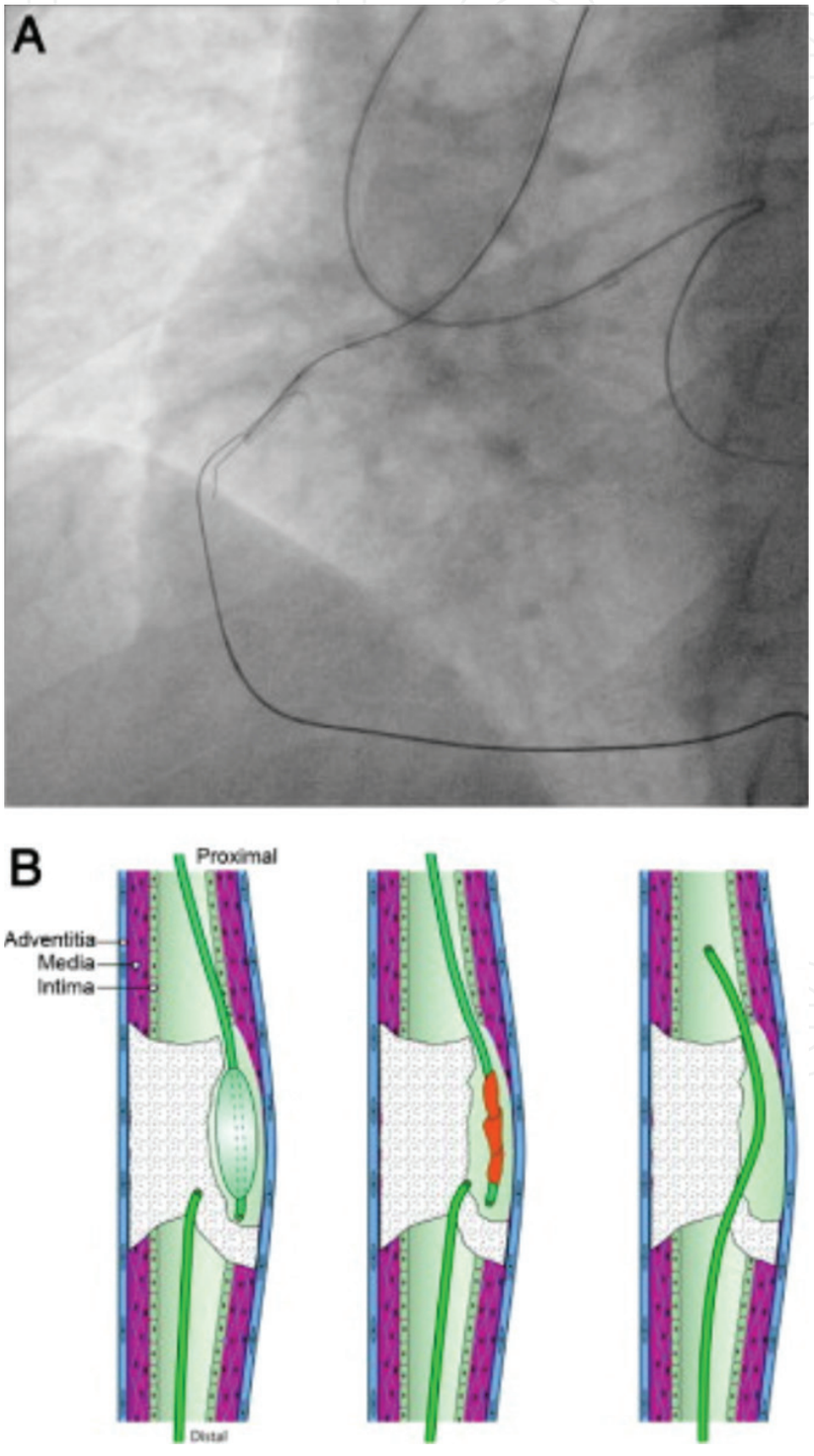


Figure 4. "Reverse-CART" ("controlled antegrade and retrograde tracking") technique [36].

coronary circulation, and within the microcatheter, a 330-cm long special externalization wire can be advanced from retrogradely and outside of the body (so-called "externalization"). After wire externalization, balloon dilation and stent implantation will then be performed antegradely using the externalization wire.

6. Recanalization strategies

Most CTO lesions can be recanalized by antegrade techniques. In about 30%, a retrograde technique is necessary due to the complex morphology of the CTO (**Figure 5**). An escalation of the recanalization strategy is valuable, because an antegrade attempt may be successful in the case of a complex morphology of the CTO. Retrograde methods reveal a high technical expertise and should only be performed independently by interventional cardiologists with sufficient training in antegrade techniques (i.e., >300 antegrade CTO-interventions, >50/year) and additional training in retrograde techniques (25 retrograde cases as second and primary operator each), as stated in a consensus document of the EuroCTO-club [9]. In the presence of high expertise in all recanalization techniques, availability of necessary specific materials and a possible widened indication up to 90% of CTOs can be recanalized. However, the high

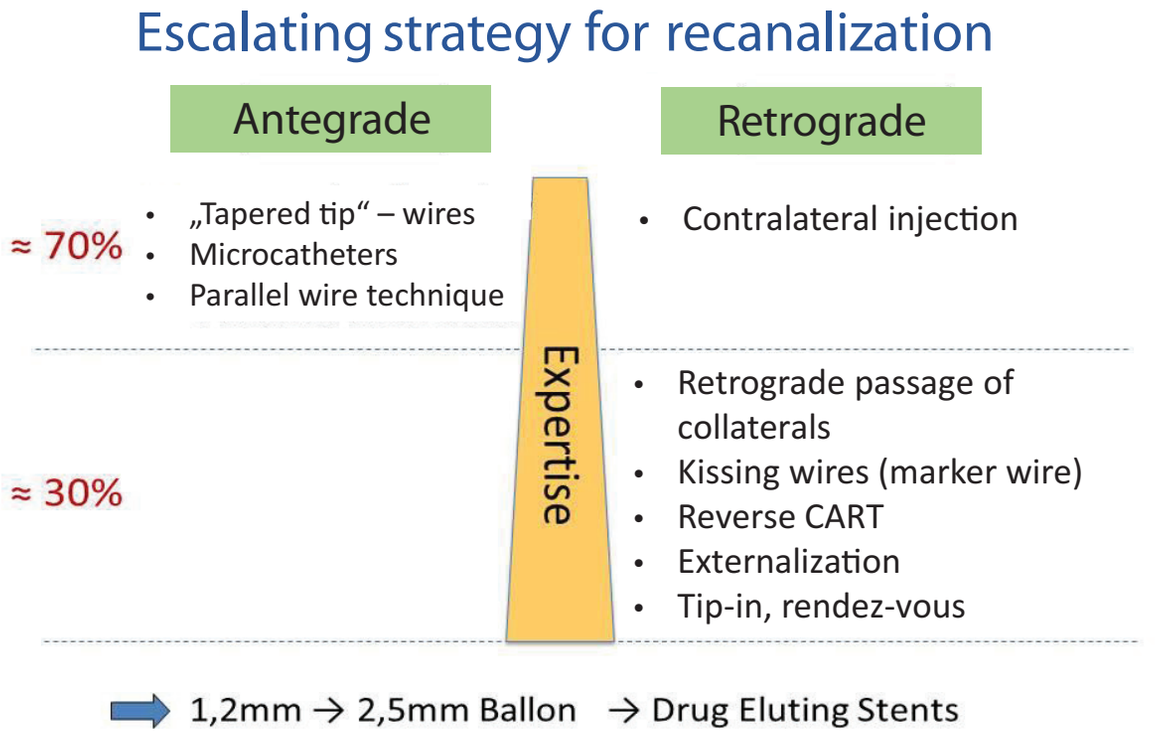


Figure 5. Escalating strategies for recanalization (CART, controlled antegrade and retrograde tracking).

technical demand and effort in time with longer radiation exposure are justified only in recognition of a presumed clinical benefit for the individual patient.

Author details

Michael Behnes[1]* and Kambis Mashayekhi[2]

*Address all correspondence to: michael.behnes@umm.de

1 First Department of Medicine, University Medical Centre Mannheim (UMM), Faculty of Medicine Mannheim, University of Heidelberg, Mannheim, Germany

2 Division of Cardiology and Angiology II, University Heart Center Freiburg Bad Krozingen, Bad Krozingen, Germany

References

[1] Fefer P, et al. Current perspectives on coronary chronic total occlusions: The Canadian Multicenter Chronic Total Occlusions Registry. Journal of the American College of Cardiology. 2012;**59**(11):991-997.

[2] Joyal D, Afilalo J, Rinfret S. Effectiveness of recanalization of chronic total occlusions: A systematic review and meta-analysis. American Heart Journal. 2010;**160**(1):179-187.

[3] Mehran R, et al. Long-term outcome of percutaneous coronary intervention for chronic total occlusions. JACC Cardiovascular Interventions. 2011;**4**(9):952-961.

[4] Pancholy SB, et al. Meta-analysis of effect on mortality of percutaneous recanalization of coronary chronic total occlusions using a stent-based strategy. American Journal of Cardiology. 2013;**111**(4):521-525.

[5] Galassi AR, et al. Appropriateness of percutaneous revascularization of coronary chronic total occlusions: An overview. European Heart Journal. 2016;**37**(35):2692-2700.

[6] Strauss BH, Shuvy M, Wijeysundera HC. Revascularization of chronic total occlusions: Time to reconsider? Journal of the American College of Cardiology. 2014;**64**(12):281-289.

[7] Garcia S, et al. Outcomes after complete versus incomplete revascularization of patients with multivessel coronary artery disease: A meta-analysis of 89,883 patients enrolled in randomized clinical trials and observational studies. Journal of the American College of Cardiology. 2013;**62**(16):1421-1431.

[8] Hannan EL, et al. Impact of completeness of percutaneous coronary intervention revascularization on long-term outcomes in the stent era. Circulation. 2006;**113**(20):2406-2412.

[9] Sianos G, et al. Recanalisation of chronic total coronary occlusions: 2012 consensus document from the EuroCTO club. EuroIntervention. 2012;**8**(1):139-145.

[10] Meier P, et al. Beneficial effect of recruitable collaterals: A 10-year follow-up study in patients with stable coronary artery disease undergoing quantitative collateral measurements. Circulation. 2007;**116**(9):975-983.

[11] Werner GS, et al. Angiographic assessment of collateral connections in comparison with invasively determined collateral function in chronic coronary occlusions. Circulation. 2003;**107**(15):1972-1977.

[12] Zimarino M, et al. Rapid decline of collateral circulation increases susceptibility to myocardial ischemia: The trade-off of successful percutaneous recanalization of chronic total occlusions. Journal of the American College of Cardiology. 2006;**48**(1):59-65.

[13] Khan MF, et al. Effects of percutaneous revascularization of chronic total occlusions on clinical outcomes: A meta-analysis comparing successful versus failed percutaneous intervention for chronic total occlusion. Catheter Cardiovascular Interventions. 2013;**82**(1):95-107.

[14] George S, et al. Long-term follow-up of elective chronic total coronary occlusion angioplasty: Analysis from the U.K. Central Cardiac Audit Database. Journal of the American College of Cardiology. 2014;**64**(3):235-243.

[15] Toma A, et al. Impact of multi-vessel versus single-vessel disease on outcomes after percutaneous coronary interventions for chronic total occlusions. Clinical Research in Cardiology. 2017 Feb 24. [Epub ahead of print]

[16] Claessen BE, et al. Gender differences in long-term clinical outcomes after percutaneous coronary intervention of chronic total occlusions. Journal of Invasive Cardiology. 2012;**24**(10):484-488.

[17] Nombela-Franco L, et al. Ventricular arrhythmias among implantable cardioverter-defibrillator recipients for primary prevention: Impact of chronic total coronary occlusion (VACTO Primary Study). Circulation: Arrhythmia and Electrophysiology. 2012;**5**(1): 147-154.

[18] Kirschbaum SW, et al. Contractile reserve in segments with nontransmural infarction in chronic dysfunctional myocardium using low-dose dobutamine CMR. JACC Cardiovascular Imaging. 2010;**3**(6):614-622.

[19] Hoebers LP, et al. Meta-analysis on the impact of percutaneous coronary intervention of chronic total occlusions on left ventricular function and clinical outcome. International Journal of Cardiology. 2015;**187**:90-96.

[20] Morino Y, et al. Predicting successful guidewire crossing through chronic total occlusion of native coronary lesions within 30 minutes: The J-CTO (Multicenter CTO Registry in Japan) score as a difficulty grading and time assessment tool. JACC Cardiovascular Interventions. 2011;**4**(2):213-221.

[21] Authors/Task Force M, et al. 2014 ESC/EACTS Guidelines on myocardial revascularization: The Task Force on Myocardial Revascularization of the European Society of Cardiology (ESC) and the European Association for Cardio-Thoracic Surgery (EACTS)

Developed with the special contribution of the European Association of Percutaneous Cardiovascular Interventions (EAPCI). European Heart Journal. 2014;**35**(37):2541-2619.

[22] Michael TT, et al. Impact of prior coronary artery bypass graft surgery on chronic total occlusion revascularisation: Insights from a multicentre US registry. Heart. 2013; **99**(20):1515-1518.

[23] Brilakis ES, et al. A percutaneous treatment algorithm for crossing coronary chronic total occlusions. JACC Cardiovascular Interventions. 2012;**5**(4):367-379.

[24] Galassi AR, et al. Retrograde recanalization of chronic total occlusions in Europe: Procedural, in-hospital, and long-term outcomes from the multicenter ERCTO registry. Journal of the American College of Cardiology. 2015;**65**(22):2388-2400.

[25] Saeed B, et al. Use of drug-eluting stents for chronic total occlusions: A systematic review and meta-analysis. Catheter Cardiovascular Interventions. 2011;**77**(3):315-332.

[26] Michael TT, et al. Procedural outcomes of revascularization of chronic total occlusion of native coronary arteries (from a multicenter United States registry). American Journal of Cardiology. 2013;**112**(4):488-492.

[27] Syrseloudis D, et al. Increase in J-CTO lesion complexity score explains the disparity between recanalisation success and evolution of chronic total occlusion strategies: Insights from a single-centre 10-year experience. Heart. 2013;**99**(7):474-479.

[28] Farooq V, et al. The negative impact of incomplete angiographic revascularization on clinical outcomes and its association with total occlusions: The SYNTAX (Synergy between Percutaneous Coronary Intervention with Taxus and Cardiac Surgery) trial. Journal of the American College of Cardiology. 2013;**61**(3):282-294.

[29] Galassi AR, et al. In-hospital outcomes of percutaneous coronary intervention in patients with chronic total occlusion: Insights from the ERCTO (European Registry of Chronic Total Occlusion) registry. EuroIntervention. 2011;**7**(4):472-479.

[30] Patel VG, et al. Angiographic success and procedural complications in patients undergoing percutaneous coronary chronic total occlusion interventions: A weighted meta-analysis of 18,061 patients from 65 studies. JACC Cardiovascular Interventions. 2013;**6**(2):128-136.

[31] Yamane M, et al. Contemporary retrograde approach for the recanalisation of coronary chronic total occlusion: On behalf of the Japanese Retrograde Summit Group. EuroIntervention. 2013;**9**(1):102-109.

[32] Muramatsu T, et al. Changing strategies of the retrograde approach for chronic total occlusion during the past 7 years. Catheter Cardiovascular Interventions. 2013;**81**(4): E178-E185.

[33] Mashayekhi K, et al. Comparison of the ipsi-lateral versus contra-lateral retrograde approach of percutaneous coronary interventions in chronic total occlusions. Catheter Cardiovascular Interventions. 2017;89(4):649-655.

[34] Mashayekhi K, et al. Novel retrograde approach for percutaneous treatment of chronic total occlusions of the right coronary artery using ipsilateral collateral connections: A European centre experience. EuroIntervention. 2016;**11**(11):e1231-e1236.

[35] Brilakis ES, et al. The retrograde approach to coronary artery chronic total occlusions: A practical approach. Catheter Cardiovascular Interventions. 2012;**79**(1):3-19.

[36] Joyal D, et al. The retrograde technique for recanalization of chronic total occlusions: A step-by-step approach. JACC Cardiovascular Interventions. 2012;**5**(1):1-11.

IntechOpen

IntechOpen