

We are IntechOpen, the world's leading publisher of Open Access books Built by scientists, for scientists

6,900

Open access books available

185,000

International authors and editors

200M

Downloads

Our authors are among the

154

Countries delivered to

TOP 1%

most cited scientists

12.2%

Contributors from top 500 universities



WEB OF SCIENCE™

Selection of our books indexed in the Book Citation Index
in Web of Science™ Core Collection (BKCI)

Interested in publishing with us?
Contact book.department@intechopen.com

Numbers displayed above are based on latest data collected.
For more information visit www.intechopen.com



Computed Tomography in Abdominal Imaging: How to Gain Maximum Diagnostic Information at the Lowest Radiation Dose

Kristie M. Guite, J. Louis Hinshaw and Fred T. Lee Jr.

Additional information is available at the end of the chapter

<http://dx.doi.org/10.5772/55903>

1. Introduction

Computed Tomography (CT) was first introduced as a medical device in the 1970's, and has since become a ubiquitous imaging tool. Recent technical advances including faster scan times, improved spatial resolution, and advanced multi-planar reconstruction techniques have led to the application of CT for the evaluation of numerous anatomic abnormalities and disease processes. Approximately 3 million CT scans were performed annually in the United States in 1980, but by 2008 that number had grown to 67 million and it continues to rise. [1] Over two-thirds of all medical radiation is attributable to CT, with 75% of CT scans being performed in the hospital setting. Approximately 40% of CT scans are of the head/neck/spine, 10% of the chest, 47% of the abdomen/pelvis, and the remainder of the extremities or as a procedural tool. [2, 3, 4]

Increasing awareness of medical radiation has paralleled the increase in CT usage with permeation into the popular and scientific press. This has resulted in an emphasis by several organizations on reducing overall medical radiation exposure without compromising diagnostic accuracy and usefulness. Despite this increased awareness and attention, the significance of the increased radiation exposure to the population caused by CT remains unclear. High levels of ionizing radiation exposure are known to increase cancer risk [5, 6, 7] but the data for lower doses of radiation, like those seen during medical imaging (including CT), is less clear and remains controversial. [8, 9, 10] Therefore, in the absence of clarity on this topic, the American College of Radiology (ACR), Health Physics Society (HPS) and other interested organizations have adopted the principles of *As Low As Reasonably Achievable (ALARA)*, *Image Gently* in pediatrics and *Image Wisely* in adults. The common theme of all of these guidelines is to advise physicians to limit radiation exposure to only what is medically necessary. [11, 12]

Several strategies to reduce CT-associated radiation have been attempted. One strategy is to vet CT as the appropriate diagnostic test with preferential use of other imaging modalities such as ultrasound and MRI when able, particularly in pediatrics, and to limit the CT examination to the anatomic area in question. A second strategy involves optimizing scanning parameters (such as kVp, pitch and mA) in order to reduce exposure in all patient populations. [13, 14, 15] If CT is felt to be necessary, applying optimized technical parameters and limiting the scan area can substantially reduce radiation exposure and result in dose reductions as high as 65%. [12, 15] These important techniques are described in other chapters of this book and are not our focus. Rather, we will concentrate on an important, but potentially overlooked source of unnecessary medical radiation, namely, multiphase examinations. We will discuss how multiphasic examination should be used in abdominal imaging with an emphasis on utilizing the minimum number of phases that will suffice for the clinical indication. [16]

1.1. Potential CT phases

The different phases that are possible with state-of-the-art CT scanners are myriad and include scanning before and after contrast administration, delayed imaging, venous and arterial phases, and several others (table 1). Specific patterns of contrast enhancement or evolution of findings over time can dramatically aid in diagnosis in abdominal pathology, thus justifying these additional phases in some patients. However, additional phases should only be necessary in very specific clinical indications, and should be used judiciously as each phase will result in additional radiation. If these additional phases are performed for a specific examination with the same technical parameters as the original phase, which is often the case, the radiation dose is multiplied by the number of phases making it important that the phases performed are clinically indicated and relevant.

Phase		Typical indication	Timing after contrast injection
Non-contrast		Identify calcifications	N/A
Contrast Enhanced			
Angiography		Evaluate vascular anatomy	15-35 sec
Arterial phase	Early	Arterial structures	15-35 sec
	Late	Hypervascular tumors	15-35 sec
Portal venous phase		Majority of routine imaging is performed with this phase. Provides excellent solid organ visualization	60-90 sec
Venous Imaging		Evaluate for venous thrombosis	180 sec
Delayed		Cholangiocarcinoma	10-15 minutes
		Adrenal adenoma	10-15 minutes
		Extravasation (i.e. active bleeding)	7-10 minutes
Renal	Corticomedullary phase	Identification of renal cortical abnormalities	70 sec
	Nephrogenic phase	Characterization and improved visualization of renal masses	100-200 sec
	Excretory phase	Evaluation of the renal collecting system	10 min

Table 1. Common indications for multiphase CT

1.2. Use of multiphasic CT

Multiphase CT examinations are extremely useful in a certain subset of patients. The temptation in a busy practice is to perform CT with a “one size fits all” approach such that physicians will not miss the opportunity to completely characterize even the most unexpected findings. This approach usually means utilizing multiphase scans in all patients to cover multiple potential scenarios. Since most patients do not benefit from additional phases, this practice results in unnecessary radiation in the majority of patients. The dose-multiplication effect of these unnecessary phases can be dramatically reduced or eliminated with individual tailoring of CT exams to the specific clinical scenario. [16]

In an attempt to address this issue, the American College of Radiology (ACR) has developed evidence and expert opinion-based appropriateness criteria matching scanning protocols for various clinical conditions. [17] Unfortunately, the criteria often do not address the most appropriate phase for use in a specific clinical scenario, but rather allude to a “CT Abdomen and Pelvis with IV contrast”. Therefore, identification of the most appropriate phases requires a literature review to identify scenarios when additional phases can be expected to add additional useful information. Our approach is to perform single phase imaging (generally the portal venous phase) unless there is specific literature or recommendations to support additional phases. Thus, for the indications addressed by the ACR appropriateness criteria, a portal venous phase is the most likely recommendation. For each indication in the appropriateness criteria, the varying imaging modalities are ranked, but they generally do not discuss the use of different phases in CT. They define 1 as being the least appropriate study for the given indication and 9 as being the most appropriate. Similarly, the Royal College of Radiology has also developed guidelines for the same purpose and these guidelines have many similarities to, but are not identical to the ACR guidelines [18]. For the purposes of this discussion, we will attempt to describe utilization patterns for CT phases that are supported by the medical literature and while these recommendations are partially based upon the ACR guidelines, we also recommend that physicians become familiar with medical literature supporting the use of multiphasic CT.

1.3. Indications for CT by phase

The majority of CT imaging in the head, chest and extremities are performed with single-phase imaging and won't be specifically addressed. However, abdominal imaging is associated with many potential uses for multiple-phase imaging and will be discussed in detail. The majority of abdominal and pelvic CT's can be performed using a single-phase, but the evaluation of some tumor types (hepatic/pancreatic/renal), the urinary collecting system, and trauma patients among others, may be best performed with multiple phases which is described in more detail below.

In discussing the numerous phases and indications for CT, it should be noted that best patient care requires individualized CT protocols based upon each patient's specific symptoms, pathology, and underlying co-morbidities. Although labor intensive, this provides the highest likelihood of an accurate diagnosis with the lowest necessary radiation dose. The following discussion will provide a basic outline of current best practice, but not all clinical scenarios can

be accounted for. Note that the ACR appropriateness criteria can be found on the ACR website (<http://www.acr.org/ac>).

2. Unenhanced CT

Non-contrast CT scans Figure 1a (left) and 1b (right) are of limited use for the differentiation of soft tissue structures. However, materials like blood, calcium (renal stones, vascular atherosclerosis), bone, and pulmonary parenchyma are highly visible and can usually be adequately assessed with non-contrast CT. For example, in the abdomen and pelvis, there are several indications for non-contrast imaging. These include: evaluation of renal calculi; assessment for gross intra-abdominal hemorrhage; and post-endostent volume measurements. In addition, non-contrast images are often obtained in conjunction with contrast enhanced images in evaluating potential renal transplant donors and in the evaluation of the pancreas (in combination with contrast phases). Of note, dual-energy CT and the development of virtual “non-contrast” images may ultimately obviate the combination scans. Additionally, CT angiography examinations performed for pathologies like aneurysms and dissection are frequently performed in conjunction with non-contrast imaging. The non-contrast images facilitate the differentiation of active extravasation or acute bleeding from vascular calcifications.

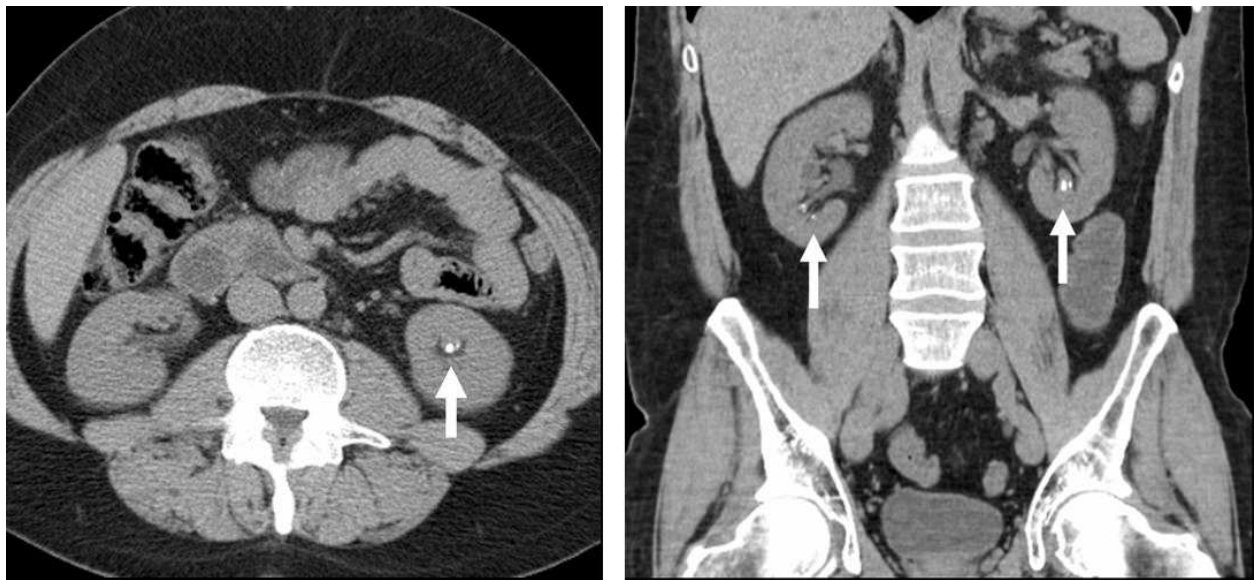

Figure 1. Non-contrast CT demonstrating multiple bilateral renal calculi (arrows), which can be obscured on contrast-enhanced images, particularly delayed images when there is excreted contrast in the renal collecting system; axial left, coronal reformat on right.

3. Contrast-enhanced CT

Contrast enhanced CT examinations can be acquired at a variety of specific time points after intravenous contrast injection (timing is dependent on the phase of contrast enhancement

needed and organ system being evaluated). The timing should be chosen specifically to optimize contrast distribution within the solid organ parenchyma in question.

3.1. Portal venous phase

The most common technique is to perform portal venous phase imaging in the abdomen and pelvis (approximately 60-90 seconds after contrast administration, figure 2). This results in near optimal contrast opacification of the majority of the solid abdominal organs and it is used for a wide variety of indications: nonspecific abdominal pain; hernia; infection; masses (with a few exceptions such as hypervascular, renal, and some hepatic tumors); and in most follow-up examinations. As a general rule, this single phase is adequate unless there is a specific clinical indication that has been shown to benefit from other phases.



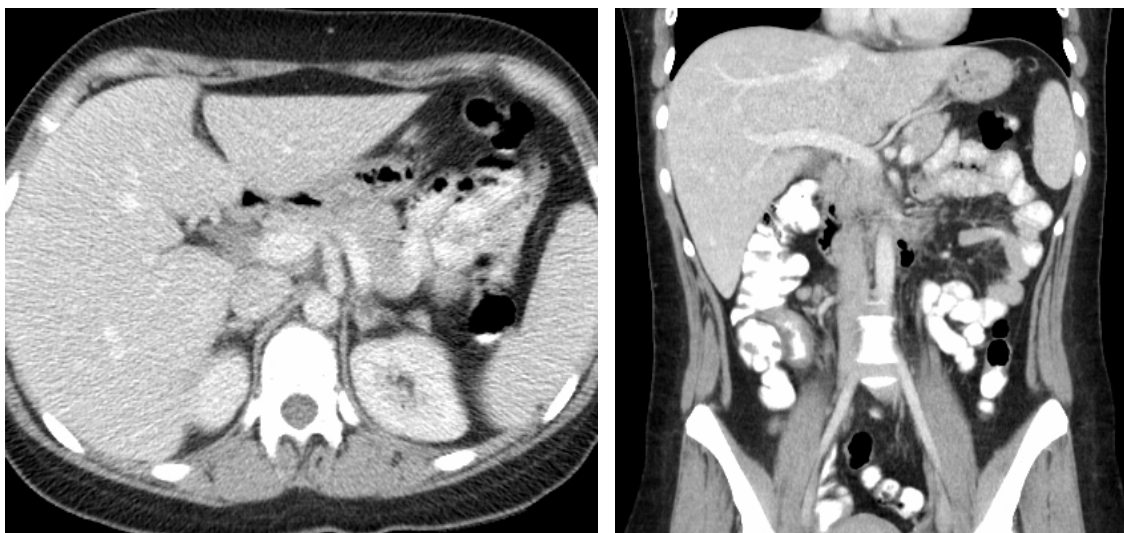

Figure 2. Contrast enhanced CT demonstrating parenchymal enhancement of the intra-abdominal organs in the portal venous phase (axial left, coronal reformat right).

3.2. Early arterial phase (CT Angiography (CTA))

CT angiography (CTA) is highly effective for evaluation of the arterial system, and has largely replaced conventional angiography due to the lower risk profile and ability to survey the entire abdomen. Images are acquired after a rapid bolus of intravenous contrast material (3-7 cc/s) during the arterial phase (15-35 seconds after injection) when the concentration of contrast material in the arterial system is high (figures 3). Images are usually acquired using narrow collimation (<1 mm) and can be retrospectively reconstructed using dedicated 3-dimensional workstations and software. CTA is commonly used in the head and chest in the evaluation of pulmonary emboli, aneurysms, vascular malformations, dissection, bleeding and ischemia. Indications for early arterial phase imaging include: evaluation of aneurysms or dissections (cerebral, aortic, etc.), hepatic, splanchnic or renal arterial anatomy, and arterial imaging in liver or kidney transplantation. Single phase arterial imaging is often used in the evaluation of trauma patients either a complete chest/abdomen/pelvis examination with arterial phase

imaging of the chest and portal venous phase imaging of the abdomen/pelvis or just a portal venous phase of abdomen and pelvis depending on the mechanism and severity of the trauma. CTA is also commonly performed in the abdomen and pelvis for evaluating vascular malformations and in the evaluation of bleeding. Mesenteric ischemia can also be evaluated using CT angiography. CTA of the abdomen and pelvis is often performed in combination with a CTA for evaluating the extremity vasculature.

IntechOpen

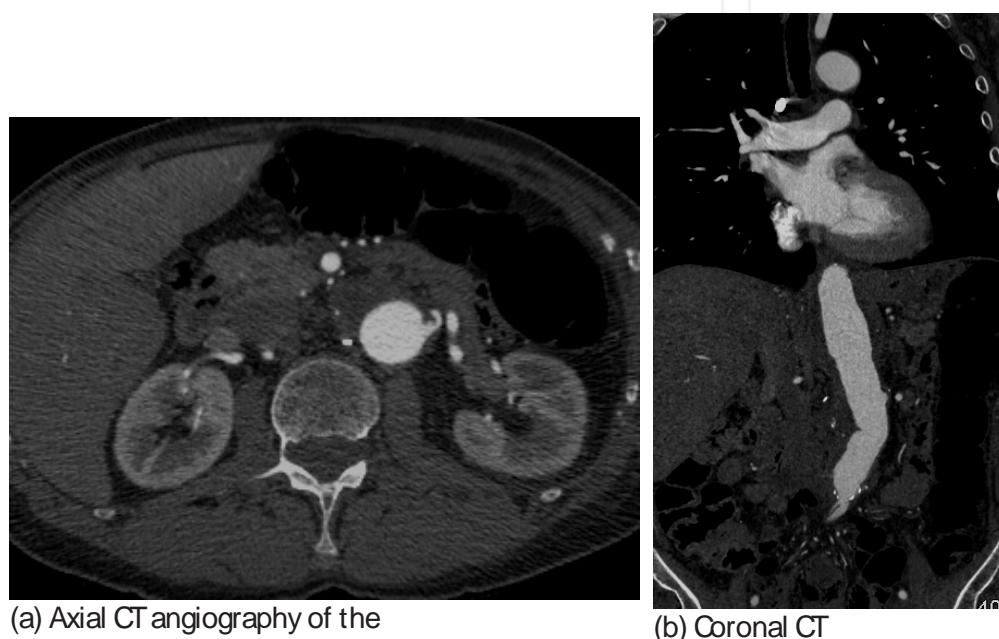

Figure 3. Axial (left) and coronal (right) CT angiography images of the abdominal aorta evaluating for aortic aneurysm.

3.3. Late arterial phase

The late arterial phase is timed to correspond to the peak concentration of contrast material in highly vascular tumors and is performed approximately 20-35 seconds after the injection of intravenous contrast. Early arterial phase imaging is predominantly utilized for angiography and will be discussed separately. Late arterial phase imaging is almost always performed in conjunction with other phases (e.g. portal venous phase) to allow more complete characterization of any identified abnormalities (figure 4). The primary indication for a late arterial phase is for the evaluation of hypervascular tumors of the liver such as hepatocellular carcinoma or hypervascular metastases (figure 4). Typical hypervascular tumors for which this would be used include: hepatocellular carcinoma; renal cell carcinoma; melanoma; carcinoid/neuroendocrine tumors; some sarcomas; choriocarcinoma; and thyroid carcinoma. Although a “hypervascular”, biphasic evaluation would generally be used for these patients, note that a single phase is often adequate for follow up imaging.

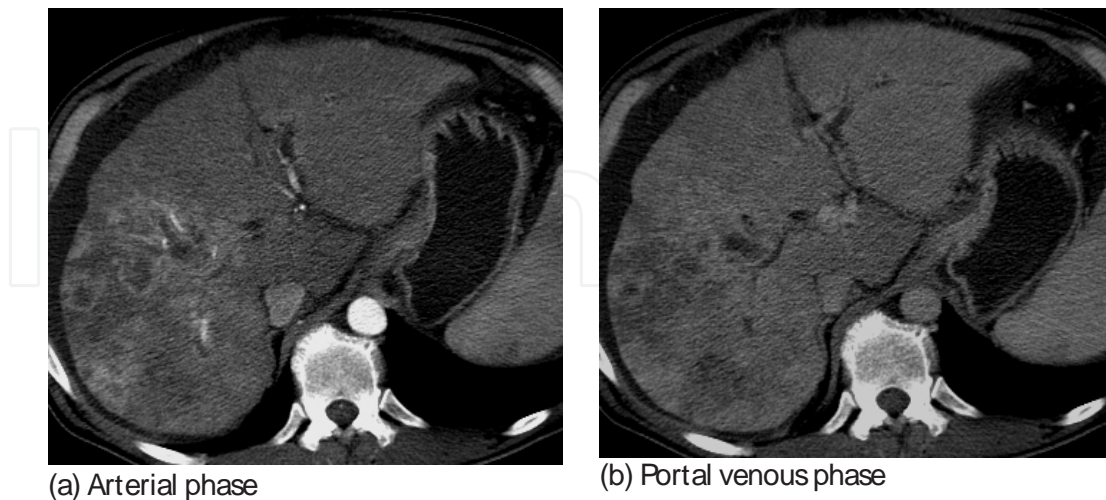

Figure 4. Selected images from a biphasic CT demonstrating early arterial enhancement of a posterior right hepatic lobe mass with mild wash out on delayed phase images in the setting of cirrhosis characteristic of hepatocellular carcinoma.

3.4. Systemic venous phase imaging

CT imaging specific for the venous structures is performed uncommonly. Most venous structures are partially opacified on the routine contrast enhancing images and suffice for most examinations. However, occasionally evaluation of the inferior vena cava is desired, such as prior to IVC filter placement/removal or evaluation of IVC thrombosis.

3.5. Delayed phase

Delayed phase imaging (figure 5) encompasses scanning at a variety of different times following contrast administration, and depends on the pathology in question. Typical delayed imaging times range from a few minutes to up to 15 minutes or longer. The most common indications for delayed phase imaging are evaluation of the kidneys, collecting system (ureters and bladder) and specific kidney, liver, and adrenal tumors. [19, 20] Evaluation of the kidneys, ureters and bladder are discussed separately in the renal imaging section. Cholangiocarcinoma occurring within the extrahepatic biliary tree or intrahepatic cholangiocarcinomas are a common reason for delayed imaging. Cholangiocarcinomas are fibrotic tumors which enhance slowly, and are usually imaged following a 10-15 minute delay. Similarly, adrenal masses can be evaluated with multiphase imaging including an unenhanced CT, portal venous phase and a 10 minute delay CT which allows for evaluation and calculation of the enhancement and washout characteristics aiding in distinguishing benign adrenal adenomas from other adrenal masses.

Outside of the evaluation of masses, delayed phase images can be used in the evaluation of active vascular extravasation in trauma patients, vascular malformations, and aneurysm disruption.

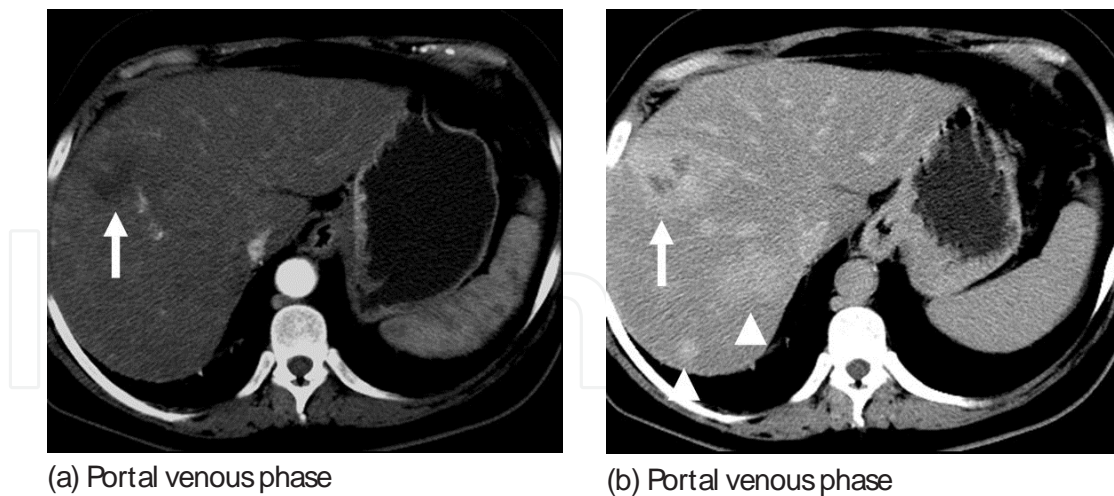

Figure 5. Selected images from CT performed using a Cholangiocarcinoma specific protocol. 5a is a portal venous phase image demonstrating a single low attenuation mass which does not appear to enhance. 5b is a 15 minute delayed image which demonstrates delayed enhancement of the liver mass (arrow) characteristic of Cholangiocarcinoma. Several other enhancing masses (arrowheads) are also seen which were not evident on the portal venous phase images.

4. Organ specific considerations

4.1. Hepatic masses

When evaluating hepatic masses, it can be advantageous to have both late arterial and portal venous phase images (biphasic imaging, figure 4) since some tumors enhance briskly during the arterial phase (hepatocellular carcinoma, hepatic adenoma, follicular nodular hyperplasia (FNH), and hypervascular metastasis), but may be occult or difficult to characterize on portal venous phase imaging alone (figure 6). However, it should be stressed that the addition of late arterial phase images is only indicated if one of these tumors is suspected, or if there is a need for further characterization of a hepatic mass, since the large majority of patients will not benefit from the addition of this phase. In addition, if there is a need to definitively characterize a hepatic mass, MRI is generally more sensitive and specific, with no associated radiation dose.

4.2. Renal masses

Detection and characterization of renal parenchymal masses is a frequent indication for CT. An initial noncontrast CT is important for detecting calcium or fat in a lesion, and to provide baseline attenuation of any renal masses. Following noncontrast scanning, intravenous contrast is injected and a corticomedullary phase is obtained at approximately 70 seconds (figure 7a, 7b). The corticomedullary phase is characterized by enhancement of the renal cortex as well as the renal vasculature. This phase is valuable in the evaluation of benign renal variants, lymphadenopathy and vasculature, however certain medullary renal masses may not be visible during this phase due to minimal enhancement of the medulla and collecting

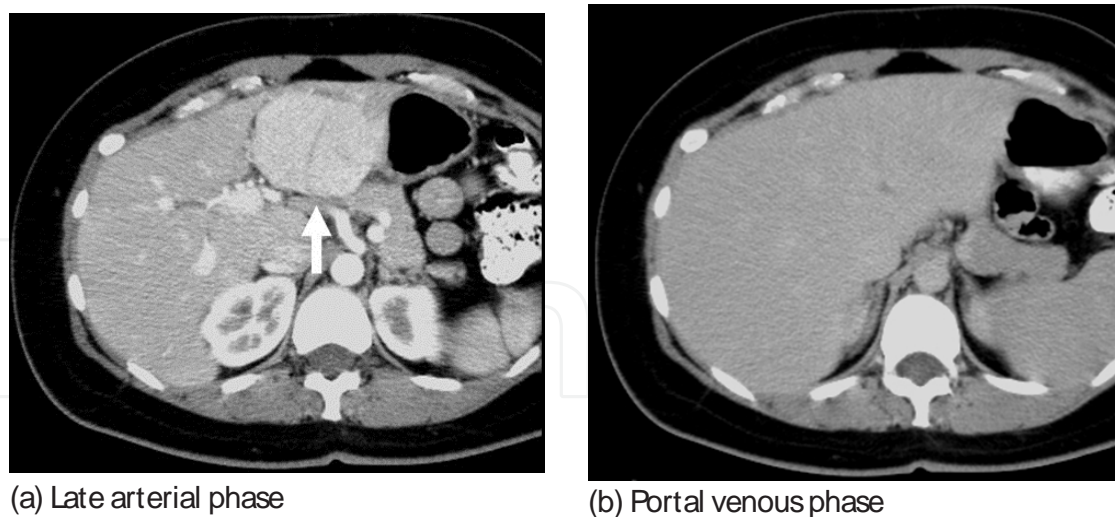

Figure 6. Selected images from a biphasic CT of Focal Nodular Hyperplasia in the left hepatic lobe (arrow). These masses have characteristic early arterial enhancement (6a) with contrast wash out on the portal venous phase images (6b) from the mass making these lesions difficult to identify on portal venous phase images alone.

system. The parenchymal phase is obtained approximately 100-200 seconds after the injection of contrast material (figure 7c). Parenchymal phase imaging demonstrates continued enhancement of the cortex, enhancement of the medulla, and various levels of contrast material in the collecting system. The parenchymal phase is highly important for the detection and characterization of renal masses, parenchymal abnormalities, and the renal collecting system. [21] This method of imaging does not evaluate for abnormalities of the collecting system.

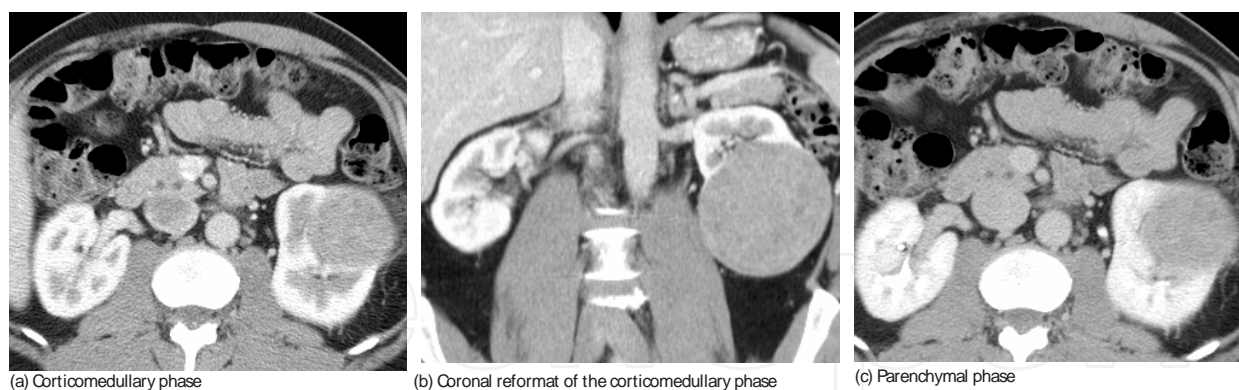

Figure 7. Selected images from a renal mass specific protocol CT. Corticomedullary phase (axial 7a) demonstrates peripheral enhancement of the renal cortex with minimal opacification of the renal medulla. There is a large renal cell carcinoma in the right kidney which can be differentiated from the normal renal parenchyma by the heterogeneous and differential enhancement. The renal artery and vein are opacified in this phase as well. The collecting system is not opacified (coronal reformat 7b). In the parenchymal phase, the renal cortex and the medulla are enhancing. The renal cell carcinoma in the left kidney is not as well defined when compared to the corticomedullary phase images, but is actually slightly more conspicuous. There is some contrast noted within the collecting system during this phase (7c).

Common renal masses can occasionally be differentiated from each other using this imaging technique. Renal cell carcinomas and oncocytomas typically demonstrate intense heterogeneous

ous enhancement on the parenchymal phase images and cannot be reliably differentiated from each other but can be distinguished from other renal masses. Angiomyolipomas (AML's) also demonstrate intense contrast enhancement but characteristically contain macroscopic fat which can be detected on the noncontrast images, and can help to differentiate AML's from renal cell carcinomas and oncocytomas. Renal lymphoma on the other hand, will often have decreased enhancement when compared to the renal parenchyma on the parenchymal phase images.

4.3. CT urography

CT urography (CTU) is commonly used in the evaluation of hematuria, and specifically tailored to image the renal collecting system, ureters and bladder in addition to the renal parenchyma. Initial imaging includes a noncontrast phase to detect renal calculi as a source of hematuria. Note that dual energy CT may eventually allow the noncontrast phase to be eliminated. Contrast enhancement techniques for CTU vary from institution to institution. A common technique used at our institution and others is a double bolus, single phase imaging algorithm. This technique is a hybrid contrast injection strategy that results in opacification of the renal parenchyma (parenchymal phase, figure 8a) and the collecting system, ureters, and bladder (excretory phase, figure 8b and 8c). At our institution, a small contrast bolus is administered initially, followed 10 minutes later with a larger bolus that is imaged in the corticomedullary phase. This ensures that contrast is being excreted by the kidneys and thus the collecting system is opacified (excretory phase) from the initial injection, and that the renal parenchyma is enhancing as well from the second injection (parenchymal phase). At the conclusion of the urography protocol, we also perform a scout image in the supine and prone position to allow a global evaluation of the collecting system. Excretory phase imaging allows for not only evaluation of the ureteral lumen, but also periureteral abnormalities including external masses and lymphadenopathy. [22]

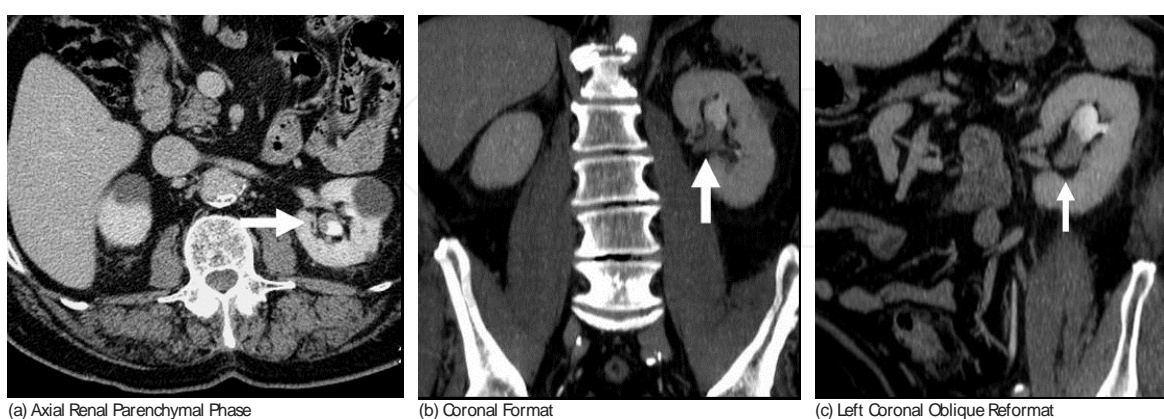

Figure 8. Selected images from a CT Urography protocol CT. 8a is an axial CT image from the renal parenchymal phase. There is a mildly enhancing soft tissue mass in the left renal pelvis (arrow) consistent with a transitional cell carcinoma. Figure 8b (coronal reformats) and 8c (left oblique coronal reformats) demonstrate the double bolus technique of CT Urography. These images confirm soft tissue mass (arrows) in the renal pelvis with contrast excretion into the collecting system (arrowheads).

4.4. Pancreatic masses

Pancreatic masses are often evaluated using both an early arterial (to evaluate for vascular involvement and thus resectability, figure 9a) and a later “pancreatic” phase (which optimizes pancreatic parenchymal enhancement and thus is best at differentiating pancreatic tumors from pancreatic parenchyma, figure 9b). Pancreatic adenocarcinoma typically is hypoenhancing when compared to the surrounding parenchyma. Most other common pancreatic tumors are hypervascular with avid enhancement (such as pancreatic neuroendocrine tumors) and appear brighter than the surrounding pancreatic parenchyma after the injection of intravenous contrast material.

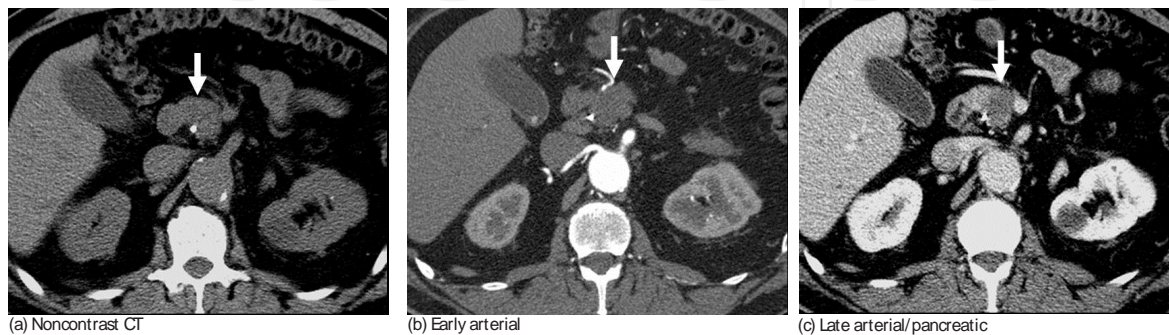

Figure 9. Selected images from a pancreatic protocol. 9a is a noncontrast CT image demonstrating subtle fullness in the region of the pancreatic neck (arrow). 9b is a CT image performed during the early arterial phase during which there is opacification of the arterial structure with subtle fullness in the pancreatic neck (arrow). The pancreas is not enhancing during this phase. 9c was performed in a late arterial/pancreatic phase demonstrating normal enhancement of the pancreas (arrowhead) with a hypoenhancing mass (arrow) in the pancreatic neck. The pancreatic mass is more visible during this phase.

4.5. Incidental findings

CT imaging should be performed to evaluate the specific clinical question, however incidental findings are noted in approximately 5-16 % of patients scanned for an unrelated reasons. [23, 24] It is not acceptable practice to anticipate the possibility of incidental lesions given their low incidence and prospectively add additional phases to routine protocols. Unfortunately, several recent surveys demonstrated that this practice is more common than might be anticipated, and contributes to unnecessary medical radiation exposure to a large population of patients. [16] Even more egregious is the fact that many of these findings could potentially be more accurately evaluated with other non-radiation imaging modalities such as MRI or ultrasound.

Although the management of incidental findings is not the focus of this chapter, some of these findings will require complete characterization with further CT phases such as arterial phase (certain liver tumors) or delayed images (adrenal lesions). Management of incidental findings has been controversial since they are relatively common, especially in the elderly, and more CT scanning may be required for further characterization of what is frequently a benign finding. In an effort to provide guidance on which incidental findings should be appropriately further evaluated and what the appropriate imaging modality should be, the ACR published a white paper on management of incidental findings detected at CT of the abdomen in 2010. [25]

5. Conclusion

Multiphase CT examinations are very important for the detection and characterization of certain clinical conditions, but should not be generalized for every patient undergoing CT of the abdomen and pelvis. A recent survey demonstrated that many physicians are routinely performing multiphase CT for the majority of patients in an attempt to prospectively characterize potential lesions detected during the scan. However, unindicated multiphase CT examinations are an important source of medical radiation that does not contribute to the care of patients. Adherence to published standards such as the ACR Appropriateness Criteria can both decrease medical radiation and optimize imaging for the specific clinical indication.

Abbreviations

1. CT (computed tomography)
2. kVp (Kilovoltage)
3. ma (Milliamperes)
4. CTA (Computed Tomography Angiography)
5. CTU (Computed Tomography Urography)
6. MRI (Magnetic Resonance Imaging)
7. ACR (American College of Radiology)

Author details

Kristie M. Guite, J. Louis Hinshaw* and Fred T. Lee Jr.

*Address all correspondence to: jhinshaw@uwhealth.org

Department of Radiology, University of Wisconsin, Madison, WI, USA

References

- [1] Gazelle, Scott G, Halpern, et al. Utilization of Diagnostic Medical Imaging: Comparison of Radiologist Referral versus Same-Specialty Referral. *Radiology*, 2007;245(2): 517-522.

- [2] Brenner, DJ, Hall EJ. Computed Tomography – An Increasing Source of Radiation Exposure. *NEJM*, 2007;357:2277-2284.
- [3] Mettler FA Jr, Wiest PW, Locken JA, Kelsey CA. CT Scanning : Pattern of Use and Dose. *Journal of Radiological Protection*, 2000;204:353 -359.
- [4] Brix G, Nissen-Meyer S, Lechel U, et al. Radiation exposures of Cancer Patients from Medical X-rays: How Relevant are they for Individual Patients and Population Exposure? *European Journal of Radiology*, 2009;72(2):342-347.
- [5] Pierce DA, Preston, DL. Radiation-Related Cancer Risks at Low Doses Among Atomic Bomb Survivors. *Radiat Res*, 2000;154:178-186.
- [6] Pierce DA, Shimizu Y, Preston DL, Vaeth M., Mabuchi K. Studies of the Mortality of Atomic Bomb Survivors. Report 12, Part I. Cancer- 1950-1990. *Radiation Res*, 1996;146:1-27.
- [7] Muirhead CR. Studies on the Hiroshima and Nagasaki Survivors, and Their Use in Estimating Radiation Risks. *Radiation Protection Dosimetry*, 2003;104:331-335.
- [8] Mezerich R. Are CT Scans Carcinogenic? *American College of Radiology*, 2008:691-693.
- [9] Cardis E, Vrijheid M, Blettner M, et al. Risk of Cancer After Low Doses of Ionizing Radiation: Retrospective Cohort Study in 15 Countries. *BMJ*, 2005; 331-377.
- [10] Little MP, Wakeford R, Tawn JE, Bouffler SD, Berrington de Gonzalez A. Risks Associated with Low Doses and Low Dose rates of Ionizing radiation: Why Linearity May be (Almost) the Best We Can Do. *Radiology*, 2009;251(1):6-12.
- [11] Committee on the Biological Effects of Ionizing Radiation. Health Effects of Exposure to Low Levels of Ionizing Radiation. Washington, DC: National academy Press, 1990.
- [12] ICRP. 1990 Recommendations of the International Commission on Radiological Protection. ICRP Publication no 60. Oxford, UK: Pergamon, 1991.
- [13] Tack D, De Maertelaer V, Gevenois PA. Dose Reduction in Multidetector CT Using Attenuation-Based Online Tube Current Modulation. *American Journal of Roentgenology*, 2003;181:331-334.
- [14] Paterson A, Frush D, Donnelly LF. Helical CT of the Body : Are Settings Adjusted for Pediatric Patients? *American Journal of Radiology*, 2001;176: 297-301.
- [15] Greess H, Nomayr A, Wolf H, Baum U, et al. Dose Reduction in CT Examinations of Children by an attenuation-based on-line modulation of tube current (CARE dose). *European Radiology*, 2002;12:1571-1576.
- [16] Guite, KM, Hinshaw, JL, Ranallo, FN, Lindstrom, MJ, Lee, FT. Ionizing Radiation in Abdominal Computed Tomography: Unindicated Multiphase Scans are an Important Source of Medically Unnecessary Exposure. *JACR* 2011;8:756-761.
- [17] ACR Appropriateness Criteria 2008. Available at: <http://acr.org/acr>.

- [18] Royal College of Radiologists. Making the best use of clinical radiology services: referral guidelines. 6th ed. London: Royal College of Radiologists; 2007.
- [19] Boland GW, Hahn PF, Pena C, Mueller PR. Adrenal masses: characterization with delayed contrast-enhanced CT. *Radiology* 1997; 202:693-696.
- [20] Lacomis JM, Baron RL, Oliver JH 3rd, Nalesnik MA, Federle MP. Cholangiocarcinoma: delayed CT contrast enhancement patterns. 1997;;203(1):98-104.
- [21] Szolar DH, Kammerhuber F, Altzieber S, et al. Multiphasic helical CT of the kidney: increased conspicuity for detection and characterization of small (<3 cm) renal masses. *Radiology* 1997; 201:211-217
- [22] Caoili EM, Inampudi P, Cohan RH, et al. MDCTU of upper tract uroepithelial malignancy. *Am J Roentgenol* 2003; 180:71.
- [23] Pickhardt PJ, Hanson ME, Vanness DJ, et al. Unsuspected extracolonic findings at screening CT colonography: clinical and economic impact. *Radiology* 2008;249:151-9.
- [24] Hassan C, Pickhardt PJ, Laghi A, et al. Computed tomographic colonography to screen for colorectal cancer, extracolonic cancer, and aortic aneurysm: model simulation with cost-effectiveness analysis. *Arch Intern Med* 2008;168:696-705.
- [25] Berland LL, Silverman SG, Gore RM, Mayo-Smith WW, Megibow AJ, Yee J, Brink JA, Baker ME, Federle MP, Foley WD, Francis IR, Herts BR, Israel GM, Krinsky G, Platt JF, Shuman WP, Taylor AJ. Managing Incidental Findings on Abdominal CT: White Paper of the ACR Incidental Findings Committee. *J Am Coll Radiol* 2010;7:754-773.