

We are IntechOpen, the world's leading publisher of Open Access books Built by scientists, for scientists

6,900

Open access books available

185,000

International authors and editors

200M

Downloads

Our authors are among the

154

Countries delivered to

TOP 1%

most cited scientists

12.2%

Contributors from top 500 universities



WEB OF SCIENCE™

Selection of our books indexed in the Book Citation Index
in Web of Science™ Core Collection (BKCI)

Interested in publishing with us?
Contact book.department@intechopen.com

Numbers displayed above are based on latest data collected.
For more information visit www.intechopen.com



Myofibrillar Myopathies and the Z-Disk Associated Proteins

Avnika Ruparelia, Raquel Vaz and Robert Bryson-Richardson

Additional information is available at the end of the chapter

<http://dx.doi.org/10.5772/50110>

1. Introduction

Myofibrillar myopathies (MFMs) are typically autosomal dominant myopathies with late onset progressive muscle weakness and symptoms initially evident in the distal muscle groups. However, there is a significant variability in the presentation of these diseases, with the age of onset ranging from infantile to late seventies; the involvement of the heart, respiratory muscles, distal or proximal muscle groups; and severity covering the full spectrum from mild muscle weakness to premature lethality. Several myopathies were identified with symptoms within this broad spectrum and the recognition of a common pathology allowed the grouping of these diseases under a single term, MFM [1]. Problems in the classification of these disorders still exist, partially due to the wide spectrum of clinical presentation and the lack of detailed analysis of biopsy samples to identify the defining features of MFM.

The defining features of MFM, identified using histological stains and electron microscopy, are the dissolution of muscle fibres and the formation of protein aggregates. Common pathological features of MFM include presence of amorphous, granular, filamentous or hyaline deposits, interstitial fibrosis, fatty infiltration, centrally located nuclei indicative of regeneration, necrosis and muscle degeneration. Displaced membranous organelles are also evident, either in the cytoplasm or within autophagic vacuoles. Affected areas of the cells are frequently devoid of oxidative enzymatic activity and mitochondria can be abnormally shaped and positioned [2-5]. Characterization of the protein aggregates using immunohistochemistry reveals the presence of a wide range of sarcomeric, extracellular, and ubiquitously expressed proteins including Myotilin, Desmin, α B-Crystallin, Filamin C, BAG3, ZASP, Actin, Titin, Myosin, Xin, Dystrophin, sarcoglycans, Plectin, Delsolin, Ubiquitin, Neural cell adhesion modulator, Gelsolin, Syncoilin, Synemin, TAR DNA-binding protein 43, Heat-shock protein 27, and DNAJB2 [6]. Interestingly, α -Actinin, which

is the primary Z-disk crosslinker and is associated with many of the Z-disk proteins mutated in MFM, is not detected in these protein aggregates [6,7].

The Z-disk provides an important structural linkage in the transmission of tension and contractile forces along the muscle fibre and has a role in sensing of muscle activity and signal transduction. In line with the identification of the Z-disk as the primary site affected in these myopathies the identification of MFM causing mutations has revealed a very strong association with the Z-disk, with all of the proteins affected being localised to this structure. Mutations have been identified in the intermediate filament (IF) protein Desmin [8], the chaperone α B-Crystallin [9], the structural protein Myotilin [10], the α -Actinin binding protein ZASP [11], the actin binding protein Filamin C [12], and the co-chaperone BAG3 [13]. Based on the Mayo Clinic MFM cohort, 14% of MFMs are due to mutations in ZASP, 13% due to Myotilin mutations, 8% Desmin mutations, 5% α B-Crystallin mutations, 4% BAG3 mutations, and 4% due to mutations in Filamin C, with the genetic basis of more than 50% of MFM cases remaining unknown [14].

Whilst subtle differences in morphology and histochemical staining are found to be associated with certain MFM subtypes [3], they are not reliable in identifying the genetic cause of MFM. Ultrastructural studies on the other hand have been shown to be more informative in identifying the subtype of MFM, although repetition with large sample sizes is required to determine the reliability of ultrastructure studies is directing diagnosis [15].

Mutations in any of the identified MFM genes can also result in other forms of myopathy including dilated cardiomyopathy (DCM), restrictive cardiomyopathy (RCM), distal myopathy, spheroid body myopathy (SBM), and limb-girdle muscular dystrophy (LGMD). Whilst mutations can result in different myopathies, within the cases of MFM there is a remarkable consistency in the phenotype regardless of the gene mutated. This unifying pathological presentation suggests a common mechanism of pathology, although the functions of the MFM proteins and how their mutation results in disease are not fully understood. Determination of the mechanism by which these mutation result in disease will not only be important for the development of therapies for these conditions but will also provide insight into the role of these proteins in the muscle and the many functions of the Z-disk. We present an analysis of the literature surrounding each of these proteins and how their mutations result in disease and discuss the implications for MFM and Z-disk function.

2. Desmin and desminopathies

Desmin, named from the word 'desmos' which means 'link' is a small, 53KDa, IF protein found in skeletal, smooth [16], and cardiac [17] muscle cells. In mature skeletal muscle, Desmin along with other Desmin-binding molecules such as Plectin, links adjacent myofibrils at the Z-disk and binds them to the sarcolemma at the costameric level [18]. Desmin localisation to the intermediate filament, Z-disk, and costamere provides a cytoskeletal network that links the contractile apparatus to the cell membrane and other structural elements of the cell, which is critical for maintaining the integrity of the cell, ensuring force transmission and providing with a pathway for signalling. In order to form a fully functional IF network Desmin connects

with different cell structures from the cell membrane to the nuclear envelope. Therefore Desmin interacts with a range of different muscle, non-muscle, and nuclear proteins. At the Z-disk, it interacts with α B-Crystallin (CRYAB) [19] and Nebulin [20,21]. At the periphery of the Z-disk, costameres, nucleus, and neuromuscular junctions Desmin interacts with Vimentin, Synemin [22], Paranemin [23], Desmulin [24], Lamin [25], Plectin [26], Nestin [27], spectrins [28], and Ankyrin [29]. Deficiency in Desmin not only results in disturbance to the structure of the sarcomere, but also results in striking changes to the cellular morphology, which may have direct implications for muscle function. Desmin knockout mice show abnormal mitochondrial localization, accompanied by an increase in number and size, a rounded shape and distorted membranes, often showing granules and even mineralised bodies [30].

Structurally, Desmin is made up of three domains; an N-terminal head domain, a highly conserved central α -helical core, and a C-terminal tail domain (Figure 1). The central α -helical core, a region responsible for Desmin assembly into IF, is made up of four consecutive helical segments, 1A, 1B, 2A and 2B, which are linked by short non helical linkers [31,32]. These helical domains are made of tandem repeats of a specific seven amino acid sequence that contains the biochemical properties that allow the proper coiling of the protein. Additionally, the 2B helical domain contains a four amino acid insertion, known as the ‘stutter’, critical for Desmin assembly and conserved between many IF proteins [33,34]. Of the 50 Desmin mutations reported so far that result in severe skeletal and/or cardiac muscle defects the majority affect the coiled domains, five affect the head domain and eleven affect the tail domain (Figure 1). Interestingly, no mutations in domain 2A have been reported to date and more than 50% of reported Desmin mutations are in the 2B domain [35]. Although a correlation between the domain mutated and the clinical features of the patients/carriers has been suggested (reviewed in [35]), when the clinical features are analysed in more detail the only correlation that appears to be maintained is the predominance of skeletal muscle defects in patients with mutations in the 2B domain (Table 1 and Table 2).

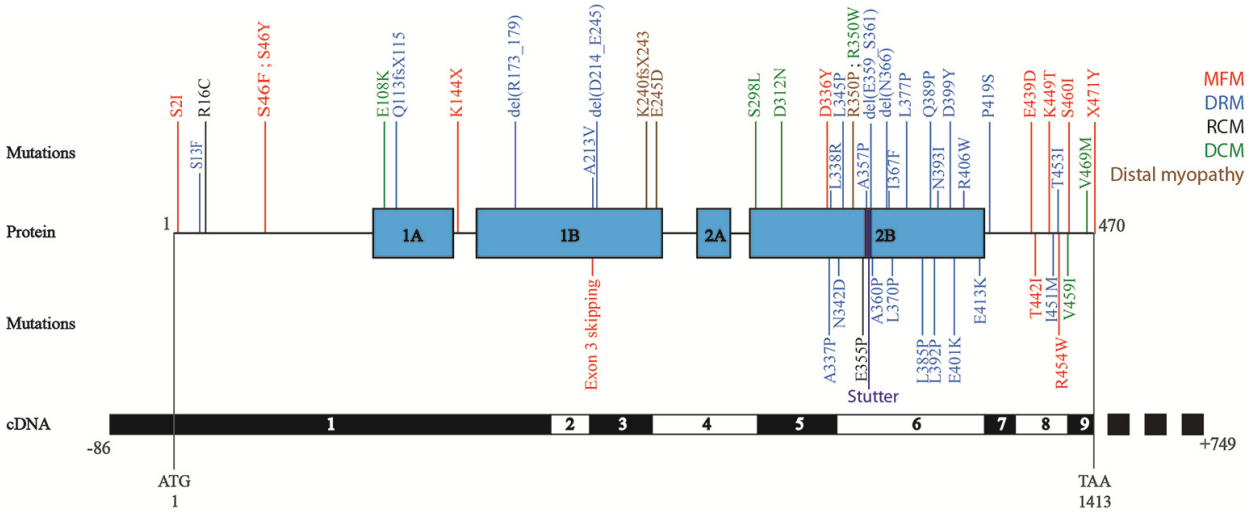

Figure 1. Schematic representation of Desmin domains and mutations.

Mutations are coloured accordingly to the disease classification. Note that 3'UTR is not drawn to scale. Mutations are coloured accordingly to the disease classification. Note that 3'UTR is not drawn to scale.

Mutation	Age of onset / Initial symptoms	Clinical and pathological features; other studies	Ref
c.5G>T S2I	? Skel	Skel: MW. Pathology: abnormal myofibre size. Other studies: <i>in vitro</i> assembly assays showed assembly into a wider IF network; SW13 and MEF cells form a normal IF network.	[36,37]
c.137C>T S46F	?	Skel: MW. Pathological studies: abnormal myofibre size. Other studies: <i>in vitro</i> assembly assays showed IF assembly into wider filaments; SW13 cells form aggregates but MEF cells form a normal IF network.	[36,37]
c.137C>A S46Y	?	Skel: MW. Pathology: abnormal myofibre size. Other studies: <i>in vitro</i> assembly assays showed assembly into wider IF filaments; SW13 cells show aggregate formation but MEF cells form a normal IF network.	[36,37]
c.430A>T K144X	37 Card	Card: DCM; AVB.	[38]
c.640-2A>C ? (exon 3 skipping)	26-32 Card	Card: AVB that required pacemaker insertion.	[38]
c.1006G>T D336Y	37 Card	Card: DCM; AVB; pacemaker insertion.	[38]
c.1315G>A E439D	51 Card	Card: atrial fibrillation.	[38]
c.1325C>T T442I	27-35 Skel	Skel: MW and wasting leading to wheelchair dependence; MA. Card: atrial fibrillation and arrhythmia that required pacemaker insertion; fatal heart failure in some cases. Pathology: fibre splitting; internally located nuclei; Desmin-positive aggregates and vacuoles in myofibres. Other studies: <i>in vitro</i> assembly studies showed normal IF; SW13 and C2C12 cells form normal IF network.	[39]
c.1346A>C K449Tx	14 Skel	Skel: MW. Pathology: abnormal myofibre size. Other studies: <i>in vitro</i> assembly studies show normal filament formation; SW13 and C2C12 cells form normal IF network.	[36,39]
c.1360C>T R454W (+ Myotilin mutation)	15 Card	Skel: slowly progressive MW. Card: HCM that required Card transplantation. Pathology: Desmin-positive aggregates within myofibres. Other studies: <i>in vitro</i> assembly studies showed formation of short and irregular filamentous structures and aggregates; SW13 cells show aggregate formation and C2C12 form normal IF.	[39,40]
c.1379G>T S460I	29 Card	Skel: progressive MW and wasting. Card: AVB that required pacemaker implantation. Pathology: abnormal myofibre size; occasional split and regenerating fibres; vacuoles and Desmin-positive aggregates. Other studies: <i>in vitro</i> assembly studies showed normal filament formation; SW13 cells show aggregate formation but C2C12 form normal IF.	[39]
c.1413A>C X471Y	35 Card	Card: AVB that required pacemaker implantation.	[38]

'Other studies' describes results from animal models and *in vitro* systems. Skel: Skeletal muscle; Card: cardiac muscle; MW: muscle weakness; MA: muscle atrophy; DCM: dilated cardiomyopathy; HCM: hypertrophic cardiomyopathy; AVB: atrioventricular block; SW13 cells: human carcinoma cells; MEF cells: mouse embryonic fibroblasts; C2C12 cells: mouse myoblast/satellite cells.

Table 1. Description of clinical and pathological features of MFM caused by Desmin mutations.

Mutation		Classification	Ref
c.38C>T	S13F	DRM	[37,41-43]
c.46C>T*	R16C	RCM	[37,44]
c.322G>A	E108K	DCM	[45]
c.338A_339Gdel	Q113fsX115	DRM	[46]
c.517_537del*	del(R173_179)	DRM	[47,48]
c.638C>T (+ α -glucosidase mutation)	A213V	DRM	[49,50]
c.639-1G>A + c.735+2A>G	del(D214_E245)	DRM	[44,51-53]
c.719dupA	K240fsX243	distal myopathy	[54]
c.735G>C/T	E245D	distal myopathy	[49,53,55]
c.893C>T	S298L	DCM	[45]
c.934G>A	D312N	DCM	[45]
c.1009G>C	A337P	DCM	[49,50,52,56,57]
c.1013T>G	L338R	DRM	[50]
c.1024A>G	N342D	DRM	[43,49,52]
c.1034T>C	L345P	DRM	[8,49,58,59]
c.1049G>C	R350P	distal myopathy and CM	[60]
c.1048C>T	R350W	DCM	[45]
c.1064C>G	E355P	DRM	[61]
c.1069G>C	A357P	DRM	[49,62]
c.1075_1083del	del(E359_S361)	DRM	[63]
c.1078G>C*	A360P	DRM	[49,52,56]
c.1097_1099del	del(N366)	DRM	[63,64]
c.1099A>T	I367F	DRM	[65]
c.1109T>C	L370P	DRM	[49,62,66]
c.1130T>C	L377P	DRM	[67]
c.1154T>C	L385P	DRM	[49,68]
c.1166A>C	Q389P	DRM	[49,69]
c.1175T>C	L392P	DRM	[65]
c.1178A>T*	N393I*	DRM	[49,50,52,56]
c.1195G>T	D399Y	DRM	[49,50]
c.1201G>A	E401K	DRM	[50]
c.1216C>T	R406W	DRM	[44,49,52,65,69,70]
c.1237G>A	E413K	DRM	[39,49,71]
c.1255C>T	P419S	DRM	[65]
c.1353C>G	I451M	DRM	[52,72-74]
c.1358C>T	T453I	DRM	[44]
c.1375G>A	V459I	DCM	[45]
c.1405G>A	V469M	DCM	[37,41-43]

All disorders are dominantly inherited unless otherwise indicated.*: autosomal recessive inheritance; DRM: Desmin-related myopathy; DCM: dilated cardiomyopathy; CM: cardiomyopathy; RCM restrictive cardiomyopathy.

Table 2. Human myopathies caused by Desmin mutations excluding MFM.

Mutations in Desmin result in many different myopathies (Table 1 and Table 2). Desmin-related myopathies (DRM) is a term that has been used to describe myopathies due to mutations in Desmin and CRYAB including MFMs, here we only use it to refer to those caused by Desmin mutations. In addition to the broad spectrum of DRM, Desmin mutations have also been classified as MFM, distal myopathy, DCM, and RCM (see Table 1 and Table 2). Some of the DRMs may be examples of MFM but without further information it is not

possible to re-classify them as MFMs. There is significant cardiac involvement in many Desmin myopathies and in some cases individuals with the same mutation may initially present with cardiac or skeletal muscle symptoms suggesting there is significant phenotypic variability and the possibility of modifiers of the Desmin myopathies. For example, the I451M mutation has been reported in a case of familial DCM without skeletal muscle phenotypes [72] and in individuals with skeletal myopathy without any evident cardiac defect [74]. Furthermore, the mutation was not fully penetrant in the family with DCM [72]. Potential modifiers include α -Glucosidase, with a single individual identified as a compound heterozygote for α -Glucosidase missense mutations and heterozygous for the Desmin A213V mutation displaying progressive muscle weakness not evident in related individuals carrying A213V alone [50], and Lamin A, as identified in an individual with Emery Dreifuss muscular dystrophy due to heterozygous Lamin A and Desmin V469M mutations [75].

Mutations in Desmin may also affect its capability to interact with its binding partners. Indeed, analysis of mutant protein E245D using solid phase binding assays showed that it binds to Nebulin with increased affinity, reducing Nebulin at the Z-disk, and is more prone to aggregate formation [76]. This interferes with Nebulin's ability to regulate the thin filament and results in disease [76]. Furthermore, the targeted mutation K190A, not yet observed in disease, shows decreased affinity for Nebulin resulting in decreased targeting of Nebulin to the Z-disk, its accumulation in aggregates in both skeletal and cardiac muscle, and narrower Actin bundles. It was therefore hypothesised that the lack of functional Desmin prevents Nebulin from stabilising Actin thin filaments thereby resulting in collapse of the contractile apparatus [21].

To study the role of Desmin in muscle function two independent knockout mice lines were created [77,78]. Both lines develop normally, are viable and fertile, with no defects in myogenesis. However, they present postnatal multisystem disorder, decreased myofibril alignment, defects in nuclear and mitochondrial positioning within the cell, and severe cardiac degeneration [77-81]. Muscle of *Desmin* knockout mice was also found to be more susceptible to damage following contraction [82]. These studies show that the absence of Desmin does not impair muscle formation or animal viability however, it is important for muscle function and integrity. In addition to the abnormal localisation of mitochondria described in the knockout mouse [81], Desmin mutations, such as K240fsX243, R350P, and E413K, can result in abnormal localisation and function of the mitochondria resulting in a deficiency in oxygen metabolism which impairs muscle function and may contribute to muscle degeneration [49,54,71].

It has been extensively suggested that Desmin may be essential in lateral force transmission by connecting adjacent sarcomeres, and even neighbouring myofibres, by costamere-extracellular matrix (ECM) binding. Therefore, Desmin mutations may impair its ability to respond to applied strain. Studies on Desmin with tail domain mutations in which the filament assembly is normal in both *in vitro* cell cultures and in transfected cells showed altered flexibility, with significantly increased stiffness compared to wildtype IF. This altered intrinsic properties of IF is hypothesised to prevent Desmin from responding to

excess strain thereby resulting in muscle pathology [40]. This is also supported by the del(Arg173-Glu179) knock-in mouse. Detailed analysis of the myocardium of these mice revealed the presence of aggregates containing Desmin and other muscle proteins, characteristic of desminopathies, which disturbed overall IF structure and compromised myocardium function both during baseline conditions and during maximal adrenergic stimulation [83].

The analysis of filament formation *in vitro* has identified a clear mechanism by which Desmin mutations may disrupt its assembly into filaments. However, it is still not clear which of the many roles of the IF contribute to pathology in desminopathies. The association of Z-disk proteins with MFM may suggest that it is the role of the IF at the Z-disk that is most relevant to these conditions but mitochondrial organisation and tethering of the myofibrils to the sarcolemma have clear links to muscle function and maintenance. The emerging application of whole genome and exome sequencing to mutation detection may improve identification of modifiers of pathology providing an alternative route to examine Desmin function, explain the phenotypic variations observed, and develop areas of potential therapy.

3. α B-crystallin and α B-crystallinopathies

To date 15 mutations in CRYAB have been reported. CRYAB belongs to the small Heat shock family of proteins (sHSP). It interacts with α A-Crystallin (CRYAA) via non-covalent bonds to form large heterogeneous macromolecular complexes [19]. Both CRYAA and CRYAB are found in high levels in the lens tissue of the eye where they are involved in maintaining lens transparency and refractive index [84]. CRYAB is also found in significant amounts in non-lenticular tissues such as skeletal and cardiac muscle, the kidney, and the brain [85-87]. In skeletal muscle CRYAB expression is highest in the oxidative slow twitch muscle and lowest in the glycolytic fast muscle [85,88]. In skeletal and cardiac muscle CRYAB is localised to the Z-disk [89] where it interacts with the I-band protein Actin [19] and various IF proteins including Desmin [19], Vimentin [90], and Glial fibrillary acidic protein (GFAP) [91].

The N-terminal globular domain and the highly conserved C-terminal ' α -crystallin domain' (ACD; Figure 2) of CRYAB are critical for its chaperone-like function [92-94] and dimerisation [95]. CRYAB prevents stress induced aggregation of various proteins including β - and γ -Crystallins [93,93], Desmin [19], Vimentin [90], and GFAP [91]. Following stressful conditions such as osmotic stress, metal toxicity [96], serum starvation, hypertonic stress, and heat shock [90] CRYAB expression is up-regulated and recruited to the IF to remodel the IF network [90]. Mutations in CRYAB have been shown to interfere with both its dimerisation and chaperone functions. Resolution of the crystal structure of the MFM causing R120G mutant protein showed a disruption to its tertiary structure predicted to interfere with its dimerisation and result in the formation of large soluble oligomers [97]. Moreover, the ACD domain of mutant CRYAB adopts an irregular structure, which decreases its chaperone function, makes it unstable and promotes its aggregation [98-100].

The mutant CRYAB has also been shown to have a higher dissociation constant, which prevents its dissociation from Desmin [101] resulting in Desmin containing aggregates as seen in MFM [100,101]. Therefore, alterations in the structure of CRYAB, its inability to perform its chaperone functions, and disruption of its interaction with its binding partners all contribute to disease pathology. In contrast to other MFM genes there does appear to be some correlation between genotype and phenotype with mutations in exon one resulting in isolated cataracts whilst exon three mutations can result in cataracts [102-107], MFM [108-110], distal myopathy [111], and/or CM [112,113], with two mutations resulting in both cataract formation and muscle failure [114,115] (Table 3).

Following contraction CRYAB is phosphorylated and translocates from the cytoplasm to the Z-disk which is thought to allow CRYAB mediated repair or protection of the Z-disk [125]. Recently, a rare case of infantile onset MFM was identified due to a homozygous frameshift mutation, S115fsX14, resulting in muscle stiffness [110]. The authors suggest the mutation results in a loss of contraction stimulated translocation to the Z-disk and consequent reduction in muscle repair. CRYAB has also been implicated in indirectly preventing apoptosis and autophagy, inhibiting Caspase 3 mediated [126], Ras induced [127], and Bcl-2 mediated apoptosis [128]. It is therefore not surprising that CRYAB deficiency results in decreased cell viability and an increase in apoptosis in CRYAB knock-out mouse [129] and in patients suffering with CRYAB mutations [108]. In basal breast cancer CRYAB behaves as an oncoprotein [130] and in highly migratory glioma cells prevents apoptosis [131] making it a potential target in cancer therapy. Up-regulation of CRYAB may be part of a general protective mechanism since CRYAB is up-regulated in various pathological conditions such as cardiac ischemia [132], multiple sclerosis [133], Alzheimer's [134], and other neurodegenerative disorders [84].

Wildtype CRYAB has the capability to bind to mutant protein to prevent its aggregation. For example, transfection of the MFM causing R120G mutant CRYAB into PtK2 cells results in the formation of aggregates but co-transfection with wildtype CRYAB, or the chaperone molecule Hsp27, results in a significant decrease in the amount of insoluble R120G CRYAB present in the cell and the frequency of aggregate formation [135]. Recently the BAG3 co-chaperone protein has also been shown to co-oligomerise with mutant CRYAB to suppress its aggregation and toxicity [136]. This does highlight that stimulating an increase in wildtype CRYAB, Hsp27, or BAG3 may be sufficient to prevent the formation of protein aggregates.

The observation that there is a 10 fold increase in CRYAB expression in differentiating and proliferating myoblasts [137,138] suggests that CRYAB may play a role in regulating myogenesis. CRYAB has been shown to decrease the synthesis, and increase the degradation, of MyoD, a myogenic regulatory factor that specifies cell lineage, resulting in delayed differentiation. Additionally, up-regulation of CRYAB in muscle cells results in sustained expression of cell cycle markers such as Cyclin D1 indicating cells were more proliferative [139]. Therefore, CRYAB can influence myogenesis by altering MyoD levels and cell cycle exit. Despite the potential for CRYAB to regulate muscle differentiation CRYAB knockout mice have normal muscle at birth but present with severe muscular dystrophy by week 40 suggesting CRYAB is not critical for muscle development but is essential for muscle function [129].

Mutation	Age of onset / Initial symptoms	Clinical and pathological features; other studies	Ref.
c.61delA* S21fcX44	Birth-11 weeks Resp	Skel: hypertonia. Pathology: presence of necrotic and regenerating fibres; atrophic and splitting myofibres and internally located nuclei; Desmin-, Myotilin-, and some Ubiquitin-positive aggregates at the periphery of myofibres, vacuoles and deposits. Classified as MFM	[9,109]
c.325G>C D109H	35-45 Skel	Skel: MW. Card: DCM; Cataract formation. Pathology: abnormal myofibre size; atrophic and splitting myofibres and internally located nuclei; Desmin-, CRYAB-, and Myotilin-positive aggregates and vacuoles. Classified as MFM	[114]
c.343delT* S115fsX14	4 months Skel	Skel: muscle stiffness. Pathology: muscle fibrosis. Classified as MFM	[110]
c.358A>G R120G	? Skel	Skel: MW; Card: HCM; Cataract formation. Pathology: presence of Desmin and CRYAB aggregates. Other studies: altered CRYAB quaternary structure; Partial unfolding exposes hydrophobic regions thus increases susceptibility to proteolysis and aggregation; disrupted protein binding; HeLa cells show hyperphosphorylation mutant CRYAB and accumulation in the cytoplasm; <i>in vitro</i> studies show Desmin and CRYAB aggregates in the cytoplasm and around the nuclei; rat cardiomyocytes with perinuclear aggregates containing Ubiquitin, β -Tubulin and Hsp25; cardiomyocytes in culture expressing mutant CRYAB show that the contractile apparatus does not work properly; mutant mice myofibrils alignment are impaired, CRYAB and in some cases Desmin- positive aggregates; cardiac hypertrophy; mitochondrial architecture and alignment are altered in cardiomyocytes; mice die by early adulthood. Classified as DRM	[98,99, 115-122]
c.451C>T Q151X	43 Skel	Skel: slowly progressive MW and MA. Pathology: severe abnormal myofibre size; necrotic and regenerating myofibres and internally located nuclei; abnormal Z-disks were detected; Desmin-, CRYAB- and Dystrophin-positive aggregates. Other studies: <i>in vitro</i> assays show that this mutation prevents oligomerisation, without changing its function, but aggregation is enhanced; <i>in vitro</i> assembly assays and COS-7 cells and cardiomyocytes cultures showed an increased tendency to hyperphosphorylation and aggregate formation. Classified as MFM	[108,12 3,124]
c.460G>A G154S	48-68 Skel or Card	Skel: slowly progressive MW and MA Card: DCM; moderate VEFR. Pathology: Desmin- and CRYAB-positive aggregates in subsarcolemma and in the centre of the myofibres; Z-disk disorganization and smearing, with accumulation of vacuoles and other material. Classified as DCM	[111,11 2]
c.464CTdel L155fsX163	52 Resp	Skel: MW. Pathology: abnormal myofibre size; fibre degeneration; presence of vacuolations and inclusions; disruption of the intermyofibrillar architecture; Desmin-, Myotilin- and CRYAB-positive aggregates. Classified as MFM	[108]
c.470G>A R157H	40's Card	Card: ventricular tachycardia. Other studies: rat cardiomyocytes show decreased CRYAB binding to Titin in the cardiac specific domain, without affecting its distribution in the cell. Classified as DCM	[113]

'Other studies' describes results from animal models and *in vitro* systems. Mutations involved in isolated cataract formation: R11H; P20S; R56W; D140N; K150fsX184 and A171T are not shown. All disorders are dominantly inherited unless otherwise indicated. *: autosomal recessive inheritance; Skel: skeletal muscle; Card: cardiac muscle; Resp: respiratory system muscles; MW: muscle weakness; MA: muscle atrophy; DCM: dilated cardiomyopathy; HCM: hypertrophic cardiomyopathy; VEFR: ventricular ejection fraction reduction; MFM: myofibrillar myopathy; HeLa cells: human cervical cancer immortalised cells; COS-7 cells: African green monkey fibroblast.

Table 3. Description of clinical and pathological features of α B-crystallinopathies.



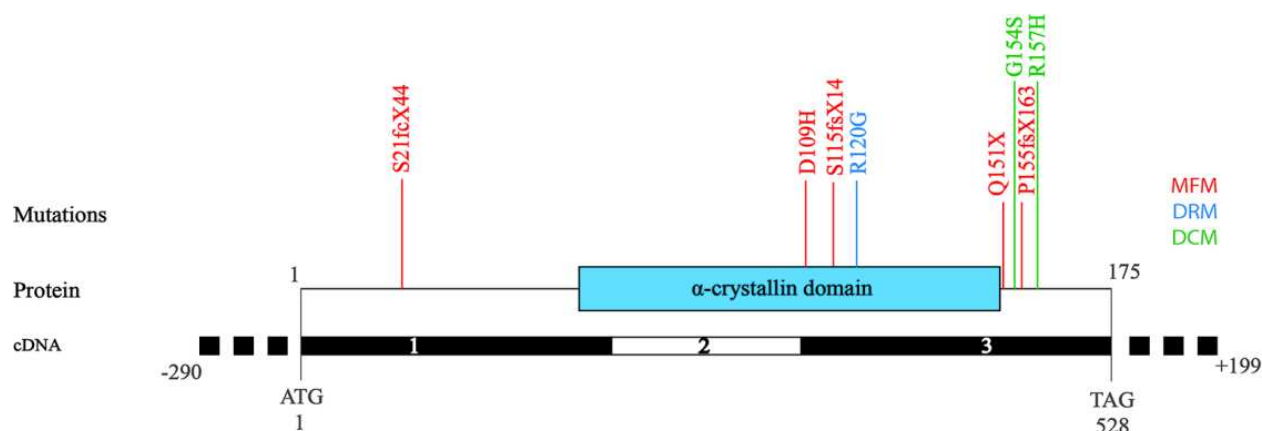

Mutations are coloured according to the disease classification. Dashed segments in cDNA represent the UTRs that are not drawn to scale.

Figure 2. Schematic representation of CRYAB protein structure and myopathy mutations.

4. Myotilin and myotilinopathies

The first description of myotilinopathy was a missense mutation in a family with LGMD1A [10]. Since this initial discovery, nine additional mutations in Myotilin (myofibrillar protein with Titin-like immunoglobulin domains) have been implicated in LGMD1A [10,140-142], MFM [143], SBM [144] or late onset distal myopathy [145] with all mutations described to date displaying an autosomal dominant pattern of inheritance. One of the mutations identified, S55F, has been found as a cause of both LGMD [141] and MFM [143] suggesting there may be modifiers of the disease that determine the symptoms produced or that there is an overlap in the classification of these conditions that needs to be resolved. Distinctions between these conditions are not clear, since the presence of protein aggregates is associated with MFM and SBM with weakness of distal muscle groups thought to be associated with MFM [143] and proximal muscle groups with LGMD (Table 4).

Myotilin belongs to the immunoglobulin domain containing Actin binding protein family that also contains the Actin organizing proteins Palladin and Myopalladin [146,147]. Myotilin is predominantly expressed in skeletal and cardiac muscle, with the highest levels present in the skeletal muscle. Expression is also detectable at low levels in the peripheral nerves, bone marrow, liver, thyroid gland and lung [153,154]. In skeletal muscle Myotilin is present in both slow type I and fast type II fibers [151] and is localised to the Z-disk [153], although some reports have suggested Myotilin may also be found at the sarcolemma [10,153,155]. A role at the sarcolemma is also supported by the inclusion of Dystrophin in the protein aggregates found in MFM and LGMD1A [10,143]. Like many other Z-disk proteins Myotilin is very dynamic as demonstrated by fluorescent recovery after photobleaching (FRAP) experiments in quail skeletal muscle that showed that 80% of Myotilin in the Z-disk is replaced within five minutes of bleaching [156].

Myotilin contains two identified domains, both essential for its function; a serine rich N-terminal domain, that shares no homology with any known protein, and a C-terminal domain consisting of two Ig-like domains that share high homology to two Z-disk associated Ig-like

domains of the giant protein Titin [153] (Figure 3). Seven of the eight identified Myotilin mutations, including the three MFM mutations [143], are in the serine rich domain with one mutation in the second Ig domain [142]. The serine rich domain consists of a stretch of hydrophobic residues that are believed to direct the localisation of Myotilin to the sarcolemma [10]. The serine rich domain is also responsible for the interaction of Myotilin with a range of proteins including the primary Z-disk crosslinker α -Actinin [153], Filamin- Actin- and Telethonin-binding protein of the Z-disk (FATZ, Myozenin, Calsarcin) [157], ZASP/Cypher [158], Filamin C [157,159] and the ubiquitin ligases MURF-1 and MURF-2 [160]. Interaction of Myotilin with FATZ directly or indirectly directs the localisation of FATZ to the Z-disk [157]. Myotilin also links Filamin C, found at the periphery of the Z-disk, to α -Actinin and anchors the Actin containing thin filaments to the Z-disk thereby providing stability to the sarcomere

Mutation	Age of onset / Initial symptoms	Clinical and pathological features; other studies	Ref
c.17G>A R6H	40 Skel	Skel: progressive MW, culminated in wheelchair dependence. Pathology: abnormal myofibre size and fibrosis; necrotic fibres with macrophage invasion; internally located nuclei; mitochondria aggregation. Classified as LGMD1A	[140]
c.116C>T S39F	Childhood- 60s Skel	Skel: progressive MW, in some cases wheelchair dependence. Pathology: spheroid bodies with Myotilin immunoreactivity at the periphery. Classified as spheroid body myopathy	[144]
c.164C>T S55F	48-53 Skel	Skel: slowly progressive to severe MW and wasting. Pathology: abnormal myofibre size with deposits and vacuoles; atrophic and necrotic myofibres; Myotilin-, CRYAB-, Dystrophin-, Desmin- and Ubiquitin-positive aggregates; clusters of mitochondria. Classified as LGMD1A and MFM	[141,143,148-150]
c.170C>T T57I	27 Skel	Skel: progressive MW. Pathology: abnormal myofibre size; myofibre degeneration and splitting; centrally located nuclei; vacuoles; Z-disc streaming. Other studies: mice reproduce human MFM pathology: Myotilin-, Desmin-, Ubiquitin-, and Actin-positive aggregates; fibrosis; Z-disc streaming and sarcomere disorganisation; some centrally located nuclei. Classified as LGMD1A	[10,151]
c.179C>G S60C	50-77 Skel	Skel: severe MW and wasting. Card: some asymptomatic cases; DCM; VEFR; sometimes fatal. Pathology: abnormal and atrophic myofibres with deposits and vacuoles; Myotilin-, CRYAB-, Dystrophin-, Desmin- and Ubiquitin-positive aggregates. Classified as MFM	[143,148,152]
c.179C>T S60F	40-76 Skel	Skel: difficulty in walking and climbing stairs; MW. Classified as distal myopathy	[145]
c.284G>T S95I ?	?	Pathology: abnormal and atrophic myofibres with deposits and vacuoles; Myotilin-, CRYAB-, Dystrophin-, Desmin- and Ubiquitin- positive aggregates. Classified as MFM	[143]
c.1214G>A R405K	41 Skel	Skel: impossibility to walk long distances; MW. Pathology: abnormal myofibre size; scattered fibres with internally located nuclei; vacuoles and Myotilin-, ZASP-, Desmin- and Actin-positive aggregates. Classified as LGMD1A	[142]
c.1214G>A R405K	41 Skel	Skel: impossibility to walk long distances; MW. Pathology: abnormal myofibre size; scattered fibres with internally located nuclei; vacuoles and Myotilin-, ZASP-, Desmin- and Actin-positive aggregates. Classified as LGMD1A	[140]

K36E and Q74K mutations are not shown since no information is available (shown in [142]). 'Other studies' describes results from animal models and *in vitro* systems. Skel: Skeletal muscle; Card: cardiac muscle; MW: muscle weakness; DCM: dilated cardiomyopathy; VEFR: ventricular ejection fraction reduction; MFM: myofibrillar myopathy.

Table 4. Description of clinical and pathological features of myotilinopathies.

[159,161]. The Ig domain containing C-terminus on the other hand is responsible for antiparallel dimerization of Myotilin, which is essential for its function [153,161]. The Myotilin C-terminus also interacts directly with Actin, despite the lack of a conventional Actin binding site [162], and is thought to prevent the depolymerisation of Actin filaments and enhance the binding of α -Actinin to Actin. Overexpression of Myotilin in CHO cells results in formation of Actin bundles and the delayed expression of Myotilin relative to other Z-disk proteins is thought to be required to avoid premature bundling of Actin fibres [161,162].

Despite the loss of muscle integrity in myotilinopathies Myotilin knockout mice display no muscle defects. Their Z-disk structure and sarcolemma integrity is maintained with no effect on muscle strength and the heart appears normal [163,164]. This suggests that other closely related proteins, such as Palladin and Myopalladin, may have overlapping functions to that of Myotilin and are able to compensate for its loss. Interestingly, mice deficient in Myotilin have a two fold increase in the expression of the muscle stretch sensor Telethonin, which may be responsible for sensing the lack of Myotilin and triggering appropriate signals to prevent muscle failure [163]. However, this hypothesis needs to be validated.

Analysis of Myotilin levels in patients compared to control individuals failed to identify a reduction in protein level [10,142] with other studies reporting an increase in Myotilin in some patients [142,165]. This observation leads to the hypothesis that mutations in Myotilin affect its dimerisation or interaction with binding partners, resulting in pathology. This is certainly true in the case of the identified missense mutation affecting the second Ig domain of Myotilin (R405K) resulting in LGMD [142]. The R405K mutation prevents dimerisation disrupting α -Actinin binding and Actin tethering to the Z-disk. As a result, filament stability is lost, the Z-disk is destabilised, and protein aggregates are formed [142]. However, this is not true for the majority of Myotilin mutations, which are found in the serine rich N-terminal domain. *In vitro* experiments have shown that the S55F, T57I, S60C, and S95I, mutations have no effect on Actin bundling [162], and T57I also has no effect on the interaction with α -Actinin [10]. It has since been hypothesised that mutated Myotilin promotes intermolecular aggregation with other similar Ig domain containing sarcomeric proteins such as Palladin and Titin. The mutant Myotilin expressing transgenic mouse (T57I) that contains aggregates rich in Ig domain containing proteins [151] supports this hypothesis. Interestingly, although in humans the T57I mutation results in LGMD1A in which aggregates are absent, expression in mice results in formation of aggregates that are typical of MFM and SBM. This led to the authors suggesting that the variation in symptoms between MFM, SBM, and LGMD1A, such as protein aggregates, are due to modifying loci [151].

The formation of protein aggregates is a defining feature of MFM and SBM. Aggregate containing muscle from myotilinopathy patients contains increased levels of oxidative stress markers including glycation end products, nitric oxide synthase, superoxide dismutase, and mutant Ubiquitin [166,167]. Protein oxidation promotes protein aggregation and reduces proteolytic degradation. Another factor that may promote protein aggregation in myotilinopathies and other MFMs is the inability of cells to degrade misfolded proteins via

the non-lysosomal ubiquitin proteasome system (UPS) responsible for the degradation of 80-90% of myofibrillar proteins [168]. UPS mediated degradation of mutant Myotilin is significantly slower than wildtype Myotilin and inhibition of Myotilin turnover results in aggregates similar to those seen in MFM [169].



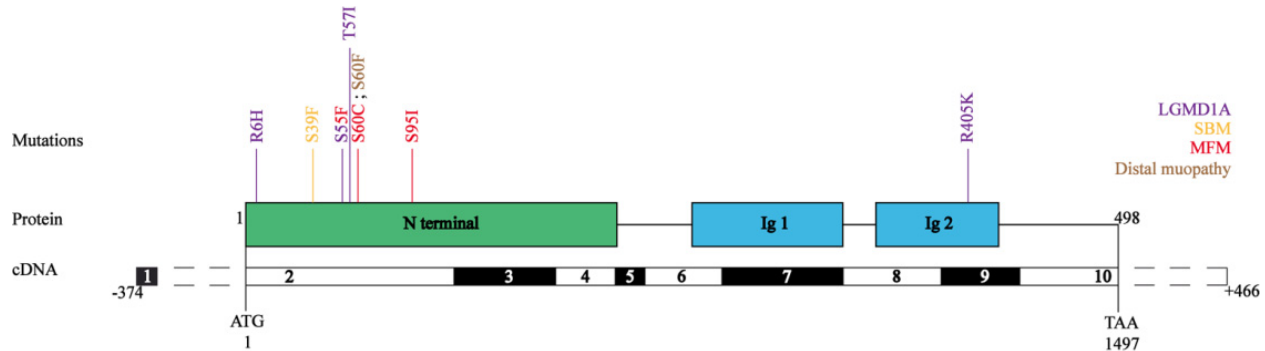

Mutations are coloured according to the disease classification. Dashed segments in cDNA represent the UTRs that are not drawn to scale.

Figure 3. Schematic representation of Myotilin domains and myopathy mutations.

5. ZASP and zaspopathies

Z band alternatively spliced PDZ-containing protein (ZASP) [170], also known as LIM Domain Binding 3 (LDB3), Cypher [171], or Oracle [172] belongs to the PDZ-LIM family of proteins and similar to other members of the family, Enigma [173] and α -Actinin associated LIM protein (ALP) [174], localises to the Z-disk. More than 15 mutations in ZASP have been reported resulting in a range of myopathies including DCM [11,175], HCM [176], MFM [177], inclusion body myositis [178], and LVNCC [11,175,177] (Table 5). ZASP contains a PDZ domain, located at the N-terminus, and an internal ZASP/cypher-like motif (ZM) both capable of interacting with α -Actinin-2 [179-181]. Additionally, the PDZ domain interacts with Myotilin [158] and FATZ [182], which provides structural stability to the Z-disk. The C-terminus contains three LIM domains, which act to recruit signalling proteins to the Z-disk.

As its name suggests the ZASP mRNA is extensively spliced to result in multiple ZASP isoforms, a feature conserved in all species examined with four isoforms in worms [183], 12 isoforms in flies [184-186], 13 in zebrafish [187], and six in mice and humans [11,188] (Figure 4). In mice and humans the isoforms have been characterised according to their length and their expression in the heart or skeletal muscle. So far two short isoforms, (2c, 2s) that lack the LIM domains, and four long isoforms (1c, 1s, 3c and 3s), that contain all three LIM domains, have been characterised [11,170]. Isoforms containing exon four (1s, 2s and 3s) are restricted to cardiac muscle whereas isoforms lacking exon four are found in both cardiac and skeletal muscle [11]. Loss and gain of function experiments have highlighted specific roles for the short and long isoforms. Selective deletion of the short isoforms does not lead to any muscle defects however, loss of the long isoforms results in neonatal lethality in 28% of mice [189]. Surviving knockout mice display growth retardation and Z-disk abnormalities in cardiomyocytes leading to DCM in adulthood, demonstrating the requirement for the

Mutation	Age of onset / Initial symptoms	Clinical and pathological features; other studies	Ref
c.163G>A* V55I	? Card	Card: LVNCC. Classified as LVNCC	[175,191]
c.349G>A D117N	30-41 Card	Card: DCM; AVB; EFR; premature death in some cases. Other studies: C2C12 show ZASP aggregates formation and abnormal Actin staining. Classified as LVNCC	[11]
c.407C>T K136M	16 Card	Card: DCM; VEFR. Classified as LVNCC	[11]
c.464G>A (mRNA) A147T	44-59 Skel	Skel: progressive MW and MA. Card: some cases of VEFR. Pathology: atrophic, necrotic, and regenerating myofibres; fibre splitting and internally located nuclei; small vacuoles and Desmin-, Myotilin-, CRYAB-, and Dystrophin-positive aggregates; streaming and disintegration of the Z-disk; organelles in clusters. Classified as MFM	[177]
c.519C>T (mRNA) A165V	39-59 Skel	Skel: progressive MW and MA. Pathology: atrophic, necrotic, and regenerating myofibres; fibre splitting and internally located nuclei; small vacuoles and Desmin-, Myotilin-, CRYAB- and Dystrophin-positive aggregates; streaming and disintegration of the Z-disk; organelles in clusters. Classified as LVNCC	[177,192]
c.587C>T S196L	7-73 (not accurate) Card	Card: DCM or HCM; VEFR. Other studies: mice show left ventricular dilation; HCM, VEFR; mild focal fibrosis; sarcomere and Z-disk disorganisation. Classified as DCM	[11,176,193]
c.638C>T T213I	15 months Card	Card: AVB; VEFR. Other studies: Reduced binding to PGM1 Classified as DCM and LVNCC	[11]
c.827C>T (mRNA) R268C	73 Skel	Skel: progressive MW. Pathology: atrophic, necrotic, and regenerating myofibres; fibre splitting and internally located nuclei; small vacuoles and Desmin-, Myotilin-, CRYAB-, and Dystrophin-positive aggregates; streaming and disintegration of the Z-disk; organelles in clusters. Classified as MFM	[177]
c.1056C>G I352M	<15-35 Card	Card: DCM; VEFR. Other studies: Reduced binding to PGM1. Classified as DCM	[11]
? D366N	68 Card	Card: HCM. Classified as HCM	[176]
? Y468S (+CRSP3 mutation)	46 Card	Card: HCM. Classified as MFM	[176,191]
? Q519P	21 Card	Card: HCM. Classified as HCM	[176,191]
c.1719G>A V566M	40 Skel	Skel: slowly progressive MW; MA. Pathology: abnormal myofibre size; vacuoles and Desmin-, Myotilin-, CRYAB- and Ubiquitin-positive aggregates	[178]
? P615L	28 Card	Card: HCM. Classified as HCM	[176]
c.1876G>A D626N	after birth-69 Card	Card: DCM; LVNC. Other studies: mice show that mutant ZASP has higher affinity to PKC, which may cause the heart failure. Classified as LVNCC and DCM	[175,191]

All conditions are dominantly inherited unless otherwise indicated. 'Other studies' describes results from animal models and *in vitro* systems. *: autosomal recessive inheritance; Skel: Skeletal muscle; Card: cardiac muscle; LVNCC: left ventricular non compaction cardiomyopathy; DCM: dilated cardiomyopathy; HCM: hypertrophic cardiomyopathy; AVB: atrioventricular block; VEFR: ventricular ejection fraction reduction; MW: muscle weakness; MA: muscle atrophy; MFM: myofibrillar myopathy; C2C12 cells: mouse myoblast/satellite cells

Table 5. Description of clinical and pathological features of zaspopathies.

long, but not the short, isoforms in maintaining Z-disk integrity [189]. Loss of both short and long isoforms however, results in death within the first five days [190] suggesting that there is some

redundancy in their roles. This hypothesis is supported by rescue experiments showing that expression of either the short or long skeletal isoform in ZASP deficient mice is sufficient for survival in 19% and 49% of carriers respectively [188]. The different phenotypes observed following loss of long or short isoforms raises the question whether mutations in specific isoforms result in specific myopathies. This is clearly true in the case of mutations in the cardiac specific exon four however, why mutations in exons expressed in both skeletal and cardiac muscle results in only one tissue getting affected is not clear. For example the D117N [11], A147W, and A165V [177] mutations in exon six affect both skeletal and cardiac muscle isoforms. However, D117N preferentially affects the cardiomyocytes whereas A165V preferentially affects the skeletal muscle, and A147W results in both tissues being affected. Therefore, there appears to be no clear correlation between the exon affected and the phenotype presented by the patient.

Examination of the diaphragm muscles, which are not active before birth, in ZASP knockout mice identified little or no difference in the sarcomere structure at E17.5 when compared with wildtype mice, but severe disruption of the Z-disk the day after birth [190], suggesting that ZASP is not required for sarcomere assembly but is critical for maintenance of Z-disk integrity. Examination of cardiac muscle in these mice, which becomes active at E8, at E17.5 identified severely disrupted Z- disks which were completely lost by one day after birth [190]. A role for ZASP in Z-disk maintenance is supported by experiments demonstrating that deletion of ZASP in postnatal hearts results in gradual disruption of the Z-disk and severe DCM resulting in premature death within five months [194]. Targeted deletion of ZASP homologues in *Drosophila* results in defects in muscle development suggesting a role for ZASP is in *Drosophila* sarcomerogenesis [184,185]. However, *Drosophila* has only a single protein equivalent to the mammalian ZASP, ALP, and Enigma proteins. It is therefore possible that in mammals, ZASP, ALP, and Enigma have redundant roles and loss of all three proteins in mammals would result in a phenotype similar to that seen in *Drosophila*. In *Drosophila* ZASP was identified as a regulator of cell matrix adhesion localising to integrin adhesion sites in S2 and S2R+ cell lines co-localising with α -Actinin at the Z-disks and integrins at the myotendinous junctions in embryos [184]. ZASP deficient flies display a muscle detachment phenotype and lack α -Actinin at the Z-disk, suggesting that the interaction of ZASP with Integrin is critical in connecting the muscle fibre to the ECM and in directing α -Actinin to the Z-disk [184]. However, localisation of ZASP to myotendinous junctions or costameres has not been reported in any other animal model.

In cardiomyocytes ZASP interacts with Protein Kinase C (PKC) [175], a known modulator of cardiomyocyte growth and contractility. PKC- ϵ has been shown to interact with RACK-2 and protect cardiomyocytes from ischemic stress [195,196]. Disruption of the PKC- ϵ - RACK-2 complex results in inhibition of cell contraction [197] and accelerated cell death [198]. *In vivo* studies have revealed increased levels of PKC in hypertrophy, DCM, and heart failure [199-201], suggesting a role for PKC in stress response, potentially modulated by ZASP. Biochemical analysis of ZASP revealed that the D626N LIM domain mutation increases the binding affinity of ZASP for PKC. The authors suggest that this may reduce the amount of PKC- ϵ available to bind downstream proteins such as RACK-2 therefore resulting in DCM due to altered distribution of PKC [175]. ZASP also interacts with the metabolic protein Phosphoglucomutase 1 (PGM1), an enzyme involved in glycolysis and gluconeogenesis,

through the proline rich regions encoded by exons four, six and, ten and recruits it to the Z-disk [202]. DCM causing mutations in exon four (S196L and T213I) and exon ten (I352M) have been shown to have reduced binding affinity for PGM1 [202]. The binding of ZASP to PGM1 and ZASP mediated targeting of PGM1 to the Z-disk are both increased under stress condition further supporting a role of ZASP in protection and repair of the Z-disk, although the role of PGM1 at the Z-disk is not clear [202].



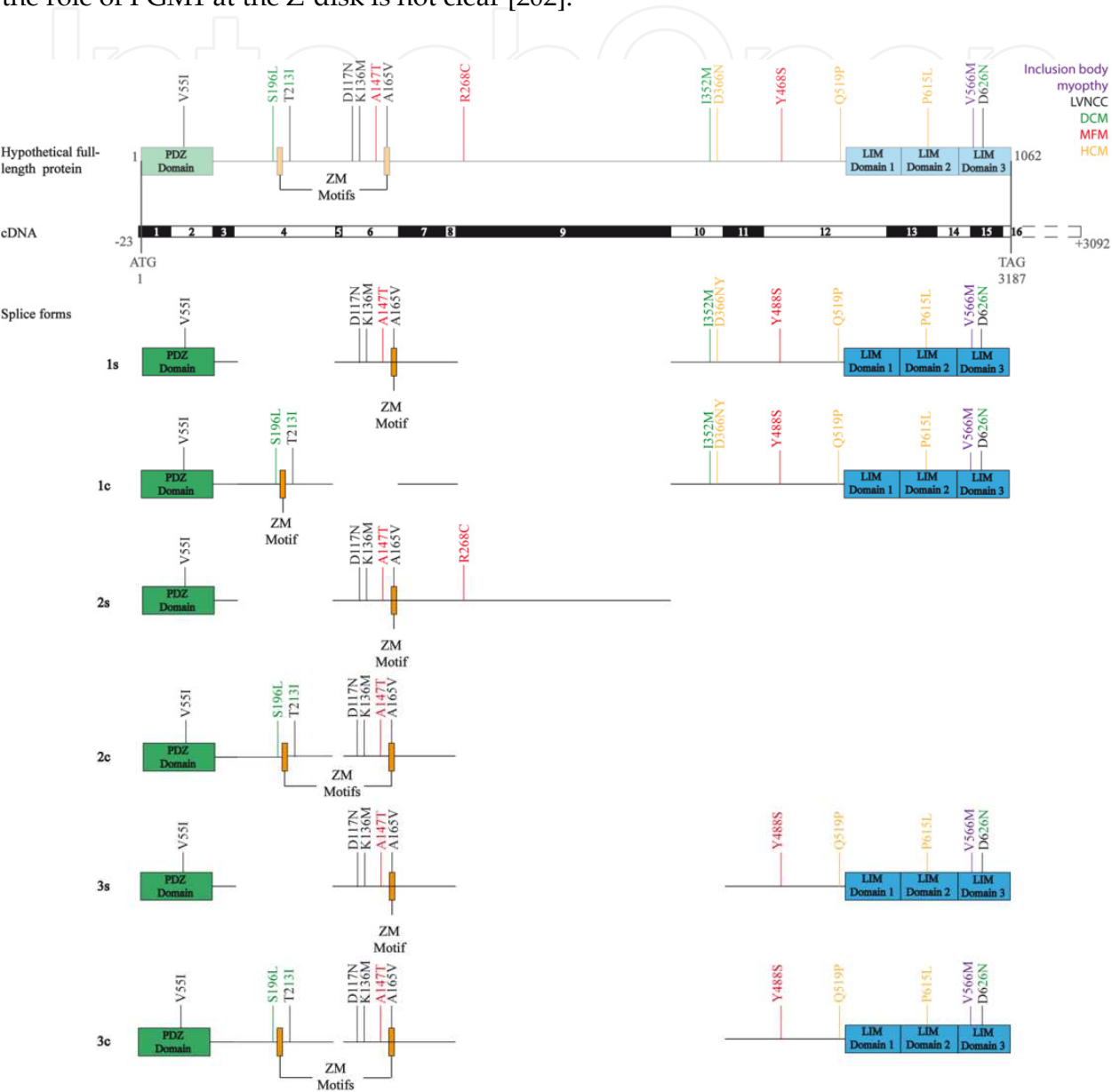

ZASP contains 16 exons, although no ZASP protein is coded by the hypothetical full-length cDNA. The hypothetical full-length protein is a representation of all protein domains and all mutations described in humans so far. Six splice forms have been described (1s, 1c, 2s, 2c, 3s, 3c) and named accordingly to the presence specific exons, such as the cardiac specific exon 4 (c for cardiac and s for skeletal). Each splice form is shown with all mutations present on the exons it contains accordingly to the amino acid change described when published. Therefore, numbering incongruences are detected depending on the splice form analysed. Mutations are coloured according to the disease classification. Note that the 3'UTR is not drawn to scale.

Figure 4. Schematic representation of ZASP domains, human splice variants, and mutations.

6. Filamin and filaminopathies

Filamin C (FLNC) was first implicated in MFM in 2005 with the identification of a missense mutation in a German family that presented with weakness of the proximal muscle groups and respiratory insufficiency [12]. Since this initial discovery five additional FLNC mutations have been identified of which two result in MFM [203,204] and three cause distal myopathies in which protein aggregates are not evident [205,206] (Table 6).

Mutation	Age of onset / Initial symptoms	Clinical and pathological features; other studies	Ref
c.577G>A A193T	30's Skel	Skel: MW. Pathology: residual fibre size variation; focal increase in fibrosis and internal nuclei. Other studies: C2C12 show increased number of stress fibres and cell projections; FLNC- and Actin-positive aggregates were detected. Classified as distal myopathy	[205]
c.752T>C M251T	30's Skel	Skel: slowly progressive MW. Card: some developed CM. Pathology: abnormal myofibre size; internally located nuclei. Classified as distal myopathy	[205]
c.2695_2712del + GTTTGTins del(K899_V904) + ins(V899_C900)	35-40 Skel	Skel: progressive MW. Card: AVB. Pathology: variation in myofibre size and increased numbers of internal nuclei; vacuoles and deposits positive for Desmin, Dysferlin, Dystrophin and Ubiquitin; necrotic and regenerating myofibres; nemaline bodies. Classified as MFM	[204]
c.2788_2799del del(V930_T933)	34-60 Skel	Skel: difficulty to stand or walk; progressive MW. Pathology: abnormal myofibre size; atrophic myofibres and internally located nuclei; aggregates positive for FLNC, Ubiquitin, Desmin, Myotilin and CRYAB; nemaline bodies and mitochondria aggregates. Classified as MFM	[203]
c.5160delC F1720fsX633	20-57 Skel	Skel: MW and MA. Card: few cases of CM and VEFR. Pathology: from slight myofibre size variation and rare fibre splitting and internally located nuclei to myofibrillar disorganisation, Z-disk streaming, presence of small rods and other deposits. Classified as distal myopathy	[206]
c.8130G>A W2710X	24-49 Skel	Skel: slowly progressive MW; wheelchair dependence in some patients. Card: some patients with HCM, AVB and VEFR. Pathology: splitting and necrotic fibres; internally located nuclei; aggregates positive for FLNC, Desmin, Myotilin and Dystrophin and vacuoles; Z-disk streaming and nemaline-rod formation. Other studies: protein studies showed a decreased stability and dimerisation capacity of the mutant FLNC; PtK2 cells form aggregates. Classified as MFM	[4,12,207]

'Other studies' describes results from animal models and *in vitro* systems. Skel: Skeletal muscle; Card: cardiac muscle; MW: muscle weakness; MA: muscle atrophy; CM: cardiomyopathy; HCM: hypertrophic cardiomyopathy; AVB: atrioventricular block; VEFR: ventricular ejection fraction reduction; MFM: myofibrillar myopathy; C2C12 cells: mouse myoblast/satellite cells; PtK2 cells: Potorous tridactylis kidney cells.

Table 6. Description of clinical and pathological features of filaminopathies.

FLNC belongs to the Filamin family of proteins characterised by their ability to cross link Actin. Three Filamin isoforms have been identified all of which are encoded by different genes [208,209]: Filamin A (α -Filamin or Filamin 1) and Filamin B (β -Filamin), which are ubiquitously expressed, and FLNC (Filamin 2, γ -Filamin, Actin Binding Protein 280 (ABP-280) or Actin Binding Protein Ligand (ABP-L)) [210-212], which is expressed specifically in striated and cardiac muscle [204,212]. In striated muscle, FLNC localises in two different pools: 97% of FLNC is contained within the Z-disk of the sarcomere and 3% is found in the

sarcolemmal membrane at the level of the costameres and myotendinous junctions [213]. In cardiac muscle FLNC is found in intercalated discs [213,214].

Filamin proteins contain two distinct functional regions (Figure 5). The N-terminal region, which contains two calpain homology domains that are responsible for interacting with Actin and promoting its polymerisation [215]. Two of the three distal myopathy causing FLNC mutations, in which protein aggregates are not evident, are found in this N-terminal region. This suggests that the presence of a functional N-terminal Actin binding domain in MFM causing FLNC mutant protein may be important in the formation of protein aggregates. The other four FLNC mutations are found in the semi-flexible rod domain, which contains 24 homologous Ig-like domains, each about 93 to 103 amino acids long [203]. The Ig-like domains act as an interface for the interaction of FLNC with its binding partners and allow FLNC dimerisation, through domain 24 [216], which is essential for its function.

Disruption of FLNC dimerisation leads to failure of the Z-disk as in the case of W2710X MFM causing FLNC mutation. Truncation of the dimerisation domain results in the loss of secondary structure of the mutant protein hence making it less stable and more susceptible to degradation by proteolytic enzymes [12,207], but is also more prone to aggregation [207]. Although the mutant protein is unable to form dimers, it neither disturbs dimerisation of wildtype FLNC nor affects its interaction with Actin or the sarcoglycans, two key FLNC binding partners [207]. In between FLNC Ig-like domains 15 and 16 (Figure 5), a differentially spliced Hinge 1 (H1) region is present, that provides flexibility to FLNC, but is absent from the predominant form expressed in striated muscle. Additionally, FLNC has a second hinge region (H2, Figure 5) between Ig-like domains 23 and 24, found in both splice variants [210,212], and contains a unique 82 amino acid insert between Ig-like domains 19 and 20 [213], which is thought to recruit FLNC specifically into the Z-disk [157].



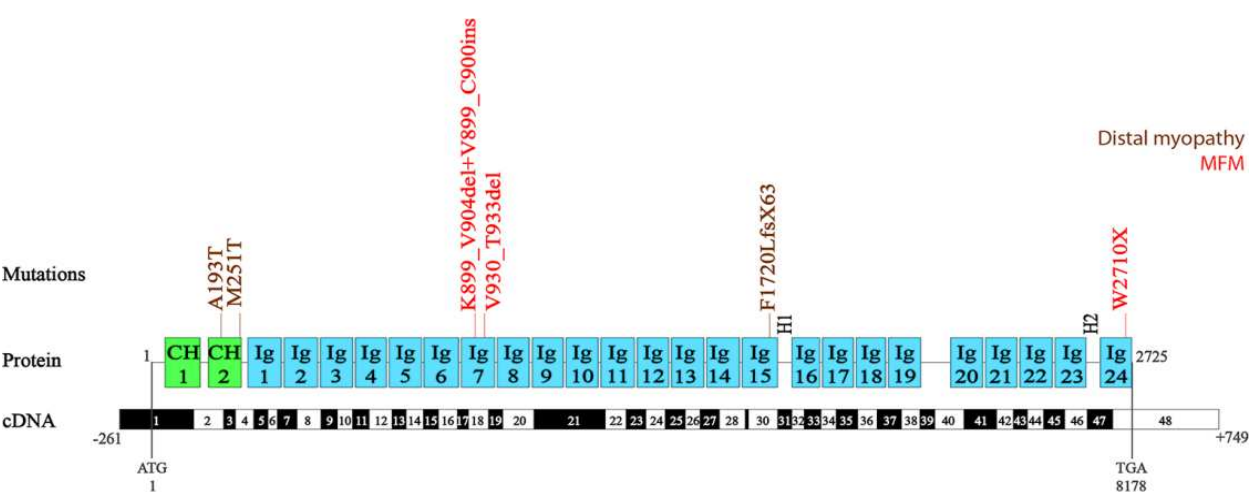

Mutations are coloured according to the disease classification.

Figure 5. Schematic representation of FLNC domains and mutations.

FLNC has been proposed to have several functions in the muscle. The interaction of Ig-like domain 20 of FLNC with the Z-disk protein Xin is important in regulating the development

and remodelling of the Actin cytoskeleton [217]. Additionally, the interaction of FLNC Ig-like domains 19, 20, 21, and domain 23 with the Z-disk proteins Myotilin [159] and FATZ [157,182,218,219] maintains the stability of the sarcomere. At the sarcolemma, FLNC interacts with the transmembrane proteins γ - and δ -Sarcoglycans (repeats 20 to 24) [213], Cbl-associated protein (CAP or Ponsin, domain 2) [220], Ankyrin G (repeat 5 and 6) [221], and β 1-integrin (domain 20-21) [157]. FLNC therefore connects the Z-disk to the sarcolemma and the ECM providing both a structural linkage and a mechanism for signalling from the sarcolemma to the Z-disk [159,213]. In cardiac muscle FLNC interacts with Nebulette [222], the cardiac specific homologue of the thin filament ruler Nebulin. This interaction has been thought to be important in targeting FLNC to the cytoskeleton therefore ensuring the correct localisation and function of FLNC. FLNC, through Ig-like domains 20, 21, and 23 also interacts with the muscular dystrophy KY protein but the functional importance of this interaction is not known [214]. The identification of a distal myopathy as a result of FLNC haploinsufficiency suggests that the levels of FLNC maybe critical for its function [206]. Additionally, the altered distribution of both sarcomeric and ECM proteins in filaminopathies suggests that the functions of FLNC at the Z-disk and sarcolemma are compromised in filaminopathies. Analysis of the FLNC mouse knockout identified a decrease in the number of primary muscle fibres suggesting a role for FLNC in myogenesis [223]. However, the recent characterisation of a Medaka FLNC mutant showed no difference in the expression of myogenic factors [224]. The role of FLNC in fibre differentiation is therefore still questionable.

The process by which mutations in FLNC result in muscle disease is not understood but the identification of a haploinsufficient form of filaminopathy, and the finding that the W2710X mutant does not disrupt wildtype FLNC dimerisation, together with the severe muscle defects seen in the FLNC knockout mouse suggest that Filamin related MFM manifests as result of direct or indirect loss of functional FLNC. It is therefore hypothesised that the progressive, late-onset, nature of filaminopathies results from a reduction in FLNC function commensurate with the increasing sequestration of wildtype FLNC and FLNC binding partners by mutant FLNC in the cytoplasm.

7. BAG3 and bag3opathies

Bcl2-related athanogene 3 (BAG3, Bis, CAIR) is the most recently identified MFM causing Z-disk protein with the report of a missense mutation (P209L) in exon three resulting in MFM with cardiac complications [13]. Since then 10 additional *Bag3* mutations have been reported of which nine result in DCM [225,226] and one in MFM [227] (Table 7). BAG3 is one of six members of the BAG family of proteins. It is a multidomain co-chaperone expressed at high levels in skeletal and cardiac muscle and found at lower levels in tissues such as neurons, adrenal gland, ovaries and testis [228,229]. In skeletal muscle BAG3 co-localises with Desmin and α -Actinin at the Z-disk [228]. An increase in BAG3 expression is detected following an increase in static strain [230], eccentric contraction [231], or nemaline myopathy [232] which suggests that BAG3 plays a role in repair and regeneration of skeletal muscle injuries caused by mechanical stress and disease.

Mutation	Age of onset / Initial symptoms	Clinical and pathological features; other studies	Ref
c.211C>T R71W	41-59 Card	Card: DCM; VEFR; heart transplantation required. Classified as DCM	[225]
c.268C>T R90X	44 Card	Card: DCM; VEFR. Classified as DCM	[225]
c.326A>G H109R	21 Card	Card: DCM; VEFR. Classified as DCM	[225]
c.367C>T R123X	25-36 Card	Card: DCM in some cases; some cases with VEFR; some required heart transplantation. Classified as DCM	[225]
c.626C>T P209L	5-13 Skel and Card	Skel: moderate to severe MW and MA; easy fatigability Card: Restrictive HCM; heart transplantation needed in some cases; early death in most cases. Pathology: abnormal myofibre size which larger fibres showed splitting or breakdown; necrotic and regenerating myofibres and internally located nuclei; abnormal fibres with ectopic staining for BAG3, CRYAB, Desmin, Myotilin, Dystrophin and Ubiquitin; presence of dense structures and aggregates of mitochondria; Z-disk streaming. Other studies: neonatal rat cardiomyocytes showed problems in cell fusion; COS-7 cells presented granules in their cytoplasm; C2C12 with reduced BAG3 protein levels show increased apoptosis. Classified as MFM	[13,226, 228,240]
c.625C>T + c.772C>T P209W + R258W	6 Skel	Skel: progressed from clumsy walking into MW and decreased spine movement Card: restrictive HCM. Pathology: atrophic fibres; focal myofibrillar disorganisation and degeneration; sarcoplasmic accumulation of granulofilamentous material. Classified as MFM	[227]
c.652C>T R218W	73 Card	Cardiac muscle: ventricular wall thickness; severe VEFR; ectopic atrial rhythm. Other studies: neonatal rat cardiomyocytes presented abnormal Z-disk assembly (seen by Desmin and α -Actinin staining) and increased susceptibility to apoptosis. Classified as DCM	[226]
c.652Cdel R218fsX89	47 Card	Card: DCM; VEFR; early death. Classified as DCM	[225]
c.784G>A A262T	42-44 Card	Card: DCM; AVB; severe VEFR; required heart transplantation. Classified as DCM	[225]
c.1385T>C L462P	27-34 Card	Card: ventricular wall thickness; VEFR; cardiac contraction defects. Other studies: neonatal rat cardiomyocytes presented abnormal Z-disk assembly and increased susceptibility to apoptosis. Classified as DCM	[226]
c.1430G>A A477H	47-50 Card	Card: DCM; severe VEFR; pacemaker insertion. Classified as DCM	[225]

'Other studies' describes results from animal models and *in vitro* systems. Skel: Skeletal muscle; Card: cardiac muscle; MW: muscle weakness; MA: muscle atrophy; HCM: hypertrophic cardiomyopathy; DCM: dilated cardiomyopathy; VEFR: ventricular ejection fraction reduction; AVB: atrioventricular block; MFM: myofibrillar myopathy; COS-7 cells: African green monkey fibroblast; C2C12 cells: mouse myoblast/satellite cells.

Table 7. Description of clinical and pathological features of bag3opathies.

BAG3 has three recognisable functional domains (Figure 6); no mutations have been reported in the WW domain containing N-terminal region, which interacts with proline rich motifs of signal transduction proteins, or in the proline rich central region, which interacts with WW domains and Src3 homology (SH3) domains of signal transduction proteins such as Phospholipase C (PLC γ) [233].

Two mutations have however been reported in the evolutionary conserved C-terminal BAG domain that has a key role in the apoptotic and chaperone functions of BAG3 [234-236]. The BAG domain binds with high affinity to, and regulates, stress inducible Heat shock protein 70 (Hsp70) [233-235,237] and the constitutively expressed Heat shock cognate protein 70 (Hsc70) [237], that ensure

correct protein folding and targeting of misfolded proteins for proteasomal degradation [238]. BAG3 competitively binds to the ATPase domain of these chaperone proteins and alters their chaperone properties thereby targeting chaperone associated proteins for proteasomal degradation [237,239]. In fact, BAG3 has recently been shown to form a stable complex with the small Heat shock protein HspB8 and stimulate macroautophagy [236], a process that is particularly important in Huntington disease where association of BAG3 with HspB8 promotes degradation of mutant Huntingtin [236,241]. In inclusion body myositis, macroautophagy plays a role in removing β -amyloid aggregates [242] and it is possible that BAG3 also plays a role in this cellular response to protein aggregates in MFM. However, as the primary defect in MFM is the dissolution of muscle fibres beginning at the Z-disk preventing the formation of protein aggregates is unlikely to be sufficient to prevent muscle pathology.

In α B-crystallinopathies BAG3 suppresses protein aggregation and toxicity by preferentially binding mutant CRYAB, reducing its aggregation and increasing its solubility [136]. This demonstrates that BAG3 not only indirectly regulates protein folding and degradation but also has the potential to prevent misfolding and promote degradation of mutant proteins thereby preventing disease pathology. Interestingly, deletion of the BAG domain results in a similar inhibition of aggregation of mutant CRYAB. BAG3 may therefore function through a pathway that is independent of Hsp70/Hsc70 [136]. BAG3 synergistically interacts with Bcl-2, via the BAG domain, to prevent Bax induced and FasL-

Fas mediated apoptosis [239,243]. BAG3 levels are up-regulated in response to oxidative stress [244], heat shock, heavy metal exposure [245,246], or photoinjury in the retina [247] and increased levels of BAG3 in human epithelial cells has been shown to result in decreased Bax or Fas mediated apoptosis demonstrating the critical adaptive role of BAG3 in response to cell stress.

Immunohistochemistry on P209L mutant muscle biopsy samples revealed increased immunoreactivity in abnormal fibres for the chaperone molecules Hsp27 and CRYAB and the anti-apoptotic protein Bcl-2. This was accompanied by increased apoptosis suggesting that the P209L mutation interfered with the anti-apoptotic functions of BAG3 [13]. Non-denaturing gel electrophoresis revealed faster migration of the mutant BAG3 complex than wildtype [13], suggesting that the loss of function may be due to reduced interaction with partner proteins, possibly Bcl-2, given that an increase in apoptosis is observed. This is supported by transfection of P209L mutant BAG3 into neonatal cardiomyocytes resulting in increased susceptibility to stress mediated apoptosis [226] and the observation that mice deficient in BAG3 also display increased apoptosis [228]. It has been shown that the down-regulation of BAG3 enhances the apoptotic response to chemotherapy in lymphocytic

leukaemia cells making it a potential target for cancer therapies [248], and further demonstrating its anti-apoptotic role.

Since the primary defect in BAG3opathies is the fragmentation of fibres it can be postulated that perhaps BAG3 has a role in muscle development or maintenance of muscle structure. BAG3 deficient mice are normal at birth but cease to gain weight at day 12. Muscle histology revealed myofibril and Z-disk defects with no sarcolemma damage [228]. Taken together, this data suggests that BAG3 is not necessary for sarcomerogenesis but is critical for maintenance of fibre integrity. By the 25th day BAG3 deficient mice die as a result of intercostal muscle failure or pulmonary oedema that results in cardiac failure [228]. Targeted knockdown of BAG3 in zebrafish has also resulted in severe cardiac defects demonstrating a critical role of BAG3 in maintaining the structural integrity of cardiomyocytes [225]. A recent study has shown that BAG3 regulates myofibril stability by facilitating the interaction of Hsc70 with CapZ, a protein that caps the barbed ends of Actin filaments that extend into Z-disk [230]. Loss of BAG3 makes CapZ more vulnerable to degradation resulting in loss of CapZ and fibre fragmentation following mechanical stress [230].



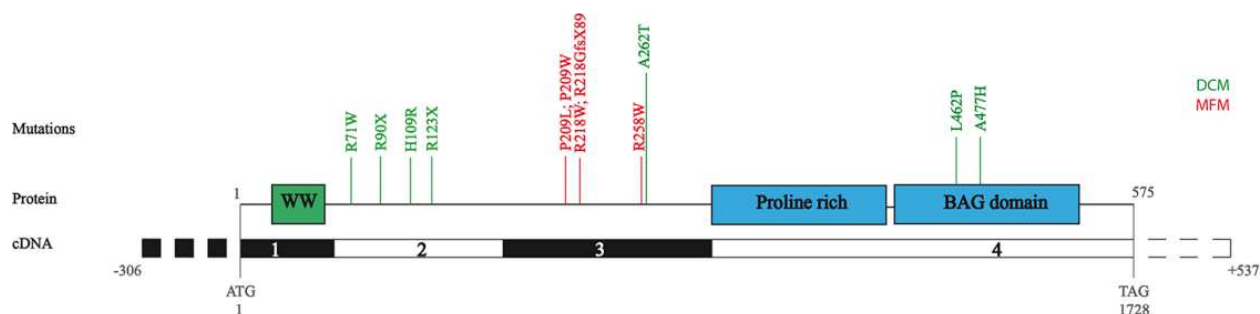

Mutations are coloured according to the disease classification. Dashed segments in cDNA represent the UTRs that are not drawn to scale.

Figure 6. Schematic representation BAG3 domains and mutations.

In summary, the most recently identified MFM causing gene plays key roles in the localisation of CapZ to the Z-disk through its interaction with Hsc70, protein folding and degradation, and in the regulation of apoptosis. Given the indirect role BAG3 plays in Z-disk and muscle function, its binding partners are excellent candidates for further genes that may be mutated in MFM. However, given the fact that most of the identified disease causing mutations lie outside a recognised domain in BAG3 there may be many more functions for BAG3 that remain to be characterised, perhaps including a direct role in the Z-disk.

8. Conclusion

The many functions of the MFM proteins, which are themselves just a very small subset of the Z-disk associated proteins, highlights the complex and dynamic nature of the Z-disk. Whilst a characteristic feature of MFM is dissolution of the myofibril, originating at the Z-disk, these disorders are not due to simple loss or disruption of structural components in

this tensile load bearing structure. This is exemplified by the identification of BAG3, which localises to the Z-disk but appears to only have indirect association to it, as an MFM protein. Further support comes from analysis of mouse knockouts for the MFM genes, none of which have defects in the formation of myofibrils.

The progressive nature of the disease and the identification of roles for the associated proteins in muscle repair and maintenance is more suggestive of a gradual accumulation of defects in Z-disk organisation eventually leading to structural failure. An interesting finding from mice lacking the long isoforms of ZASP is that they have increased levels of the MFM proteins Myotilin, CRYAB, and FLNC as well as the extracellular matrix proteins β 1D Integrin and the sarcoglycans [189]. Up-regulation of Z-disk components is observed in α -Actinin-3 knockout mice in which FLNC, Myotilin, ZASP, and CRYAB are up-regulated [249]. Increased levels of FLNC are also detected in patients with LGMD or Duchenne muscular dystrophy [213]. This data, together with that previously presented, strongly supports the idea that the MFM proteins are up-regulated to protect the sarcomere and ECM from damage, whether that damage is caused by muscle activity, mutation of muscle proteins, or increases in oxidative, metabolic, and other forms of cell stress. Whether this is through a general stress response pathway that up-regulates the expression of Z-disk associated proteins or through a more specific pathway that selectively target proteins based on the nature of the stress remains to be determined.

For more than half of the cases of MFM the causative mutation is not known. As we have described there are many binding partners for the known MFM proteins, mutations in which may account for some of these cases. Additionally there is evidence from experiments with Desmin that mutations in other genes may act as modifiers of disease. Far more mutations have been identified in Desmin than in other MFM genes and it may be that modifiers will be identified in other subtypes of MFM as larger cohorts are analysed. Given the hypothesised role for the MFM proteins in stress response it is possible that any mutations that result in cellular stress may modify the presentation of MFM perhaps accounting for some of the differences in age of onset. Furthermore, differences in stress between cardiac and skeletal tissues may explain the differences in symptoms between these tissues, even in individuals with the same mutation. As the application of whole genome sequencing to mutation detection in myopathy becomes more widespread it may be possible to identify potential modifiers and investigate their role in MFM.

The existing literature on MFM and the MFM associated proteins has identified many exciting avenues for investigation. To investigate these areas further animal models, modelling specific MFM mutations, are required that would allow for better characterisation of pathology and the progression of disease together with a consistent genetic background to allow the analysis of potential genetic modifiers. The development of better tools to investigate the function of the MFM proteins, together with the identification of further MFM genes and modifiers, will allow us to improve our understanding of the many diverse

and complex roles of these Z-disk associated proteins and move closer to the development of effective therapies for these conditions.

9. Abbreviations

ACD domain: α -crystallin domain

AVB: atrioventricular block

BAG3: Bcl2-related athanogene 3

CM: cardiomyopathy

CRYAA: α A-Crystallin

CRYAB: α B-Crystallin

DCM: dilated cardiomyopathy

DRM: Desmin-related myopathy

ECM: extracellular matrix

FLNC: Filamin C

HCM: hypertrophic cardiomyopathy

IF: intermediate filament

Ig: immunoglobulin

LVNCC: left ventricular non-compaction cardiomyopathy

MA: muscle atrophy

MFM: myofibrillar myopathy

MW: muscle weakness

PGM1: Phosphoglucomutase 1

PKC: Protein kinase C

SBM: spheroid body myopathy

ULF: unit length filament

UPS: ubiquitin proteasome system

UTR: untranslated region

VEFR: ventricular ejection fraction reduction

ZASP: Z-band alternatively spliced PDZ-motif protein

WT: wildtype

ZM: ZASP/Cypher-like motif

GFAP: Glial fibrillary acidic protein

Author details

Avnika Ruparelia, Raquel Vaz and Robert Bryson-Richardson
School of Biological Sciences, Monash University, Melbourne, Australia

Acknowledgement

The authors would like to thank Dr Jihane Homman-Ludiye for her comments on the manuscript.

10. References

- [1] Nakano S, Engel AG, Waclawik AJ, Emslie-Smith AM, Busis NA. Myofibrillar myopathy with abnormal foci of desmin positivity. I. Light and electron microscopy analysis of 10 cases. *J. Neuropathol. Exp. Neurol.* 1996;55:549–62.
- [2] Olivé M, Odgerel Z, Martínez A, Poza JJ, Bragado FG, Zabalza RJ, Jericó I, Gonzalez-Mera L, Shatunov A, Lee H-S, Armstrong J, Maraví E, Arroyo MR, Pascual-Calvet J, Navarro C, Paradas C, Huerta M, Marquez F, Rivas EG, Pou A, Ferrer I, Goldfarb LG. Clinical and myopathological evaluation of early- and late-onset subtypes of myofibrillar myopathy. *Neuromuscul Disord* 2011.
- [3] Claeys KG, Ven PFM, Behin A, Stojkovic T, Eymard B, Dubourg O, Laforêt P, Faulkner G, Richard P, Vicart P, Romero NB, Stoltenburg G, Udd B, Fardeau M, Voit T, Fürst DO. Differential involvement of sarcomeric proteins in myofibrillar myopathies: a morphological and immunohistochemical study. *Acta Neuropathol.* 2009;117:293–307.
- [4] Kley RA, Hellenbroich Y, van der Ven PFM, Furst DO, Huebner A, Bruchertseifer V, Peters SA, Heyer CM, Kirschner J, Schroder R, Fischer D, Muller K, Tolksdorf K, Eger K, Germing A, Brodherr T, Reum C, Walter MC, Lochmuller H, Ketelsen UP, Vorgerd M. Clinical and morphological phenotype of the filamin myopathy: a study of 31 German patients. *Brain* 2007;130:3250–64.
- [5] Schröder R, Schoser B. Myofibrillar Myopathies: A Clinical and Myopathological Guide. *Brain Pathology* 2009;19:483–92.
- [6] Ferrer I, Olivé M. Molecular pathology of myofibrillar myopathies. *Expert Reviews in Molecular Medicine* 2008;10.
- [7] Selcen D. Myofibrillar myopathies. *Neuromuscul Disord* 2011;21:161–71.
- [8] Horowitz SH, Schmalbruch H. Autosomal dominant distal myopathy with desmin storage: a clinicopathologic and electrophysiologic study of a large kinship. *Muscle Nerve* 1994;17:151–60.
- [9] Lacson AG, Seshia SS, Sarnat HB, Anderson J, DeGroot WR, Chudley A, Adams C, Darwish HZ, Lowry RB, Kuhn S. Autosomal recessive, fatal infantile hypertonic muscular dystrophy among Canadian Natives. *Can J Neurol Sci* 1994;21:203–12.
- [10] Hauser M, Horrigan S, Salmikangas P, Torian U, Viles K, Dancel R, Tim R, Taivainen A, Bartoloni L, Gilchrist J, Stajich J, Gaskell P, Gilbert J, Vance J, Pericak-Vance M, Carpen O, Westbrook C, Speer M. Myotilin is mutated in limb girdle muscular dystrophy 1A. *Hum. Mol. Genet.* 2000;9:2141–7.
- [11] Vatta M, Mohapatra B, Jimenez S, Sanchez X, Faulkner G, Perles Z, Sinagra G, Lin JH, Vu TM, Zhou Q, Bowles KR, Di Lenarda A, Schimmenti L, Fox M, Chrisco MA, Murphy RT, McKenna W, Elliott P, Bowles NE, Chen J, Valle G, Towbin JA. Mutations in Cypher/ZASP in patients with dilated cardiomyopathy and left ventricular non-compaction. *J. Am. Coll. Cardiol.* 2003;42:2014–27.
- [12] Vorgerd M, van der Ven PFM, Bruchertseifer V, Löwe T, Kley RA, Schröder R, Lochmüller H, Himmel M, Koehler K, Fürst DO, Huebner A. A mutation in the dimerization domain of filamin c causes a novel type of autosomal dominant myofibrillar myopathy. *Am. J. Hum. Genet.* 2005;77:297–304.

- [13] Selcen D, Muntoni F, Burton BK, Pegoraro E, Sewry C, Bite AV, Engel AG. Mutation in BAG3 causes severe dominant childhood muscular dystrophy. *Ann. Neurol.* 2009;65:83–9.
- [14] Selcen D, Engel AG. Myofibrillar Myopathy. Seattle: GeneReviews; 2005.
- [15] Claeys KG, Fardeau M, Schroder R, Suominen T, Tolksdorf K, Behin A, Dubourg O, Eymard B, Maissonobe T, Stojkovic T, Faulkner G, Richard P, Vicart P, Udd B, Voit T, Stoltenburg G. Electron microscopy in myofibrillar myopathies reveals clues to the mutated gene. *Neuromuscul Disord* 2008;18:656–66.
- [16] Lazarides E, Hubbard BD. Immunological characterization of the subunit of the 100 Å filaments from muscle cells. *Proc. Natl. Acad. Sci. U.S.A.* 1976;73:4344–8.
- [17] Price MG. Molecular analysis of intermediate filament cytoskeleton--a putative load-bearing structure. *Am. J. Physiol.* 1984;246:H566–72.
- [18] Schroder R, Furst DO, Klasen C, Reimann J, Herrmann H, van der Ven PF. Association of plectin with Z-discs is a prerequisite for the formation of the intermyofibrillar desmin cytoskeleton. *Lab Invest* 2000;80:455–64.
- [19] Bennardini F, Wrzosek A, Chiesi M. Alpha B-crystallin in cardiac tissue. Association with actin and desmin filaments. *Circ. Res.* 1992;71:288–94.
- [20] Bang M-L, Gregorio C, Labeit S. Molecular dissection of the interaction of desmin with the C-terminal region of nebulin. *J. Struct. Biol.* 2002;137:119–27.
- [21] Conover GM, Gregorio CC. The desmin coil 1B mutation K190A impairs nebulin Z-disc assembly and destabilizes actin thin filaments. *J Cell Sci* 2011;124:3464–76.
- [22] Bellin RM, Huiatt TW, Critchley DR, Robson RM. Synemin may function to directly link muscle cell intermediate filaments to both myofibrillar Z-lines and costameres. *J Biol Chem* 2001;276:32330–7.
- [23] Breckler J, Lazarides E. Isolation of a new high molecular weight protein associated with desmin and vimentin filaments from avian embryonic skeletal muscle. *J. Cell Biol.* 1982;92:795–806.
- [24] Mizuno Y, Thompson TG, Guyon JR, Lidov HG, Brosius M, Imamura M, Ozawa E, Watkins SC, Kunkel LM. Desmuslin, an intermediate filament protein that interacts with alpha -dystrobrevin and desmin. *Proc. Natl. Acad. Sci. U.S.A.* 2001;98:6156–61.
- [25] Cartaud A, Jasmin BJ, Changeux JP, Cartaud J. Direct involvement of a lamin-B-related (54 kDa) protein in the association of intermediate filaments with the postsynaptic membrane of the Torpedo marmorata electrocyte. *J Cell Sci* 1995;108 (Pt 1):153–60.
- [26] Favre B, Schneider Y, Lingasamy P, Bouameur J-E, Bègré N, Gontier Y, Steiner-Champlaud M-F, Frias MA, Borradori L, Fontao L. Plectin interacts with the rod domain of type III intermediate filament proteins desmin and vimentin. *Eur. J. Cell Biol.* 2011;90:390–400.
- [27] Steinert PM, Chou YH, Prahlad V, Parry DA, Marekov LN, Wu KC, Jang SI, Goldman RD. A high molecular weight intermediate filament-associated protein in BHK-21 cells is nestin, a type VI intermediate filament protein. Limited co-assembly in vitro to form heteropolymers with type III vimentin and type IV alpha-internexin. *J Biol Chem* 1999;274:9881–90.

- [28] Langley RC, Cohen CM. Association of spectrin with desmin intermediate filaments. *J. Cell. Biochem.* 1986;30:101–9.
- [29] Georgatos SD, Weber K, Geisler N, Blobel G. Binding of two desmin derivatives to the plasma membrane and the nuclear envelope of avian erythrocytes: evidence for a conserved site-specificity in intermediate filament-membrane interactions. *Proc. Natl. Acad. Sci. U.S.A.* 1987;84:6780–4.
- [30] Thornell L, Carlsson L, Li Z, Mericskay M, Paulin D. Null mutation in the desmin gene gives rise to a cardiomyopathy. *J. Mol. Cell. Cardiol.* 1997;29:2107–24.
- [31] Herrmann H, Aepli U. Intermediate filaments and their associates: multi-talented structural elements specifying cytoarchitecture and cytodynamics. *Curr. Opin. Cell Biol.* 2000;12:79–90.
- [32] Weber K, Geisler N. Intermediate filaments: structural conservation and divergence. *Ann. N. Y. Acad. Sci.* 1985;455:126–43.
- [33] Fuchs E, Weber K. Intermediate filaments: structure, dynamics, function, and disease. *Annu. Rev. Biochem.* 1994;63:345–82.
- [34] Brown JH, Cohen C, Parry DA. Heptad breaks in alpha-helical coiled coils: stutters and stammers. *Proteins* 1996;26:134–45.
- [35] Goldfarb LG, Olivé M, Vicart P, Goebel HH. Intermediate filament diseases: desminopathy. *Adv. Exp. Med. Biol.* 2008;642:131–64.
- [36] Selcen D. Myofibrillar myopathy: clinical, morphological and genetic studies in 63 patients. *Brain* 2004;127:439–51.
- [37] Sharma S, Mücke N, Katus HA, Herrmann H, Bär H. Disease mutations in the “head” domain of the extra-sarcomeric protein desmin distinctly alter its assembly and network-forming properties. *J. Mol. Med.* 2009;87:1207–19.
- [38] Wahbi K, Behin A, Charron P, Dunand M, Richard P, Meune C, Vicart P, Laforêt P, Stojkovic T, Bécane HM, Kuntzer T, Duboc D. High cardiovascular morbidity and mortality in myofibrillar myopathies due to DES gene mutations: a 10-year longitudinal study. *Neuromuscul Disord* 2012;22:211–8.
- [39] Bär H, Goudeau B, Wälde S, Casteras-Simon M, Mücke N, Shatunov A, Goldberg YP, Clarke C, Holton JL, Eymard B, Katus HA, Fardeau M, Goldfarb L, Vicart P, Herrmann H. Conspicuous involvement of desmin tail mutations in diverse cardiac and skeletal myopathies. *Hum. Mutat.* 2007;28:374–86.
- [40] Bär H, Schopferer M, Sharma S, Hochstein B, Mücke N, Herrmann H, Willenbacher N. Mutations in desmin's carboxy-terminal ‘tail’ domain severely modify filament and network mechanics. *J. Mol. Biol.* 2010;397:1188–98.
- [41] Bergman JEH, Veenstra-Knol HE, van Essen AJ, van Ravenswaaij CMA, Dunnen den WFA, van den Wijngaard A, Peter van Tintelen J. Two related Dutch families with a clinically variable presentation of cardioskeletal myopathy caused by a novel S13F mutation in the desmin gene. *European Journal of Medical Genetics* 2007;50:355–66.
- [42] Pica EC, Kathirvel P, Pramono ZAD, Lai P-S, Yee W-C. Characterization of a novel S13F desmin mutation associated with desmin myopathy and heart block in a Chinese family. *Neuromuscul Disord* 2008;18:178–82.

- [43] Spaendonck-Zwarts KY, Kooi AJ, Berg MP, Ippel EF, Boven LG, Yee WC, Wijngaard A, Brusse E, Hoogendijk JE, Doevendans PA, Visser M, Jongbloed JDH, Tintelen JP. Recurrent and founder mutations in the Netherlands: the cardiac phenotype of DES founder mutations p.S13F and p.N342D. *Neth Heart J* 2011.
- [44] Arbustini E, Pasotti M, Pilotto A, Pellegrini C, Grasso M, Previtali S, Repetto A, Bellini O, Azan G, Scaffino M. Desmin accumulation restrictive cardiomyopathy and atrioventricular block associated with desmin gene defects. *European Journal of Heart Failure* 2006;8:477–83.
- [45] Taylor MRG, Slavov D, Ku L, Di Lenarda A, Sinagra G, Carniel E, Haubold K, Boucek MM, Ferguson D, Graw SL, Zhu X, Cavanaugh J, Sucharov CC, Long CS, Bristow MR, Lavori P, Mestroni L, for the Familial Cardiomyopathy Registry and the BEST (Beta-Blocker Evaluation of Survival Trial) DNA Bank. Prevalence of Desmin Mutations in Dilated Cardiomyopathy. *Circulation* 2007.
- [46] He Y, Zhang Z, Hong D, Dai Q, Jiang T. Myocardial fibrosis in desmin-related hypertrophic cardiomyopathy. *Journal of Cardiovascular Magnetic Resonance* 2010;12:68.
- [47] Ariza A, Coll J, Fernández-Figueras MT, López MD, Mate JL, García O, Fernández-Vasalo A, Navas-Palacios JJ. Desmin myopathy: a multisystem disorder involving skeletal, cardiac, and smooth muscle. *Hum. Pathol.* 1995;26:1032–7.
- [48] Muñoz-Mármol AM, Strasser G, Isamat M, Coulombe PA, Yang Y, Roca X, Vela E, Mate JL, Coll J, Fernández-Figueras MT, Navas-Palacios JJ, Ariza A, Fuchs E. A dysfunctional desmin mutation in a patient with severe generalized myopathy. *Proc. Natl. Acad. Sci. U.S.A.* 1998;95:11312–7.
- [49] Bär H, Mücke N, Kostareva A, Sjöberg G, Aepli U, Herrmann H. Severe muscle disease-causing desmin mutations interfere with in vitro filament assembly at distinct stages. *Proc. Natl. Acad. Sci. U.S.A.* 2005;102:15099–104.
- [50] Goudeau B, Rodrigues-Lima F, Fischer D, Casteras-Simon M, Sambuughin N, de Visser M, Laforêt P, Ferrer X, Chapon F, Sjöberg G, Kostareva A, Sejersen T, Dalakas MC, Goldfarb LG, Vicart P. Variable pathogenic potentials of mutations located in the desmin alpha-helical domain. *Hum. Mutat.* 2006;27:906–13.
- [51] Park KY, Dalakas MC, Goebel HH, Ferrans VJ, Semino-Mora C, Litvak S, Takeda K, Goldfarb LG. Desmin splice variants causing cardiac and skeletal myopathy. *J. Med. Genet.* 2000;37:851–7.
- [52] Dalakas MC, Park KY, Semino-Mora C, Lee HS, Sivakumar K, Goldfarb LG. Desmin myopathy, a skeletal myopathy with cardiomyopathy caused by mutations in the desmin gene. *N. Engl. J. Med.* 2000;342:770–80.
- [53] Clemen CS, Fischer D, Reimann J, Eichinger L, Müller CR, Müller HD, Goebel HH, Schröder R. How much mutant protein is needed to cause a protein aggregate myopathy in vivo? Lessons from an exceptional desminopathy. *Hum. Mutat.* 2009;30:E490–9.
- [54] Schröder R, Goudeau B, Simon M, Fischer D, Eggermann T, Clemen C, Li Z, Reimann J, Xue Z, Rudnik-Schoneborn S, Zerres K, van der Ven P, Furst D, Kunz W, Vicart P. On noxious desmin: functional effects of a novel heterozygous desmin insertion mutation on the extrasarcomeric desmin cytoskeleton and mitochondria. *Hum. Mol. Genet.* 2003;12:657–69.

- [55] Vrabie A, Goldfarb LG, Shatunov A, Nägele A, Fritz P, Kaczmarek I, Goebel HH. The enlarging spectrum of desminopathies: new morphological findings, eastward geographic spread, novel exon 3 desmin mutation. *Acta Neuropathol.* 2005;109:411–7.
- [56] Goldfarb LG, Park KY, Cervenáková L, Gorokhova S, Lee HS, Vasconcelos O, Nagle JW, Semino-Mora C, Sivakumar K, Dalakas MC. Missense mutations in desmin associated with familial cardiac and skeletal myopathy. *Nat. Genet.* 1998;19:402–3.
- [57] Yuri T, Miki K, Tsukamoto R, Shinde A, Kusaka H, Tsubura A. Autopsy case of desminopathy involving skeletal and cardiac muscle. *Pathol Int* 2007;57:32–6.
- [58] Sjöberg G, Saavedra-Matiz CA, Rosen DR, Wijsman EM, Borg K, Horowitz SH, Sejersen T. A missense mutation in the desmin rod domain is associated with autosomal dominant distal myopathy, and exerts a dominant negative effect on filament formation. *Hum. Mol. Genet.* 1999;8:2191–8.
- [59] Carlsson L, Fischer C, Sjöberg G, Robson RM, Sejersen T, Thornell L-E. Cytoskeletal derangements in hereditary myopathy with a desmin L345P mutation. *Acta Neuropathol.* 2002;104:493–504.
- [60] Bär H, Fischer D, Goudeau B, Kley RA, Clemen CS, Vicart P, Herrmann H, Vorgerd M, Schröder R. Pathogenic effects of a novel heterozygous R350P desmin mutation on the assembly of desmin intermediate filaments in vivo and in vitro. *Hum. Mol. Genet.* 2005;14:1251–60.
- [61] Fidzianska A, Kotowicz J, Sadowska M, Goudeau B, Walczak E, Vicart P, Hausmanowa-Petrusewicz I. A novel desmin R355P mutation causes cardiac and skeletal myopathy. *Neuromuscul Disord* 2005;15:525–31.
- [62] Dagvadorj A, Goudeau B, Hilton-Jones D, Blancato JK, Shatunov A, Simon-Casteras M, Squier W, Nagle JW, Goldfarb LG, Vicart P. Respiratory insufficiency in desminopathy patients caused by introduction of proline residues in desmin c-terminal alpha-helical segment. *Muscle Nerve* 2003;27:669–75.
- [63] Kaminska A, Strelkov SV, Goudeau B, Olivé M, Dagvadorj A, Fidzianska A, Simon-Casteras M, Shatunov A, Dalakas MC, Ferrer I, Kwiecinski H, Vicart P, Goldfarb LG. Small deletions disturb desmin architecture leading to breakdown of muscle cells and development of skeletal or cardioskeletal myopathy. *Hum. Genet.* 2004;114:306–13.
- [64] Olivé M, Goldfarb L, Moreno D, Laforet E, Dagvadorj A, Sambuughin N, Martínez-Matos JA, Martínez F, Alió J, Farrero E, Vicart P, Ferrer I. Desmin-related myopathy: clinical, electrophysiological, radiological, neuropathological and genetic studies. *J. Neurol. Sci.* 2004;219:125–37.
- [65] Olivé M, Armstrong J, Miralles F, Pou A, Fardeau M, Gonzalez L, Martínez F, Fischer D, Martínez-Matos JA, Shatunov A, Goldfarb L, Ferrer I. Phenotypic patterns of desminopathy associated with three novel mutations in the desmin gene. *Neuromuscul Disord* 2007;17:443–50.
- [66] Arias M, Pardo J, Blanco-Arias P, Sobrido M-J, Arias S, Dapena D, Carracedo Á, Goldfarb LG, Navarro C. Distinct phenotypic features and gender-specific disease manifestations in a Spanish family with desmin L370P mutation. *Neuromuscul Disord* 2006;16:498–503.

- [67] Strach K, Sommer T, Grohé C, Meyer C, Fischer D, Walter MC, Vorgerd M, Reilich P, Bär H, Reimann J, Reuner U, Germing A, Goebel HH, Lochmüller H, Wintersperger B, Schröder R. Clinical, genetic, and cardiac magnetic resonance imaging findings in primary desminopathies. *Neuromuscul Disord* 2008;18:475–82.
- [68] Sugawara M, Kato K, Komatsu M, Wada C, Kawamura K, Shindo S, Yoshioka N, Tanaka K, Watanabe S, Toyoshima I. A novel de novo mutation in the desmin gene causes desmin myopathy with toxic aggregates. *Neurology* 2000;55:986–90.
- [69] Goudeau B, Dagvadorj A, Rodrigues-Lima F, Nédellec P, Casteras-Simon M, Perret E, Langlois S, Goldfarb L, Vicart P. Structural and functional analysis of a new desmin variant causing desmin-related myopathy. *Hum. Mutat.* 2001;18:388–96.
- [70] Dagvadorj A, Oliv M, Urtizberea J-A, Halle M, Shatunov A, B nneemann C, Park K-Y, Goebel HH, Ferrer I, Vicart P, Dalakas MC, Goldfarb LG. A series of West European patients with severe cardiac and skeletal myopathy associated with a de novo R406W mutation in desmin. *J. Neurol.* 2004;251:143–9.
- [71] Pruszczyk P, Kostera-Pruszczyk A, Shatunov A, Goudeau B, Dramińska A, Takeda K, Sambuughin N, Vicart P, Strelkov SV, Goldfarb LG, Kaminska A. Restrictive cardiomyopathy with atrioventricular conduction block resulting from a desmin mutation. *International Journal of Cardiology* 2007;117:244–53.
- [72] Li D, Tapscoft T, Gonzalez O, Burch PE, Quiñones MA, Zoghbi WA, Hill R, Bachinski LL, Mann DL, Roberts R. Desmin mutation responsible for idiopathic dilated cardiomyopathy. *Circulation* 1999;100:461–4.
- [73] Miyamoto Y. Frequency and clinical characteristics of dilated cardiomyopathy caused by desmin gene mutation in a Japanese population. *European Heart Journal* 2001;22:2284–9.
- [74] Dalakas MC, Dagvadorj A, Goudeau B, Park K-Y, Takeda K, Simon-Casteras M, Vasconcelos O, Sambuughin N, Shatunov A, Nagle JW, Sivakumar K, Vicart P, Goldfarb LG. Progressive skeletal myopathy, a phenotypic variant of desmin myopathy associated with desmin mutations. *Neuromuscul Disord* 2003;13:252–8.
- [75] Muntoni F. Disease severity in dominant Emery Dreifuss is increased by mutations in both emerin and desmin proteins. *Brain* 2006;129:1260–8.
- [76] Conover GM, Henderson SN, Gregorio CC. A myopathy-linked desmin mutation perturbs striated muscle actin filament architecture. *Mol Biol Cell* 2009;20:834–45.
- [77] Li Z, Colucci-Guyon E, Pinçon-Raymond M, Mericskay M, Pournin S, Paulin D, Babinet C. Cardiovascular lesions and skeletal myopathy in mice lacking desmin. *Dev. Biol.* 1996;175:362–6.
- [78] Milner DJ, Weitzer G, Tran D, Bradley A, Capetanaki Y. Disruption of muscle architecture and myocardial degeneration in mice lacking desmin. *J. Cell Biol.* 1996;134:1255–70.
- [79] Balogh J, Mericskay M, Li Z, Paulin D, Arner A. Hearts from mice lacking desmin have a myopathy with impaired active force generation and unaltered wall compliance. *Cardiovasc. Res.* 2002;53:439–50.
- [80] Capetanaki Y. Desmin cytoskeleton: a potential regulator of muscle mitochondrial behavior and function. *Trends Cardiovasc. Med.* 2002;12:339–48.

- [81] Milner DJ, Mavroidis M, Weisleder N, Capetanaki Y. Desmin cytoskeleton linked to muscle mitochondrial distribution and respiratory function. *J. Cell Biol.* 2000;150:1283–98.
- [82] Li Z, Mericskay M, Agbulut O, Butler-Browne G, Carlsson L, Thornell LE, Babinet C, Paulin D. Desmin is essential for the tensile strength and integrity of myofibrils but not for myogenic commitment, differentiation, and fusion of skeletal muscle. *J. Cell Biol.* 1997;139:129–44.
- [83] Wang X, Osinska H, Dorn GW, Nieman M, Lorenz JN, Gerdes AM, Witt S, Kimball T, Gulick J, Robbins J. Mouse model of desmin-related cardiomyopathy. *Circulation* 2001;103:2402–7.
- [84] Groenen PJ, Merck KB, de Jong WW, Bloemendal H. Structure and modifications of the junior chaperone alpha-crystallin. From lens transparency to molecular pathology. *Eur. J. Biochem.* 1994;225:1–19.
- [85] Iwaki T, Kume-Iwaki A, Liem RK, Goldman JE. Alpha B-crystallin is expressed in non-lenticular tissues and accumulates in Alexander's disease brain. *Cell* 1989;57:71–8.
- [86] Bhat SP, Nagineri CN. alpha B subunit of lens-specific protein alpha-crystallin is present in other ocular and non-ocular tissues. *Biochem Biophys Res Commun* 1989;158:319–25.
- [87] Longoni S, James P, Chiesi M. Cardiac alpha-crystallin. I. Isolation and identification. *Mol. Cell. Biochem.* 1990;99:113–20.
- [88] Atomi Y, Toro K, Masuda T, Hatta H. Fiber-type-specific alphaB-crystallin distribution and its shifts with T(3) and PTU treatments in rat hindlimb muscles. *J. Appl. Physiol.* 2000;88:1355–64.
- [89] Leach IH, Tsang ML, Church RJ, Lowe J. Alpha-B crystallin in the normal human myocardium and cardiac conducting system. *J. Pathol.* 1994;173:255–60.
- [90] Djabali K, de Néchaud B, Landon F, Portier MM. AlphaB-crystallin interacts with intermediate filaments in response to stress. *J Cell Sci* 1997;110 (Pt 21):2759–69.
- [91] Nicholl ID, Quinlan RA. Chaperone activity of alpha-crystallins modulates intermediate filament assembly. *Embo J.* 1994;13:945–53.
- [92] Plater ML, Goode D, Crabbe MJ. Effects of site-directed mutations on the chaperone-like activity of alphaB-crystallin. *J Biol Chem* 1996;271:28558–66.
- [93] Horwitz J. Alpha-crystallin can function as a molecular chaperone. *Proc. Natl. Acad. Sci. U.S.A.* 1992;89:10449–53.
- [94] Raman B, Rao CM. Chaperone-like activity and quaternary structure of alpha-crystallin. *J Biol Chem* 1994;269:27264–8.
- [95] Berengian AR, Parfenova M, Mchaourab HS. Site-directed spin labeling study of subunit interactions in the alpha-crystallin domain of small heat-shock proteins. Comparison of the oligomer symmetry in alphaA-crystallin, HSP 27, and HSP 16.3. *J Biol Chem* 1999;274:6305–14.
- [96] Head MW, Corbin E, Goldman JE. Coordinate and independent regulation of alpha B-crystallin and hsp27 expression in response to physiological stress. *J. Cell. Physiol.* 1994;159:41–50.
- [97] Clark AR, Naylor CE, Bagnérís C, Keep NH, Slingsby C. Crystal structure of R120G disease mutant of human α B-crystallin domain dimer shows closure of a groove. *J. Mol. Biol.* 2011;408:118–34.

- [98] Bova MP, Yaron O, Huang Q, Ding L, Haley DA, Stewart PL, Horwitz J. Mutation R120G in alphaB-crystallin, which is linked to a desmin-related myopathy, results in an irregular structure and defective chaperone-like function. *Proc. Natl. Acad. Sci. U.S.A.* 1999;96:6137–42.
- [99] Treweek TM, Rekas A, Lindner RA, Walker MJ, Aquilina JA, Robinson CV, Horwitz J, Perng MD, Quinlan RA, Carver JA. R120G alphaB-crystallin promotes the unfolding of reduced alpha-lactalbumin and is inherently unstable. *Febs J.* 2005;272:711–24.
- [100] Perng MD, Cairns L, van Den IJssel P, Prescott A, Hutcheson AM, Quinlan RA. Intermediate filament interactions can be altered by HSP27 and alphaB-crystallin. *J Cell Sci* 1999;112 (Pt 13):2099–112.
- [101] Perng MD, Wen SF, van den IJssel P, Prescott AR, Quinlan RA. Desmin aggregate formation by R120G alphaB-crystallin is caused by altered filament interactions and is dependent upon network status in cells. *Mol Biol Cell* 2004;15:2335–46.
- [102] Berry V, Francis P, Reddy MA, Collyer D, Vithana E, MacKay I, Dawson G, Carey AH, Moore A, Bhattacharya SS, Quinlan RA. Alpha-B crystallin gene (CRYAB) mutation causes dominant congenital posterior polar cataract in humans. *Am. J. Hum. Genet.* 2001;69:1141–5.
- [103] Liu Y, Zhang X, Luo L, Wu M, Zeng R, Cheng G, Hu B, Liu B, Liang JJ, Shang F. A novel alphaB-crystallin mutation associated with autosomal dominant congenital lamellar cataract. *Invest. Ophthalmol. Vis. Sci.* 2006;47:1069–75.
- [104] Liu M, Ke T, Wang Z, Yang Q, Chang W, Jiang F, Tang Z, Li H, Ren X, Wang X, Wang T, Li Q, Yang J, Liu J, Wang QK. Identification of a CRYAB mutation associated with autosomal dominant posterior polar cataract in a Chinese family. *Invest. Ophthalmol. Vis. Sci.* 2006;47:3461–6.
- [105] Devi RR, Yao W, Vijayalakshmi P, Sergeev YV, Sundaresan P, Hejtmancik JF. Crystallin gene mutations in Indian families with inherited pediatric cataract. *Mol. Vis.* 2008;14:1157–70.
- [106] Safieh LA, Khan AO, Alkuraya FS. Identification of a novel CRYAB mutation associated with autosomal recessive juvenile cataract in a Saudi family. *Mol. Vis.* 2009;15:980–4.
- [107] Chen Q, Ma J, Yan M, Mothobi ME, Liu Y, Zheng F. A novel mutation in CRYAB associated with autosomal dominant congenital nuclear cataract in a Chinese family. *Mol. Vis.* 2009;15:1359–65.
- [108] Selcen D, Engel AG. Myofibrillar myopathy caused by novel dominant negative alpha B-crystallin mutations. *Ann. Neurol.* 2003;54:804–10.
- [109] Del Bigio MR, Chudley AE, Sarnat HB, Campbell C, Goobie S, Chodirker BN, Selcen D. Infantile muscular dystrophy in Canadian aboriginals is an α B-crystallinopathy. *Ann. Neurol.* 2011;69:866–71.
- [110] Forrest KML, Al-Sarraj S, Sewry C, Buk S, Tan SV, Pitt M, Durward A, McDougall M, Irving M, Hanna MG, Matthews E, Sarkozy A, Hudson J, Barresi R, Bushby K, Jungbluth H, Wraige E. Infantile onset myofibrillar myopathy due to recessive CRYAB mutations. *Neuromuscul Disord* 2011;21:37–40.
- [111] Reilich P, Schoser B, Schramm N, Krause S, Schessl J, Kress W, Müller-Höcker J, Walter MC, Lochmüller H. The p.G154S mutation of the alpha-B crystallin gene (CRYAB) causes late-onset distal myopathy. *Neuromuscul Disord* 2010;20:255–9.

- [112] Pilotto A, Marziliano N, Pasotti M, Grasso M, Costante AM, Arbustini E. α B-crystallin mutation in dilated cardiomyopathies: low prevalence in a consecutive series of 200 unrelated probands. *Biochem Biophys Res Commun* 2006;346:1115–7.
- [113] Inagaki N, Hayashi T, Arimura T, Koga Y, Takahashi M, Shibata H, Teraoka K, Chikamori T, Yamashina A, Kimura A. α B-crystallin mutation in dilated cardiomyopathy. *Biochem Biophys Res Commun* 2006;342:379–86.
- [114] Sacconi S, Féasson L, Antoine JC, Pécheux C, Bernard R, Cobo AM, Casarin A, Salviati L, Desnuelle C, Urtizberea A. A novel CRYAB mutation resulting in multisystemic disease. *Neuromuscul Disord* 2012;22:66–72.
- [115] Vicart P, Caron A, Guicheney P, Li Z, Prévost MC, Faure A, Chateau D, Chapon F, Tomé F, Dupret JM, Paulin D, Fardeau M. A missense mutation in the α B-crystallin chaperone gene causes a desmin-related myopathy. *Nat. Genet.* 1998;20:92–5.
- [116] Kumar LV, Ramakrishna T, Rao CM. Structural and functional consequences of the mutation of a conserved arginine residue in α A and α B crystallins. *J Biol Chem* 1999;274:24137–41.
- [117] Perng MD, Muchowski PJ, van Den IJssel P, Wu GJ, Hutcheson AM, Clark JI, Quinlan RA. The cardiomyopathy and lens cataract mutation in α B-crystallin alters its protein structure, chaperone activity, and interaction with intermediate filaments in vitro. *J Biol Chem* 1999;274:33235–43.
- [118] Wang X, Osinska H, Klevitsky R, Gerdes AM, Nieman M, Lorenz J, Hewett T, Robbins J. Expression of R120G- α B-crystallin causes aberrant desmin and α B-crystallin aggregation and cardiomyopathy in mice. *Circ. Res.* 2001;89:84–91.
- [119] Sanbe A, Osinska H, Saffitz JE, Glabe CG, Kaye R, Maloyan A, Robbins J. Desmin-related cardiomyopathy in transgenic mice: a cardiac amyloidosis. *Proc. Natl. Acad. Sci. U.S.A.* 2004;101:10132–6.
- [120] Maloyan A, Sanbe A, Osinska H, Westfall M, Robinson D, Imahashi K-I, Murphy E, Robbins J. Mitochondrial dysfunction and apoptosis underlie the pathogenic process in α B-crystallin desmin-related cardiomyopathy. *Circulation* 2005;112:3451–61.
- [121] Engelsman den J, Gerrits D, de Jong WW, Robbins J, Kato K, Boelens WC. Nuclear import of α B-crystallin is phosphorylation-dependent and hampered by hyperphosphorylation of the myopathy-related mutant R120G. *J Biol Chem* 2005;280:37139–48.
- [122] Andley UP, Hamilton PD, Ravi N, Weihl CC. A knock-in mouse model for the R120G mutation of α B-crystallin recapitulates human hereditary myopathy and cataracts. *PLoS ONE* 2011;6:e17671.
- [123] Simon S, Michiel M, Skouri-Panet F, Lechaire JP, Vicart P, Tardieu A. Residue R120 is essential for the quaternary structure and functional integrity of human α B-crystallin. *Biochemistry* 2007;46:9605–14.
- [124] Hayes VH, Devlin G, Quinlan RA. Truncation of α B-crystallin by the myopathy-causing Q151X mutation significantly destabilizes the protein leading to aggregate formation in transfected cells. *J Biol Chem* 2008;283:10500–12.
- [125] Koh TJ, Escobedo J. Cytoskeletal disruption and small heat shock protein translocation immediately after lengthening contractions. *Am. J. Physiol., Cell Physiol.* 2004;286:C713–22.

- [126] Kamradt MC, Chen F, Sam S, Cryns VL. The small heat shock protein alpha B-crystallin negatively regulates apoptosis during myogenic differentiation by inhibiting caspase-3 activation. *J Biol Chem* 2002;277:38731–6.
- [127] Li DW-C, Liu J-P, Mao Y-W, Xiang H, Wang J, Ma W-Y, Dong Z, Pike HM, Brown RE, Reed JC. Calcium-activated RAF/MEK/ERK signaling pathway mediates p53-dependent apoptosis and is abrogated by alpha B-crystallin through inhibition of RAS activation. *Mol Biol Cell* 2005;16:4437–53.
- [128] Adhikari AS, Singh BN, Rao KS, Rao CM. α B-crystallin, a small heat shock protein, modulates NF- κ B activity in a phosphorylation-dependent manner and protects muscle myoblasts from TNF- α induced cytotoxicity. *Biochim. Biophys. Acta* 2011;1813:1532–42.
- [129] Brady JP, Garland DL, Green DE, Tamm ER, Giblin FJ, Wawrousek EF. AlphaB-crystallin in lens development and muscle integrity: a gene knockout approach. *Invest. Ophthalmol. Vis. Sci.* 2001;42:2924–34.
- [130] Moyano JV, Evans JR, Chen F, Lu M, Werner ME, Yehiely F, Diaz LK, Turbin D, Karaca G, Wiley E, Nielsen TO, Perou CM, Cryns VL. AlphaB-crystallin is a novel oncoprotein that predicts poor clinical outcome in breast cancer. *J. Clin. Invest.* 2006;116:261–70.
- [131] Goplen D, Bougnaud S, Rajcevic U, Bøe SO, Skaftnesmo KO, Voges J, Enger PØ, Wang J, Tysnes BB, Laerum OD, Niclou S, Bjerkvig R. α B-crystallin is elevated in highly infiltrative apoptosis-resistant glioblastoma cells. *Am J Pathol* 2010;177:1618–28.
- [132] Chiesi M, Longoni S, Limbruno U. Cardiac alpha-crystallin. III. Involvement during heart ischemia. *Mol. Cell. Biochem.* 1990;97:129–36.
- [133] van Noort JM, van Sechel AC, Bajramovic JJ, Ouagmiri el M, Polman CH, Lassmann H, Ravid R. The small heat-shock protein alpha B-crystallin as candidate autoantigen in multiple sclerosis. *Nature* 1995;375:798–801.
- [134] Renkawek K, Voorter CE, Bosman GJ, van Workum FP, de Jong WW. Expression of alpha B-crystallin in Alzheimer's disease. *Acta Neuropathol.* 1994;87:155–60.
- [135] Chávez Zobel AT, Loranger A, Marceau N, Thériault JR, Lambert H, Landry J. Distinct chaperone mechanisms can delay the formation of aggregates by the myopathy-causing R120G alphaB-crystallin mutant. *Hum. Mol. Genet.* 2003;12:1609–20.
- [136] Hishiya A, Salman MN, Carra S, Kampinga HH, Takayama S. BAG3 directly interacts with mutated alphaB-crystallin to suppress its aggregation and toxicity. *PLoS ONE* 2011;6:e16828.
- [137] Ito H, Kamei K, Iwamoto I, Inaguma Y, Kato K. Regulation of the levels of small heat-shock proteins during differentiation of C2C12 cells. *Exp Cell Res* 2001;266:213–21.
- [138] Sugiyama Y, Suzuki A, Kishikawa M, Akutsu R, Hirose T, Waye MM, Tsui SK, Yoshida S, Ohno S. Muscle develops a specific form of small heat shock protein complex composed of MKBP/HSPB2 and HSPB3 during myogenic differentiation. *J Biol Chem* 2000;275:1095–104.
- [139] Singh BN, Rao KS, Rao CM. Ubiquitin-proteasome-mediated degradation and synthesis of MyoD is modulated by alphaB-crystallin, a small heat shock protein, during muscle differentiation. *Biochim. Biophys. Acta* 2010;1803:288–99.

- [140] Reilich P, Krause S, Schramm N, Klutzny U, Bulst S, Zehetmayer B, Schneiderat P, Walter MC, Schoser B, Lochmüller H. A novel mutation in the myotilin gene (MYOT) causes a severe form of limb girdle muscular dystrophy 1A (LGMD1A). *J. Neurol.* 2011;258:1437–44.
- [141] Hauser MA, Conde CB, Kowaljew V, Zeppa G, Taratuto AL, Torian UM, Vance J, Pericak-Vance MA, Speer MC, Rosa AL. myotilin Mutation found in second pedigree with LGMD1A. *Am. J. Hum. Genet.* 2002;71:1428–32.
- [142] Shalaby S, Mitsuhashi H, Matsuda C, Minami N, Noguchi S, Nonaka I, Nishino I, Hayashi YK. Defective myotilin homodimerization caused by a novel mutation in MYOT exon 9 in the first Japanese limb girdle muscular dystrophy 1A patient. *J. Neuropathol. Exp. Neurol.* 2009;68:701–7.
- [143] Selcen D, Engel AG. Mutations in myotilin cause myofibrillar myopathy. *Neurology* 2004;62:1363–71.
- [144] Foroud T. A mutation in myotilin causes spheroid body myopathy. *Neurology* 2005;65:1936–40.
- [145] McNeill A, Birchall D, Straub V, Goldfarb L, Reilich P, Walter MC, Schramm N, Lochmüller H, Chinnery PF. Lower Limb Radiology of Distal Myopathy due to the S60F Myotilin Mutation. *Eur Neurol* 2009;62:161–6.
- [146] Mykkanen OM, Grönholm M, Rönty M, Lalowski M, Salmikangas P, Suila H, Carpen O. Characterization of human palladin, a microfilament-associated protein. *Mol Biol Cell* 2001;12:3060–73.
- [147] Parast MM, Otey CA. Characterization of palladin, a novel protein localized to stress fibers and cell adhesions. *J. Cell Biol.* 2000;150:643–56.
- [148] Olivé M, Goldfarb LG, Shatunov A, Fischer D, Ferrer I. Myotilinopathy: refining the clinical and myopathological phenotype. *Brain* 2005;128:2315–26.
- [149] Berciano J, Gallardo E, Domínguez-Perles R, Gallardo E, García A, García-Barredo R, Combarros O, Infante J, Illa I. Autosomal-dominant distal myopathy with a myotilin S55F mutation: sorting out the phenotype. *J. Neurol. Neurosurg. Psychiatr.* 2008;79:205–8.
- [150] Gamez J, Armstrong J, Shatunov A, Selva-O'Callaghan A, Dominguez-Oronoz R, Ortega A, Goldfarb L, Ferrer I, Olivé M. Generalized muscle pseudo-hypertrophy and stiffness associated with the myotilin Ser55Phe mutation: a novel myotilinopathy phenotype? *J. Neurol. Sci.* 2009;277:167–71.
- [151] Garvey SM, Miller SE, Claflin DR, Faulkner JA, Hauser MA. Transgenic mice expressing the myotilin T57I mutation unite the pathology associated with LGMD1A and MFM. *Hum. Mol. Genet.* 2006;15:2348–62.
- [152] Pénisson-Besnier I, Talvinen K, Dumez C, Vihola A, Dubas F, Fardeau M, Hackman P, Carpen O, Udd B. Myotilinopathy in a family with late onset myopathy. *Neuromuscul Disord* 2006;16:427–31.
- [153] Salmikangas P, Mykkanen OM, Grönholm M, Heiska L, Kere J, Carpen O. Myotilin, a novel sarcomeric protein with two Ig-like domains, is encoded by a candidate gene for limb-girdle muscular dystrophy. *Hum. Mol. Genet.* 1999;8:1329–36.
- [154] Mologni L, Moza M, Lalowski MM, Carpen O. Characterization of mouse myotilin and its promoter. *Biochem Biophys Res Commun* 2005;329:1001–9.

- [155] Schroder R, Reimann J, Salmikangas P, Clemen CS, Hayashi YK, Nonaka I, Arahata K, Carpén O. Beyond LGMD1A: myotilin is a component of central core lesions and nemaline rods. *Neuromuscul Disord* 2003;13:451–5.
- [156] Wang J, Dube DK, Mittal B, Sanger JM, Sanger JW. Myotilin dynamics in cardiac and skeletal muscle cells. *Cytoskeleton (Hoboken)* 2011;68:661–70.
- [157] Gontier Y, Taivainen A, Fontao L, Sonnenberg A, van der Flier A, Carpén O, Faulkner G, Borradori L. The Z-disc proteins myotilin and FATZ-1 interact with each other and are connected to the sarcolemma via muscle-specific filamins. *J Cell Sci* 2005;118:3739–49.
- [158] Nandelstadh von P, Ismail M, Gardin C, Suila H, Zara I, Belgrano A, Valle G, Carpén O, Faulkner G. A class III PDZ binding motif in the myotilin and FATZ families binds enigma family proteins: a common link for Z-disc myopathies. *Mol. Cell. Biol.* 2009;29:822–34.
- [159] van der Ven PF, Wiesner S, Salmikangas P, Auerbach D, Himmel M, Kempa S, Hayess K, Pacholsky D, Taivainen A, Schroder R, Carpén O, Furst DO. Indications for a novel muscular dystrophy pathway. gamma-filamin, the muscle-specific filamin isoform, interacts with myotilin. *J. Cell Biol.* 2000;151:235–48.
- [160] Witt SH, Granzier H, Witt CC, Labeit S. MURF-1 and MURF-2 Target a Specific Subset of Myofibrillar Proteins Redundantly: Towards Understanding MURF-dependent Muscle Ubiquitination. *J. Mol. Biol.* 2005;350:713–22.
- [161] Salmikangas P, van der Ven PFM, Lalowski M, Taivainen A, Zhao F, Suila H, Schröder R, Lappalainen P, Fürst DO, Carpén O. Myotilin, the limb-girdle muscular dystrophy 1A (LGMD1A) protein, cross-links actin filaments and controls sarcomere assembly. *Hum. Mol. Genet.* 2003;12:189–203.
- [162] Nandelstadh von P, Grönholm M, Moza M, Lamberg A, Savilahti H, Carpén O. Actin-organising properties of the muscular dystrophy protein myotilin. *Exp Cell Res* 2005;310:131–9.
- [163] Moza M, Mologni L, Trokovic R, Faulkner G, Partanen J, Carpén O. Targeted deletion of the muscular dystrophy gene myotilin does not perturb muscle structure or function in mice. *Mol. Cell. Biol.* 2007;27:244–52.
- [164] Ochala J, Carpén O, Larsson L. Maintenance of muscle mass, fiber size, and contractile function in mice lacking the Z-disc protein myotilin. *Ups. J. Med. Sci.* 2009;114:235–41.
- [165] Barrachina M, Moreno J, Juvés S, Moreno D, Olivé M, Ferrer I. Target genes of neuron-restrictive silencer factor are abnormally up-regulated in human myotilinopathy. *Am J Pathol* 2007;171:1312–23.
- [166] Janué A, Olivé M, Ferrer I. Oxidative stress in desminopathies and myotilinopathies: a link between oxidative damage and abnormal protein aggregation. *Brain Pathol.* 2007;17:377–88.
- [167] Olive M, van Leeuwen FW, Janué A, Moreno D, Torrejón-Escribano B, Ferrer I. Expression of mutant ubiquitin (UBB +1) and p62 in myotilinopathies and desminopathies. *Neuropathol Appl Neurobiol* 2007;0:071011095837005–???
- [168] Goll DE, Neti G, Mares SW, Thompson VF. Myofibrillar protein turnover: The proteasome and the calpains. *Journal of Animal Science* 2007;86:E19–E35.

- [169] Nandelstadh von P, Soliymani R, Baumann M, Carpén O. Analysis of myotilin turnover provides mechanistic insight into the role of myotilinopathy-causing mutations. *Biochem. J.* 2011;436:113–21.
- [170] Faulkner G, Pallavicini A, Formentin E, Comelli A, Ievolella C, Trevisan S, Bortoletto G, Scannapieco P, Salamon M, Mouly V, Valle G, Lanfranchi G. ZASP: a new Z-band alternatively spliced PDZ-motif protein. *J. Cell Biol.* 1999;146:465–75.
- [171] Zhou Q, Ruiz-Lozano P, Martone ME, Chen J. Cypher, a striated muscle-restricted PDZ and LIM domain-containing protein, binds to alpha-actinin-2 and protein kinase C. *J Biol Chem* 1999;274:19807–13.
- [172] Passier R, Richardson JA, Olson EN. Oracle, a novel PDZ-LIM domain protein expressed in heart and skeletal muscle. *Mech Develop* 2000;92:277–84.
- [173] Guy PM, Kenny DA, Gill GN. The PDZ domain of the LIM protein enigma binds to beta-tropomyosin. *Mol Biol Cell* 1999;10:1973–84.
- [174] Pomiès P, Macalma T, Beckerle MC. Purification and characterization of an alpha-actinin-binding PDZ-LIM protein that is up-regulated during muscle differentiation. *J Biol Chem* 1999;274:29242–50.
- [175] Arimura T, Hayashi T, Terada H, Lee S-Y, Zhou Q, Takahashi M, Ueda K, Nouchi T, Hohda S, Shibutani M, Hirose M, Chen J, Park J-E, Yasunami M, Hayashi H, Kimura A. A Cypher/ZASP mutation associated with dilated cardiomyopathy alters the binding affinity to protein kinase C. *J Biol Chem* 2004;279:6746–52.
- [176] Theis JL, Bos JM, Bartleson VB, Will ML, Binder J, Vatta M, Towbin JA, Gersh BJ, Ommen SR, Ackerman MJ. Echocardiographic-determined septal morphology in Z-disc hypertrophic cardiomyopathy. *Biochem Biophys Res Commun* 2006;351:896–902.
- [177] Selcen D, Engel AG. Mutations in ZASP define a novel form of muscular dystrophy in humans. *Ann. Neurol.* 2005;57:269–76.
- [178] Cai H, Yabe I, Sato K, Kano T, Nakamura M, Hozen H, Sasaki H. Clinical, pathological, and genetic mutation analysis of sporadic inclusion body myositis in Japanese people. *J. Neurol.* 2012.
- [179] Au Y, Atkinson RA, Guerrini R, Kelly G, Joseph C, Martin SR, Muskett FW, Pallavicini A, Faulkner G, Pastore A. Solution structure of ZASP PDZ domain; implications for sarcomere ultrastructure and enigma family redundancy. *Structure* 2004;12:611–22.
- [180] Klaavuniemi T, Kelloniemi A, Ylännä J. The ZASP-like motif in actinin-associated LIM protein is required for interaction with the alpha-actinin rod and for targeting to the muscle Z-line. *J Biol Chem* 2004;279:26402–10.
- [181] Klaavuniemi T, Ylännä J. Zasp/Cypher internal ZM-motif containing fragments are sufficient to co-localize with alpha-actinin - Analysis of patient mutations. *Exp Cell Res* 2006;312:1299–311.
- [182] Frey N, Olson E. Calsarcin-3, a novel skeletal muscle-specific member of the calsarcin family, interacts with multiple Z-disc proteins. *J Biol Chem* 2002;277:13998–4004.
- [183] McKeown CR, Han H-F, Beckerle MC. Molecular characterization of the *Caenorhabditis elegans* ALP/Enigma gene *alp-1*. *Dev Dyn* 2006;235:530–8.
- [184] Jani K, Schöck F. Zasp is required for the assembly of functional integrin adhesion sites. *J. Cell Biol.* 2007;179:1583–97.

- [185] Benna C, Peron S, Rizzo G, Faulkner G, Megighian A, Perini G, Tognon G, Valle G, Reggiani C, Costa R, Zordan MA. Post-transcriptional silencing of the *Drosophila* homolog of human ZASP: a molecular and functional analysis. *Cell Tissue Res.* 2009;337:463–76.
- [186] Katzemich A, Long JY, Jani K, Lee BR, Schöck F. Muscle type-specific expression of Zasp52 isoforms in *Drosophila*. *Gene Expr. Patterns* 2011;11:484–90.
- [187] van der Meer DLM, Marques IJ, Leito JTD, Besser J, Bakkers J, Schoonheere E, Bagowski CP. Zebrafish cypher is important for somite formation and heart development. *Dev. Biol.* 2006;299:356–72.
- [188] Huang C, Zhou Q, Liang P, Hollander MS, Sheikh F, Li X, Greaser M, Shelton GD, Evans S, Chen J. Characterization and in vivo functional analysis of splice variants of cypher. *J Biol Chem* 2003;278:7360–5.
- [189] Cheng H, Zheng M, Peter AK, Kimura K, Li X, Ouyang K, Shen T, Cui L, Frank D, Dalton ND, Gu Y, Frey N, Peterson KL, Evans SM, Knowlton KU, Sheikh F, Chen J. Selective deletion of long but not short Cypher isoforms leads to late-onset dilated cardiomyopathy. *Hum. Mol. Genet.* 2011;20:1751–62.
- [190] Zhou Q, Chu PH, Huang C, Cheng CF, Martone ME, Knoll G, Shelton GD, Evans S, Chen J. Ablation of Cypher, a PDZ-LIM domain Z-line protein, causes a severe form of congenital myopathy. *J. Cell Biol.* 2001;155:605–12.
- [191] Xing Y, Ichida F, Matsuoka T, Isobe T, Ikemoto Y, Higaki T, Tsuji T, Haneda N, Kuwabara A, Chen R, Futatani T, Tsubata S, Watanabe S, Watanabe K, Hirono K, Uese K, Miyawaki T, Bowles KR, Bowles NE, Towbin JA. Genetic analysis in patients with left ventricular noncompaction and evidence for genetic heterogeneity. *Mol. Genet. Metab.* 2006;88:71–7.
- [192] Griggs R, Vihola A, Hackman P, Talvinen K, Haravuori H, Faulkner G, Eymard B, Richard I, Selcen D, Engel A, Carpén O, Udd B. Zaspopathy in a large classic late-onset distal myopathy family. *Brain* 2007;130:1477–84.
- [193] Li Z, Ai T, Samani K, Xi Y, Tzeng H-P, Xie M, Wu S, Ge S, Taylor MD, Dong J-W, Cheng J, Ackerman MJ, Kimura A, Sinagra G, Brunelli L, Faulkner G, Vatta M. A ZASP missense mutation, S196L, leads to cytoskeletal and electrical abnormalities in a mouse model of cardiomyopathy. *Circ Arrhythm Electrophysiol* 2010;3:646–56.
- [194] Zheng M, Cheng H, Li X, Zhang J, Cui L, Ouyang K, Han L, Zhao T, Gu Y, Dalton ND, Bang M-L, Peterson KL, Chen J. Cardiac-specific ablation of Cypher leads to a severe form of dilated cardiomyopathy with premature death. *Hum. Mol. Genet.* 2009;18:701–13.
- [195] Mochly-Rosen D, Wu G, Hahn H, Osinska H, Liron T, Lorenz JN, Yatani A, Robbins J, Dorn GW. Cardioprotective effects of protein kinase C epsilon: analysis by in vivo modulation of PKCepsilon translocation. *Circ. Res.* 2000;86:1173–9.
- [196] Pass JM, Zheng Y, Wead WB, Zhang J, Li RC, Bolli R, Ping P. PKCepsilon activation induces dichotomous cardiac phenotypes and modulates PKCepsilon-RACK interactions and RACK expression. *Am. J. Physiol. Heart Circ. Physiol.* 2001;280:H946–55.
- [197] Johnson JA, Gray MO, Chen CH, Mochly-Rosen D. A protein kinase C translocation inhibitor as an isozyme-selective antagonist of cardiac function. *J Biol Chem* 1996;271:24962–6.

- [198] Liu GS, Cohen MV, Mochly-Rosen D, Downey JM. Protein kinase C-epsilon is responsible for the protection of preconditioning in rabbit cardiomyocytes. *J. Mol. Cell. Cardiol.* 1999;31:1937–48.
- [199] Wakasaki H, Koya D, Schoen FJ, Jirousek MR, Ways DK, Hoit BD, Walsh RA, King GL. Targeted overexpression of protein kinase C beta2 isoform in myocardium causes cardiomyopathy. *Proc. Natl. Acad. Sci. U.S.A.* 1997;94:9320–5.
- [200] Goldspink PH, Montgomery DE, Walker LA, Urboniene D, McKinney RD, Geenen DL, Solaro RJ, Buttrick PM. Protein kinase C epsilon overexpression alters myofilament properties and composition during the progression of heart failure. *Circ. Res.* 2004;95:424–32.
- [201] Takeishi Y, Ping P, Bolli R, Kirkpatrick DL, Hoit BD, Walsh RA. Transgenic overexpression of constitutively active protein kinase C epsilon causes concentric cardiac hypertrophy. *Circ. Res.* 2000;86:1218–23.
- [202] Arimura T, Inagaki N, Hayashi T, Shichi D, Sato A, Hinohara K, Vatta M, Towbin JA, Chikamori T, Yamashina A, Kimura A. Impaired binding of ZASP/Cypher with phosphoglucomutase 1 is associated with dilated cardiomyopathy. *Cardiovasc. Res.* 2009;83:80–8.
- [203] Shatunov A, Eacute MO, Odgerel Z, Stadelmann-Nessler C, Irlbacher K, van Landeghem F, Bayarsaikhan M, Lee H-S, Goudeau B, Chinnery PF, Straub V, Hilton-Jones D, Damian MS, Kaminska A, Vicart P, Bushby K, Dalakas MC, Sambuughin N, Ferrer I, Goebel HH, Goldfarb LG. In-frame deletion in the seventh immunoglobulin-like repeat of filamin C in a family with myofibrillar myopathy 2009;17:656–63.
- [204] Luan X, Hong D, Zhang W, Wang Z, Yuan Y. A novel heterozygous deletion–insertion mutation (2695–2712 del/GTTTGT ins) in exon 18 of the filamin C gene causes filaminopathy in a large Chinese family. *Neuromuscul Disord* 2010;20:390–6.
- [205] Duff RM, Tay V, Hackman P, Ravenscroft G, McLean C, Kennedy P, Steinbach A, Schöffler W, van der Ven PFM, Furst DO, Song J, Djinović-Carugo K, Penttilä S, Raheem O, Reardon K, Malandrini A, Gambelli S, Villanova M, Nowak KJ, Williams DR, Landers JE, Brown RH Jr, Udd B, Laing NG. Mutations in the N-terminal Actin-Binding Domain of Filamin C Cause a Distal Myopathy. *Am. J. Hum. Genet.* 2011;1–12.
- [206] Guergueltcheva V, Peeters K, Baets J, Ceuterick-de Groote C, Martin JJ, Suls A, De Vriendt E, Mihaylova V, Chamova T, Almeida-Souza L, Ydens E, Tzekov C, Hadjidekov G, Gospodinova M, Storm K, Reyniers E, Bichev S, van der Ven PFM, Furst DO, Mitev V, Lochmuller H, Timmerman V, Tournev I, De Jonghe P, Jordanova A. Distal myopathy with upper limb predominance caused by filamin C haploinsufficiency. *Neurology* 2011.
- [207] Lowe T, Kley RA, van der Ven PFM, Himmel M, Huebner A, Vorgerd M, Furst DO. The pathomechanism of filaminopathy: altered biochemical properties explain the cellular phenotype of a protein aggregation myopathy. *Hum. Mol. Genet.* 2007;16:1351–8.
- [208] Maestrini E, Patrosso C, Mancini M, Rivella S, Rocchi M, Repetto M, Villa A, Frattini A, Zoppè M, Vezzoni P. Mapping of two genes encoding isoforms of the actin binding protein ABP-280, a dystrophin like protein, to Xq28 and to chromosome 7. *Hum. Mol. Genet.* 1993;2:761–6.

- [209] Gorlin JB, Henske E, Warren ST, Kunst CB, D'apostolico M, Palmieri G, Hartwig JH, Bruns G, Kwiatkowski DJ. Actin-binding protein (ABP-280) filamin gene (FLN) maps telomeric to the color vision locus (R/GCP) and centromeric to G6PD in Xq28. *Genomics* 1993;17:496–8.
- [210] Xie Z, Xu W, Davie EW, Chung DW. Molecular cloning of human ABPL, an actin-binding protein homologue. *Biochem Biophys Res Commun* 1998;251:914–9.
- [211] Takafuta T, Wu GX, Murphy GF, Shapiro SS. Human beta-filamin is a new protein that interacts with the cytoplasmic tail of glycoprotein Ib alpha. *J Biol Chem* 1998;273:17531–8.
- [212] Xu WF, Xie ZW, Chung DW, Davie EW. A novel human actin-binding protein homologue that binds to platelet glycoprotein Ib alpha. *Blood* 1998;92:1268–76.
- [213] Thompson TG, Chan YM, Hack AA, Brosius M, Rajala M, Lidov HG, McNally EM, Watkins S, Kunkel LM. Filamin 2 (FLN2): A muscle-specific sarcoglycan interacting protein. *J. Cell Biol.* 2000;148:115–26.
- [214] Beatham J, Romero R, Townsend SKM, Hacker T, van der Ven PFM, Blanco G. Filamin C interacts with the muscular dystrophy KY protein and is abnormally distributed in mouse KY deficient muscle fibres. *Hum. Mol. Genet.* 2004;13:2863–74.
- [215] van der Flier A, Sonnenberg A. Structural and functional aspects of filamins. *Biochim. Biophys. Acta* 2001;1538:99–117.
- [216] Himmel M, van der Ven PFM, Stocklein W, Furst DO. The limits of promiscuity: Isoform-specific dimerization of filamins. *Biochemistry* 2003;42:430–9.
- [217] van der Ven PFM, Ehler E, Vakeel P, Eulitz S, Schenk JA, Milting H, Micheel B, Furst DO. Unusual splicing events result in distinct Xin isoforms that associate differentially with filamin c and Mena/VASP. *Exp Cell Res* 2006;312:2154–67.
- [218] Faulkner G, Pallavicini A, Comelli A, Salamon M, Bortoletto G, Ievolella C, Trevisan S, Kojic S, Dalla Vecchia F, Laveder P, Valle G, Lanfranchi G. FATZ, a filamin-, actinin-, and telethonin-binding protein of the Z-disc of skeletal muscle. *J Biol Chem* 2000;275:41234–42.
- [219] Takada F, Vander Woude DL, Tong HQ, Thompson TG, Watkins SC, Kunkel LM, Beggs AH. Myozenin: an alpha-actinin- and gamma-filamin-binding protein of skeletal muscle Z lines. *Proc. Natl. Acad. Sci. U.S.A.* 2001;98:1595–600.
- [220] Zhang M, Liu J, Cheng A, DeYoung SM, Saltiel AR. Identification of CAP as a costameric protein that interacts with filamin C. *Mol Biol Cell* 2007;18:4731–40.
- [221] Maiweilidan Y, Klauza I, Kordeli E. Novel interactions of ankyrins-G at the costameres: The muscle-specific Obscurin/Titin-Binding-related Domain (OTBD) binds plectin and filamin C. *Exp Cell Res* 2011;317:724–36.
- [222] Holmes WB, Moncman CL. Nebulette interacts with filamin C. *Cell Motil. Cytoskeleton* 2008;65:130–42.
- [223] Dalkilic I, Schienda J, Thompson TG, Kunkel LM. Loss of FilaminC (FLNc) Results in Severe Defects in Myogenesis and Myotube Structure. *Mol. Cell. Biol.* 2006;26:6522–34.
- [224] Fujita M, Mitsuhashi H, Isogai S, Nakata T, Kawakami A, Nonaka I, Noguchi S, Hayashi YK, Nishino I, Kudo A. Filamin C plays an essential role in the maintenance of

- the structural integrity of cardiac and skeletal muscles, revealed by the medaka mutant *zacro*. *Dev. Biol.* 2011;1–11.
- [225] Norton N, Li D, Rieder MJ, Siegfried JD, Rampersaud E, Züchner S, Mangos S, Gonzalez-Quintana J, Wang L, McGee S, Reiser J, Martin E, Nickerson DA, Hershberger RE. Genome-wide Studies of Copy Number Variation and Exome Sequencing Identify Rare Variants in BAG3 as a Cause of Dilated Cardiomyopathy. *Am. J. Hum. Genet.* 2011;88:273–82.
- [226] Arimura T, Ishikawa T, Nunoda S, Kawai S, Kimura A. Dilated cardiomyopathy-associated BAG3 mutations impair Z-disc assembly and enhance sensitivity to apoptosis in cardiomyocytes. *Hum. Mutat.* 2011;32:1481–91.
- [227] Lee H, Cherk S, Chan S, Wong S, Tong T, Ho W, Chan A, Lee K, Mak C. BAG3-related myofibrillar myopathy in a Chinese family. *Clin. Genet.* 2012;81:394–8.
- [228] Homma S, Iwasaki M, Shelton GD, Engvall E, Reed JC, Takayama S. BAG3 deficiency results in fulminant myopathy and early lethality. *Am J Pathol* 2006;169:761–73.
- [229] Rosati A, Graziano V, De Laurenzi V, Pascale M, Turco MC. BAG3: a multifaceted protein that regulates major cell pathways. *Cell Death Dis* 2011;2:e141.
- [230] Hishiya A, Kitazawa T, Takayama S. BAG3 and Hsc70 interact with actin capping protein CapZ to maintain myofibrillar integrity under mechanical stress. *Circ. Res.* 2010;107:1220–31.
- [231] Warren GL, Summan M, Gao X, Chapman R, Hulderman T, Simeonova PP. Mechanisms of skeletal muscle injury and repair revealed by gene expression studies in mouse models. *J. Physiol. (Lond.)* 2007;582:825–41.
- [232] Sanoudou D, Corbett MA, Han M, Ghoddusi M, Nguyen M-AT, Vlahovich N, Hardeman EC, Beggs AH. Skeletal muscle repair in a mouse model of nemaline myopathy. *Hum. Mol. Genet.* 2006;15:2603–12.
- [233] Doong H, Price J, Kim YS, Gasbarre C, Probst J, Liotta LA, Blanchette J, Rizzo K, Kohn E. CAIR-1/BAG-3 forms an EGF-regulated ternary complex with phospholipase C-gamma and Hsp70/Hsc70. *Oncogene* 2000;19:4385–95.
- [234] Takayama S, Reed JC. Molecular chaperone targeting and regulation by BAG family proteins. *Nat Cell Biol* 2001;3:E237–41.
- [235] Doong H, Vrillas A, Kohn EC. What's in the 'BAG'? - a functional domain analysis of the BAG family proteins. *Cancer Letters* 2002;25–32.
- [236] Carra S, Seguin SJ, Lambert H, Landry J. HspB8 chaperone activity toward poly(Q)-containing proteins depends on its association with Bag3, a stimulator of macroautophagy. *J Biol Chem* 2008;283:1437–44.
- [237] Takayama S, Xie Z, Reed JC. An evolutionarily conserved family of Hsp70/Hsc70 molecular chaperone regulators. *J Biol Chem* 1999;274:781–6.
- [238] McClellan AJ, Frydman J. Molecular chaperones and the art of recognizing a lost cause. *Nat Cell Biol* 2001;3:E51–3.
- [239] Lee JH, Takahashi T, Yasuhara N, Inazawa J, Kamada S, Tsujimoto Y. Bis, a Bcl-2-binding protein that synergizes with Bcl-2 in preventing cell death. *Oncogene* 1999;18:6183–90.

- [240] Odgerel Z, Sarkozy A, Lee H-S, McKenna C, Rankin J, Straub V, Lochmüller H, Paola F, D'Amico A, Bertini E, Bushby K, Goldfarb LG. Inheritance patterns and phenotypic features of myofibrillar myopathy associated with a BAG3 mutation. *Neuromuscul Disord* 2010;20:438–42.
- [241] Fuchs M, Poirier DJ, Seguin SJ, Lambert H, Carra S, Charette SJ, Landry J. Identification of the key structural motifs involved in HspB8/HspB6-Bag3 interaction. *Biochem. J.* 2010;425:245–55.
- [242] Lünemann JD, Schmidt J, Schmid D, Barthel K, Wrede A, Dalakas MC, Münz C. Beta-amyloid is a substrate of autophagy in sporadic inclusion body myositis. *Ann. Neurol.* 2007;61:476–83.
- [243] Antoku K, Maser RS, Scully WJ, Delach SM, Johnson DE. Isolation of Bcl-2 binding proteins that exhibit homology with BAG-1 and suppressor of death domains protein. *Biochem Biophys Res Commun* 2001;286:1003–10.
- [244] Bonelli P, Petrella A, Rosati A, Romano MF, Lerosé R, Pagliuca MG, Amelio T, Festa M, Martire G, Venuta S, Turco MC, Leone A. BAG3 protein regulates stress-induced apoptosis in normal and neoplastic leukocytes. *Leukemia* 2004;18:358–60.
- [245] Liao Q, Ozawa F, Friess H, Zimmermann A, Takayama S, Reed JC, Kleeff J, Büchler MW. The anti-apoptotic protein BAG-3 is overexpressed in pancreatic cancer and induced by heat stress in pancreatic cancer cell lines. *FEBS Lett.* 2001;503:151–7.
- [246] Pagliuca MG, Lerosé R, Cigliano S, Leone A. Regulation by heavy metals and temperature of the human BAG-3 gene, a modulator of Hsp70 activity. *FEBS Lett.* 2003;541:11–5.
- [247] Chen L, Wu W, Dentchev T, Zeng Y, Wang J, Tsui I, Tobias JW, Bennett J, Baldwin D, Dunaief JL. Light damage induced changes in mouse retinal gene expression. *Exp. Eye Res.* 2004;79:239–47.
- [248] Romano MF, Festa M, Pagliuca G, Lerosé R, Bisogni R, Chiurazzi F, Storti G, Volpe S, Venuta S, Turco MC, Leone A. BAG3 protein controls B-chronic lymphocytic leukaemia cell apoptosis. *Cell Death Differ.* 2003;10:383–5.
- [249] Seto JT, Lek M, Quinlan KGR, Houweling PJ, Zheng XF, Garton F, MacArthur DG, Raftery JM, Garvey SM, Hauser MA, Yang N, Head SI, North KN. Deficiency of α -actinin-3 is associated with increased susceptibility to contraction-induced damage and skeletal muscle remodeling. *Hum. Mol. Genet.* 2011;20:2914–27.